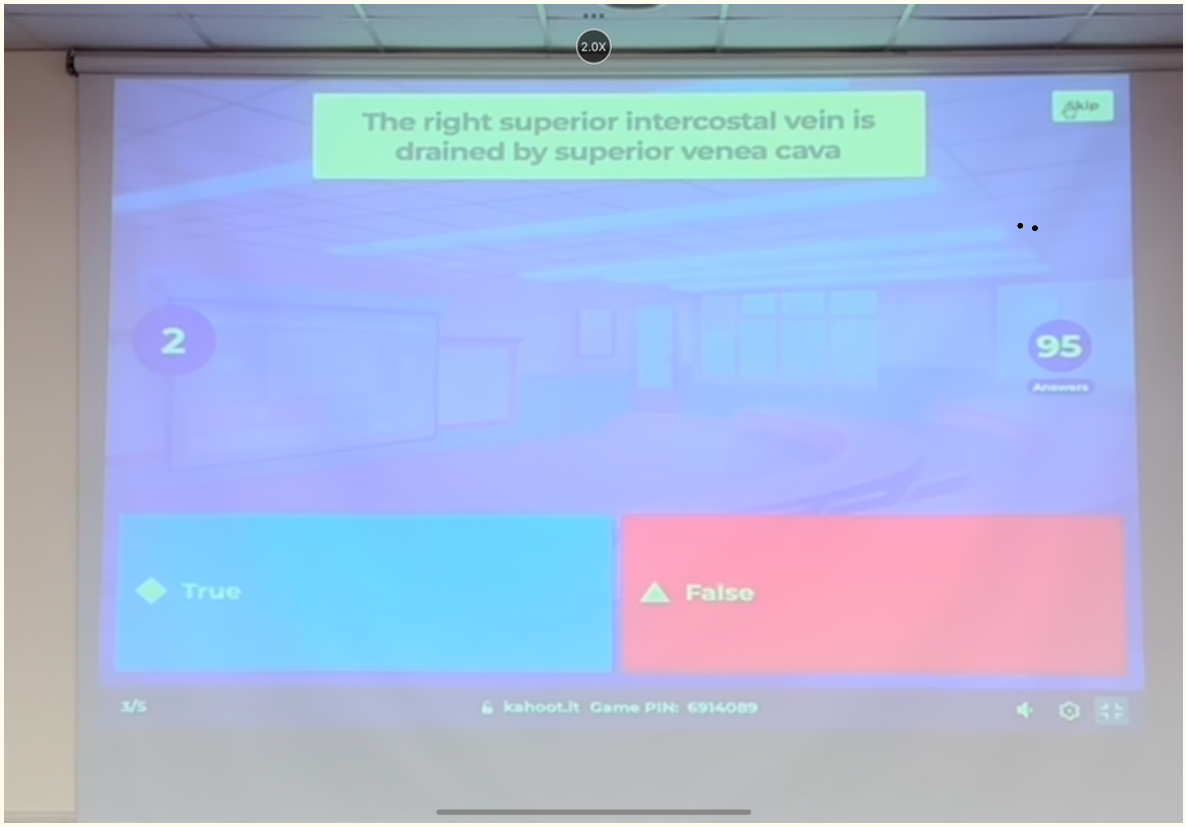
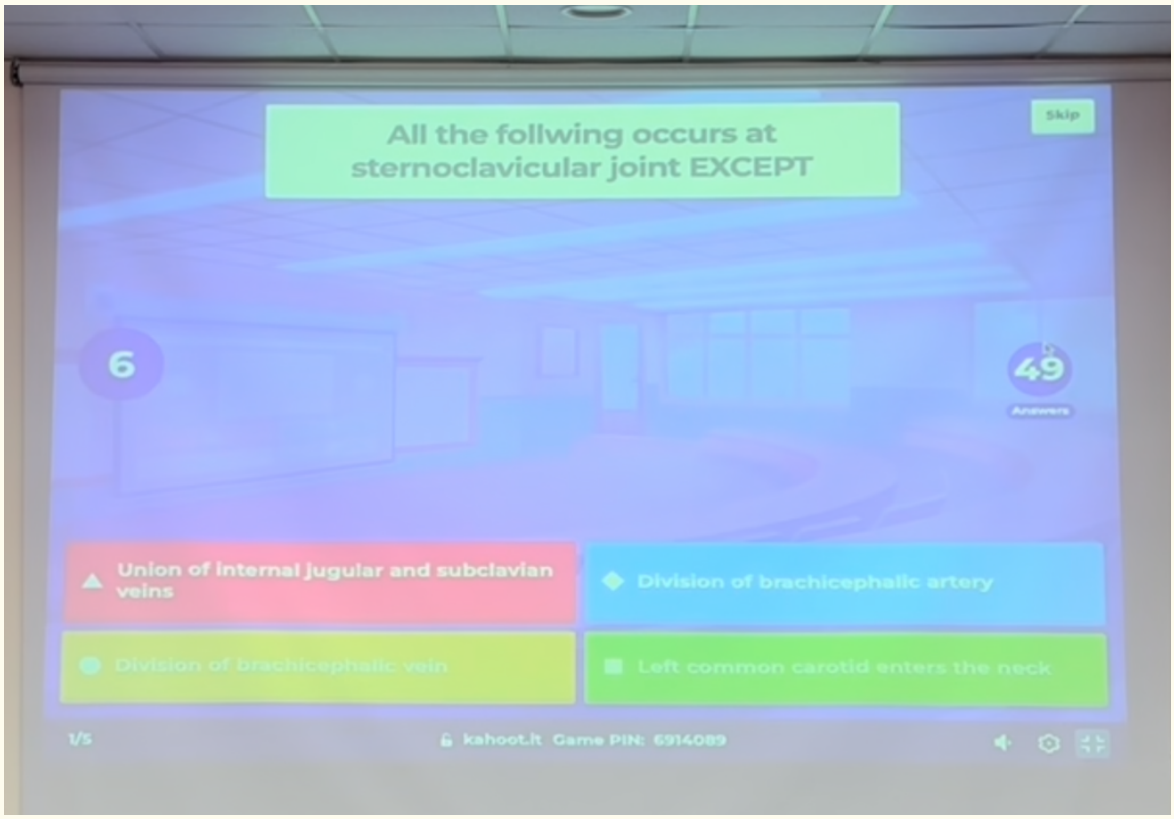


yellow



False



yellow



yellow


Identify the marked structure
Skip
15
6
Answers
Ligamentum arteriosum
Left reccurent laryngeal nerve
Left main bronchus
Pulmonary trunk
5/5
kahoot.it Game PIN: 6914089

Blue