# PRACTICAL LOWER LIMB



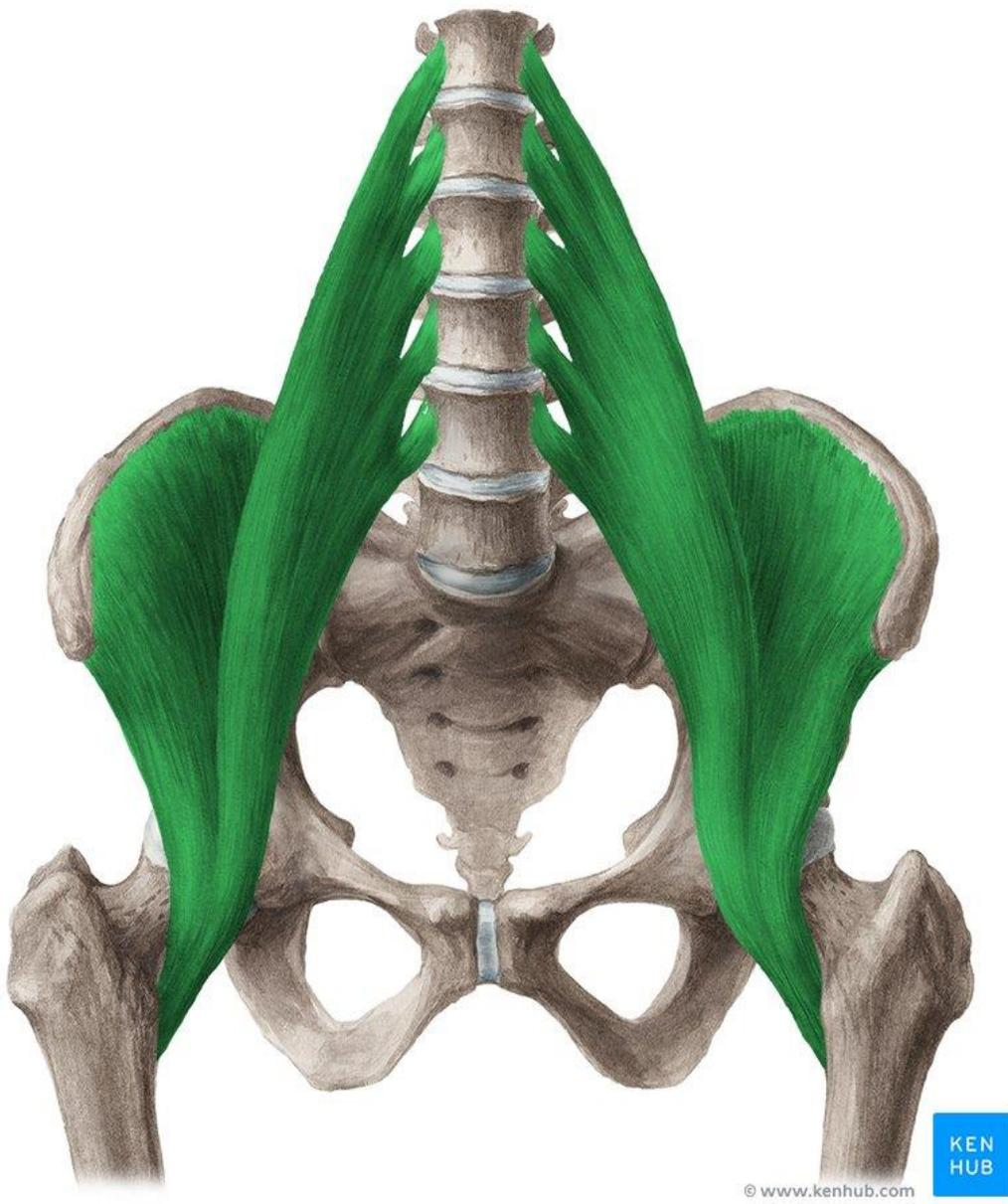

**Iliopsoas muscle**



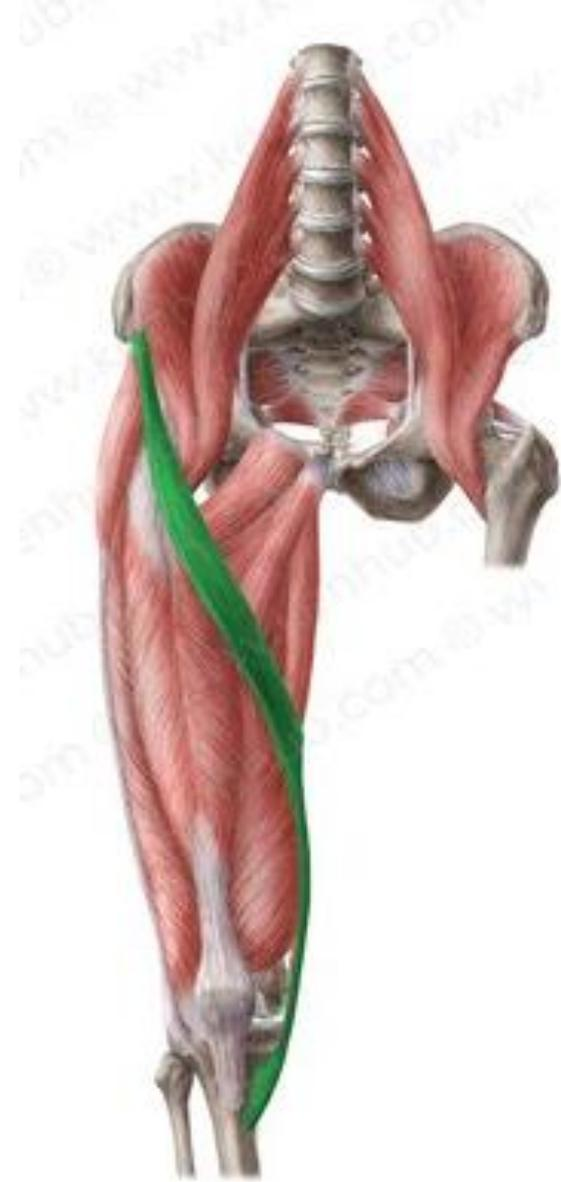

**Sartorius muscle**



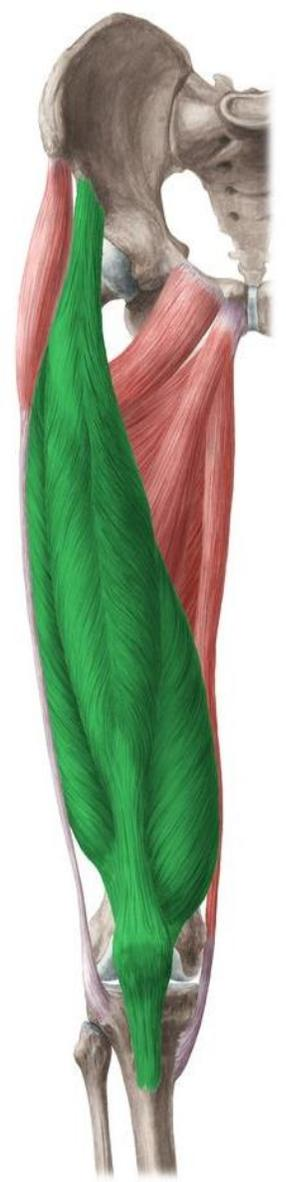

**Quadriceps muscle**



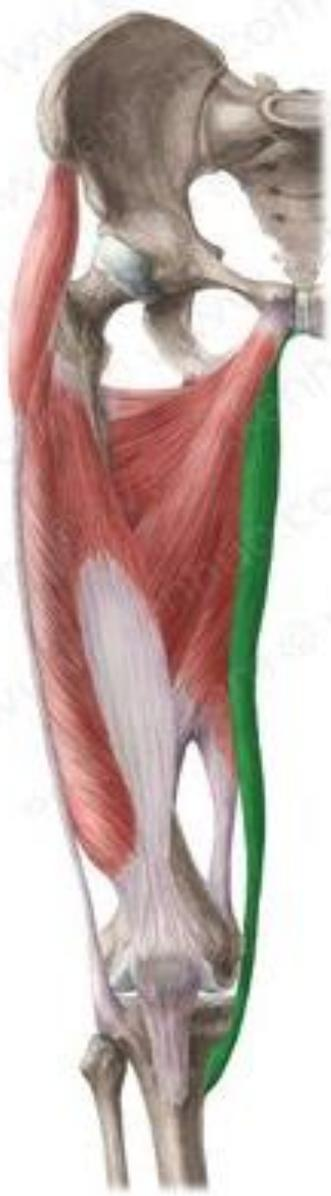

**Gracilis muscle**



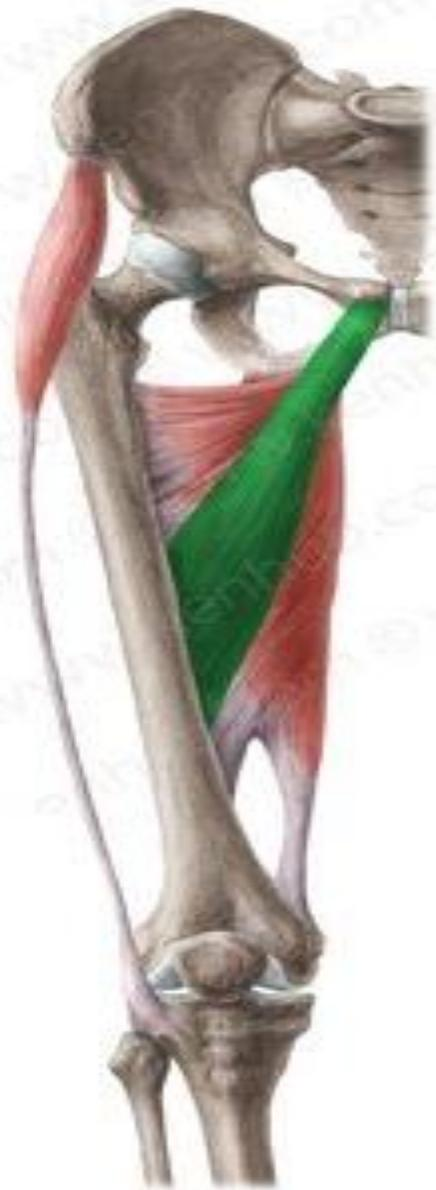

**Adductor longus**



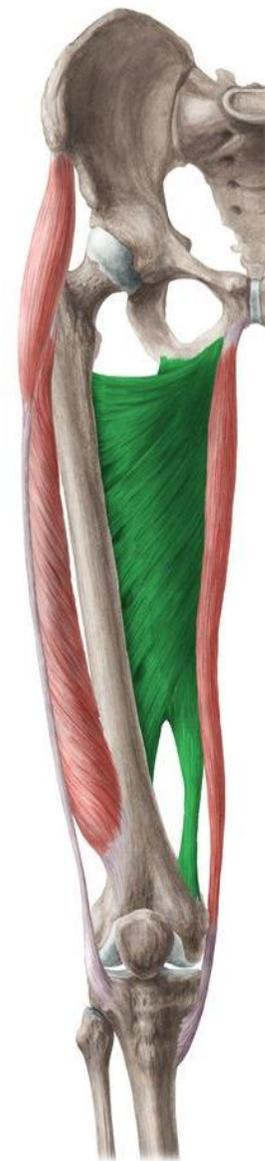

**Adductor magnus muscle**



**Gluteus maximus muscle**



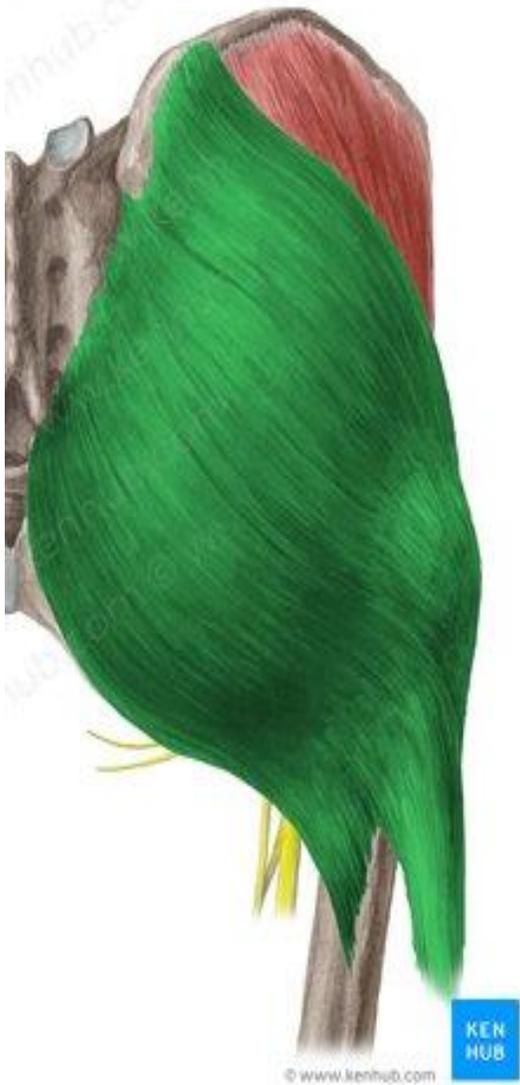

**Gluteus maximus**



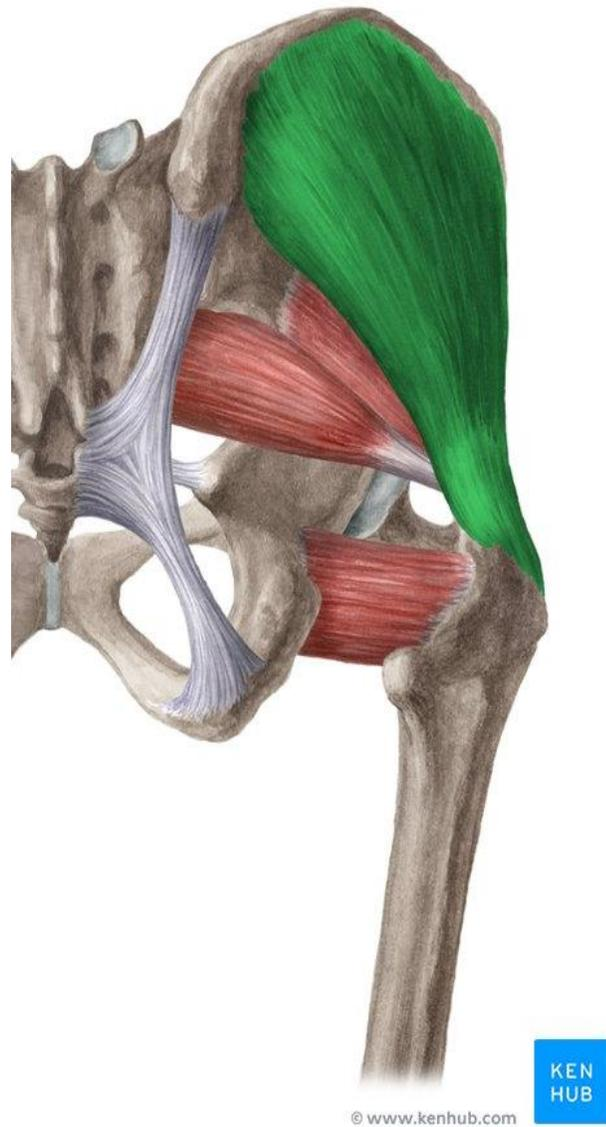

**Gluteus medius**

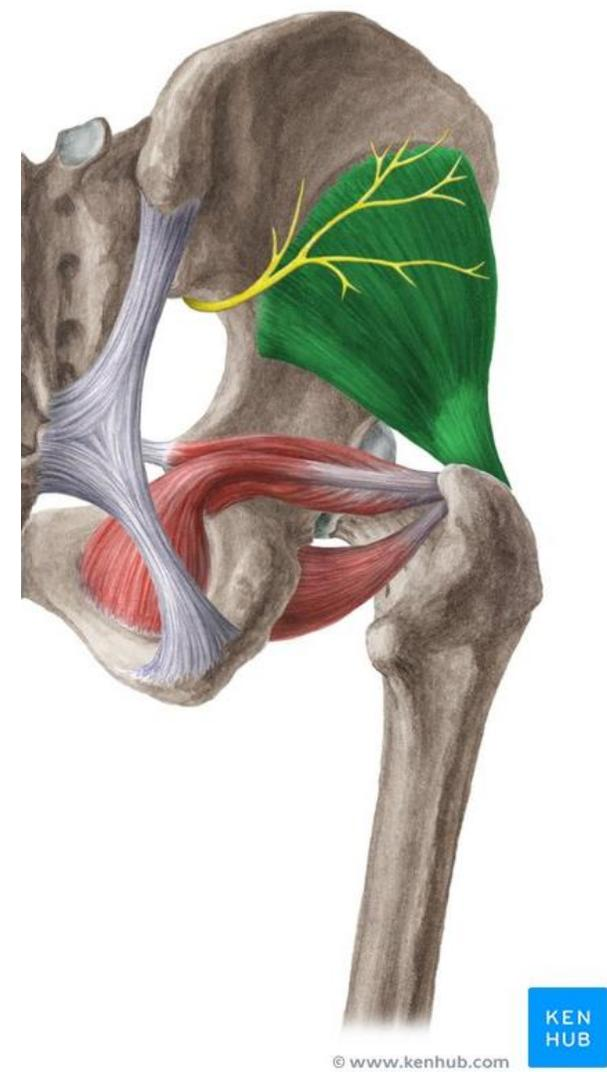

**Gluteus minimus**



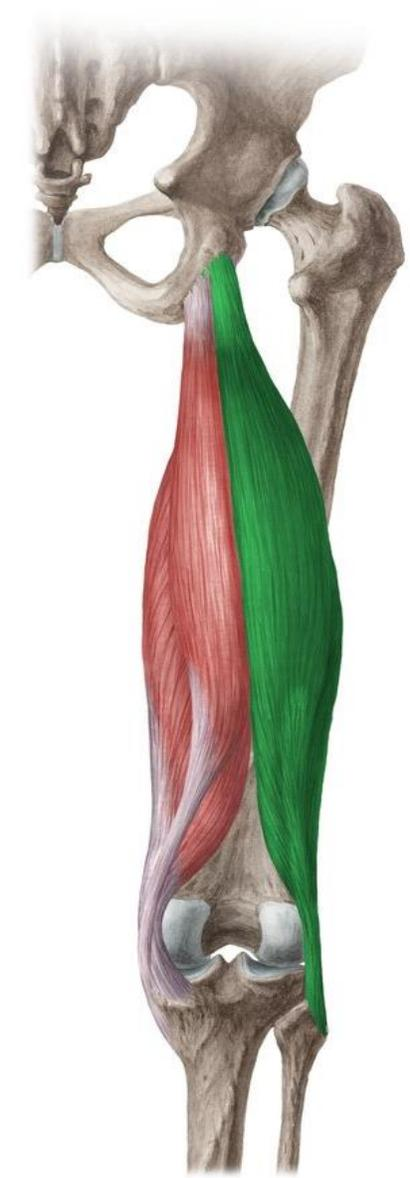

© www.kenhu

**Biceps femoris**



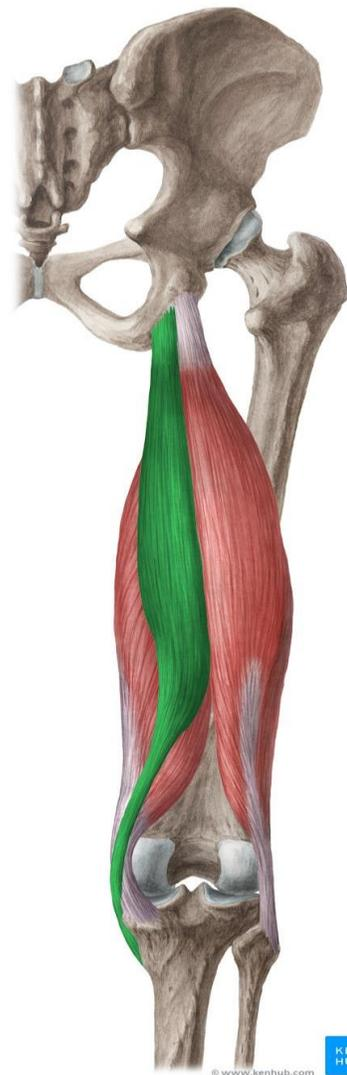

© www.kenhub.com

KEN  
HUB

**Semitendinosus muscle**



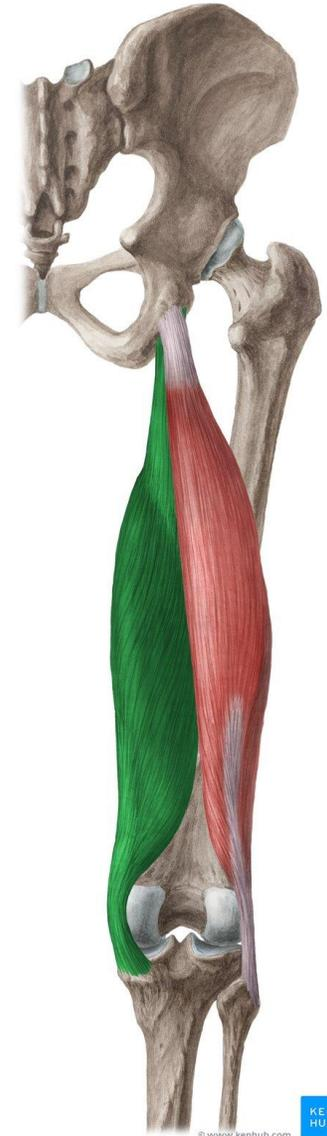

© www.kenhub.com

KEN  
HUB

**Semimembranosus**



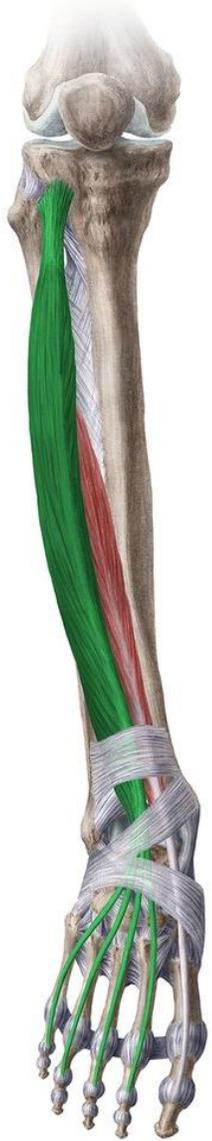

© v

**Extensor digitorum longus muscle**



**Extensor hallucis longus**



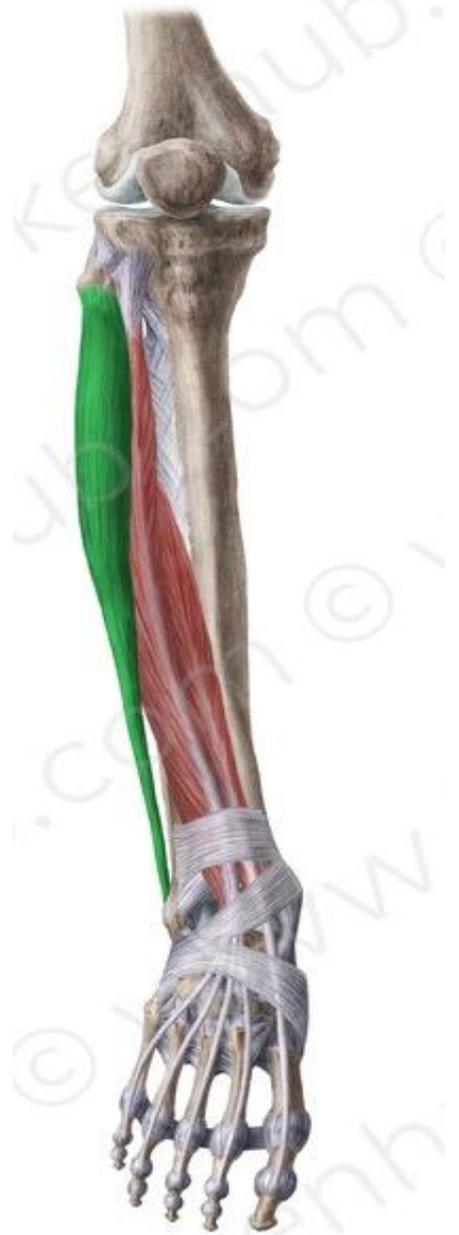

**Fibularis longus muscle**



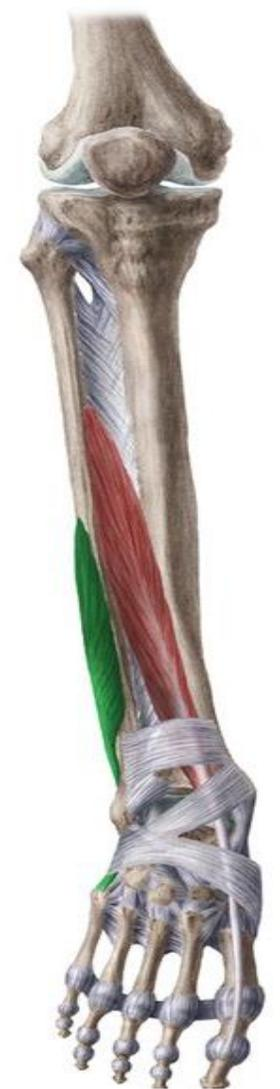

**Fibularis brevis**



© www.kenhub

**TIBIALIS ANTERIOR MUSCLE**



©

**TIBIALIS POSTERIOR MUSCLE**



© www

**Flexor digitorum longus muscle**



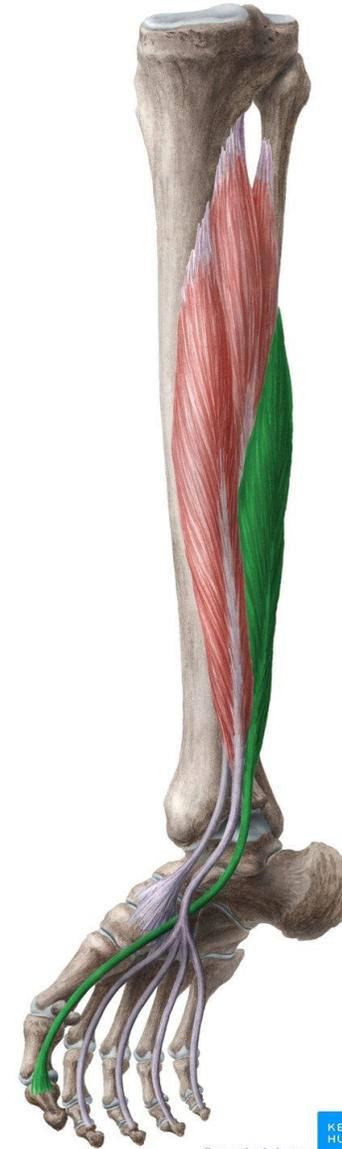

© www.kenhub.com

KEN HUB

**Flexor hallucis longus**



**Gastrocnemius  
muscle**



**Soleus muscle  
GREEN**



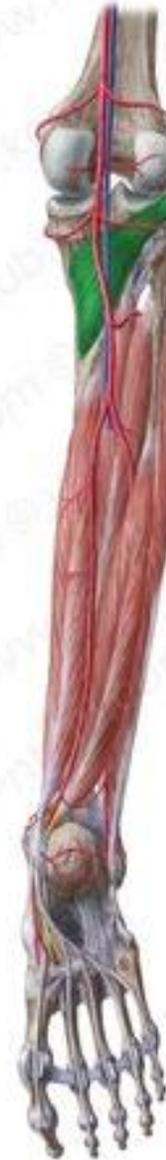

**Popliteus muscle  
Green**



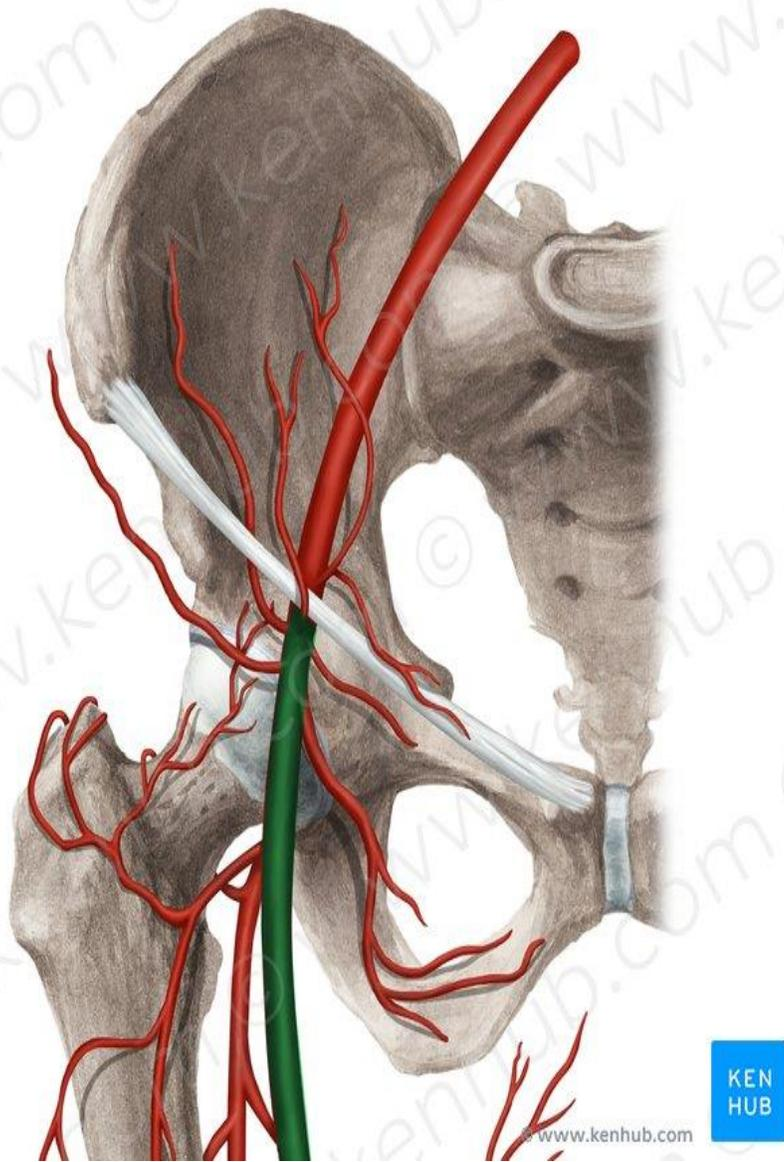

**Femoral artery (GREEN)**



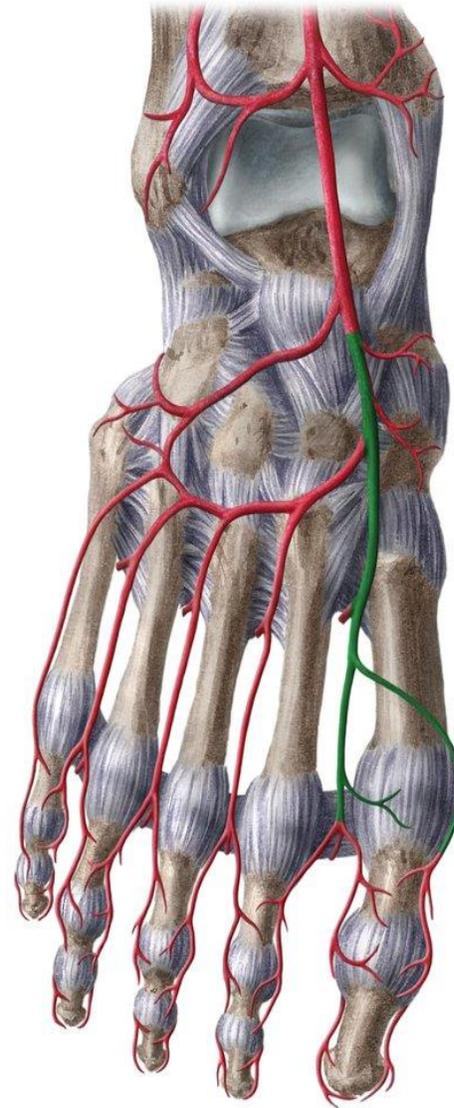

**DORSALIS PEDIS ARTERY (GREEN)**



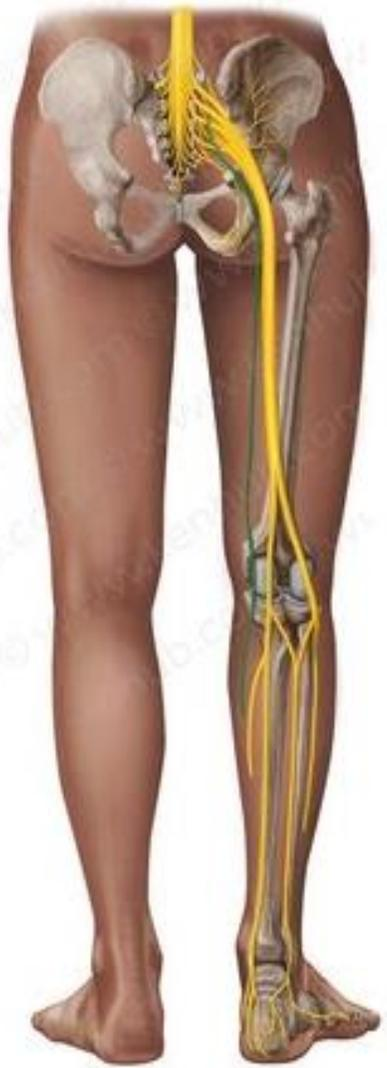

**SCIATIC NERVE AND ITS DIVISIONS (yellow)**



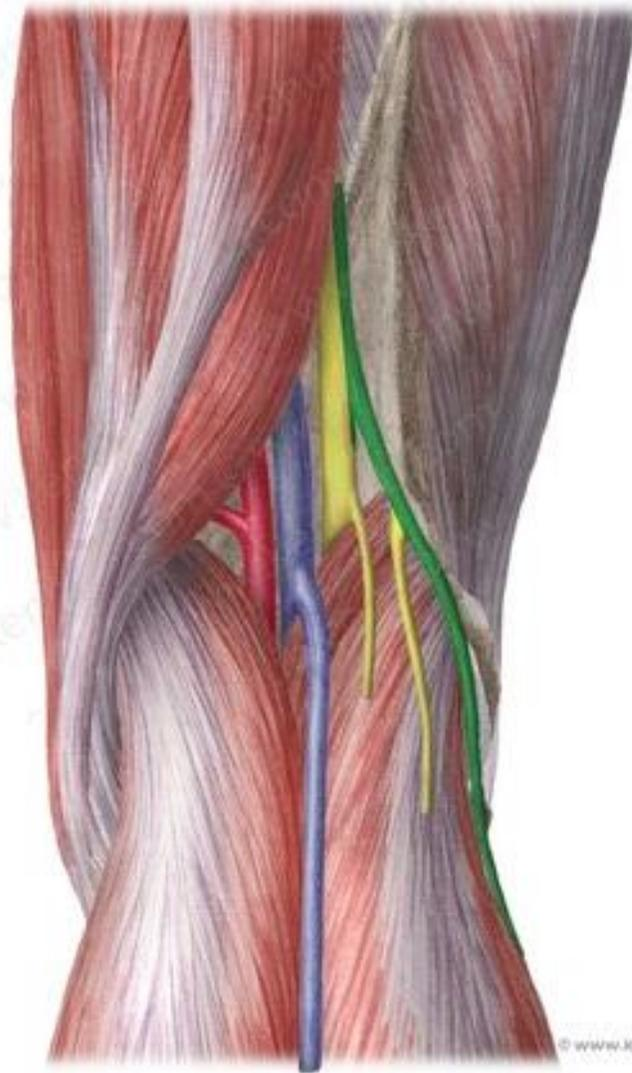

**Common peroneal nerve in the popliteal fossa (green)**



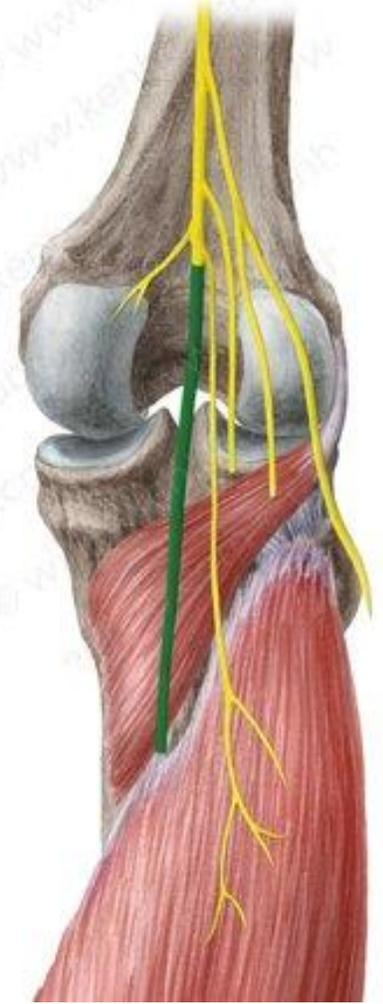

**Tibial nerve in the popliteal fossa (green)**

Best  
winners