Upper Limb practical



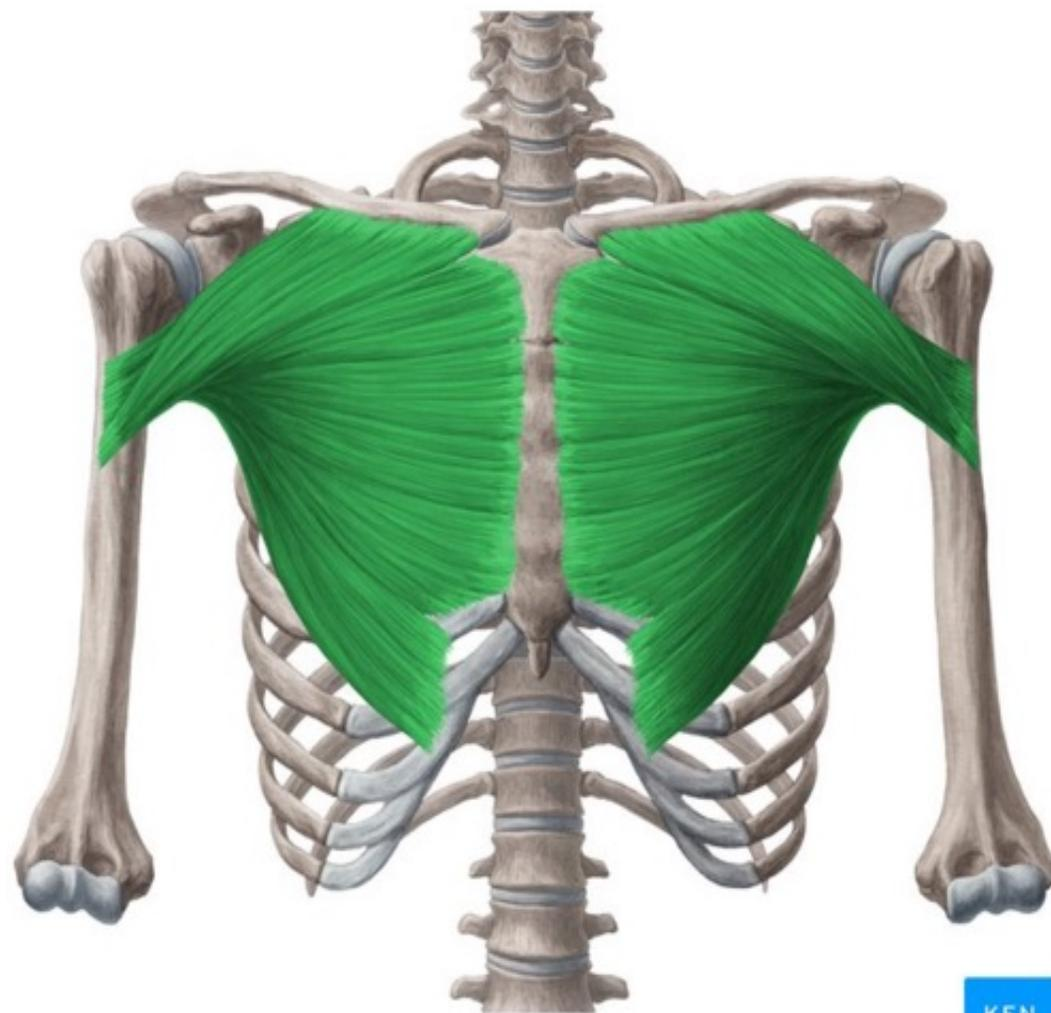

© www.kenhub.com

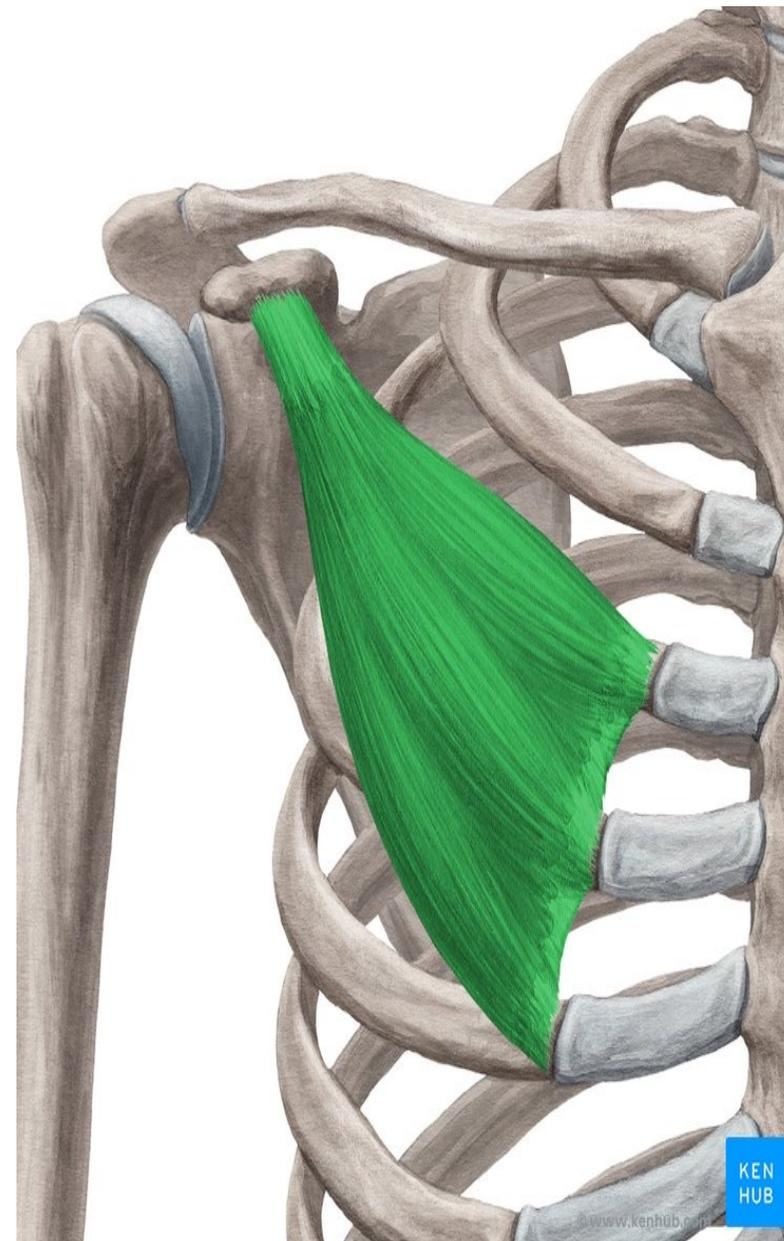

© www.kenhub.com

Pectoralis Major

Pectoralis Minor



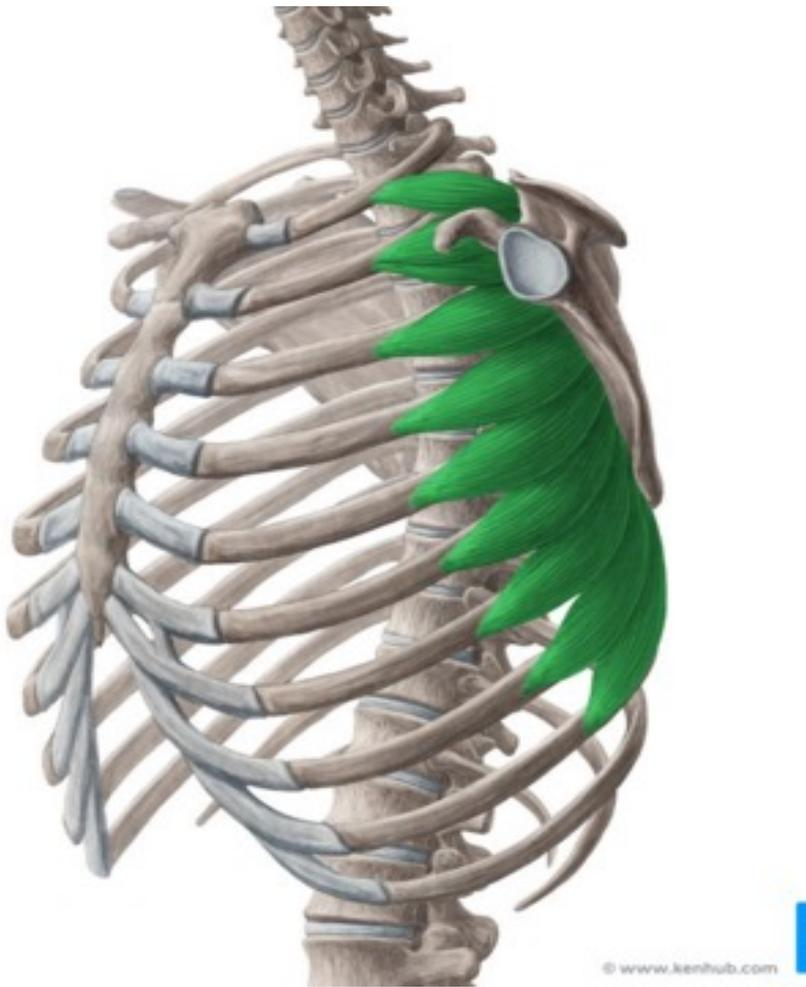

Serratus Anterior



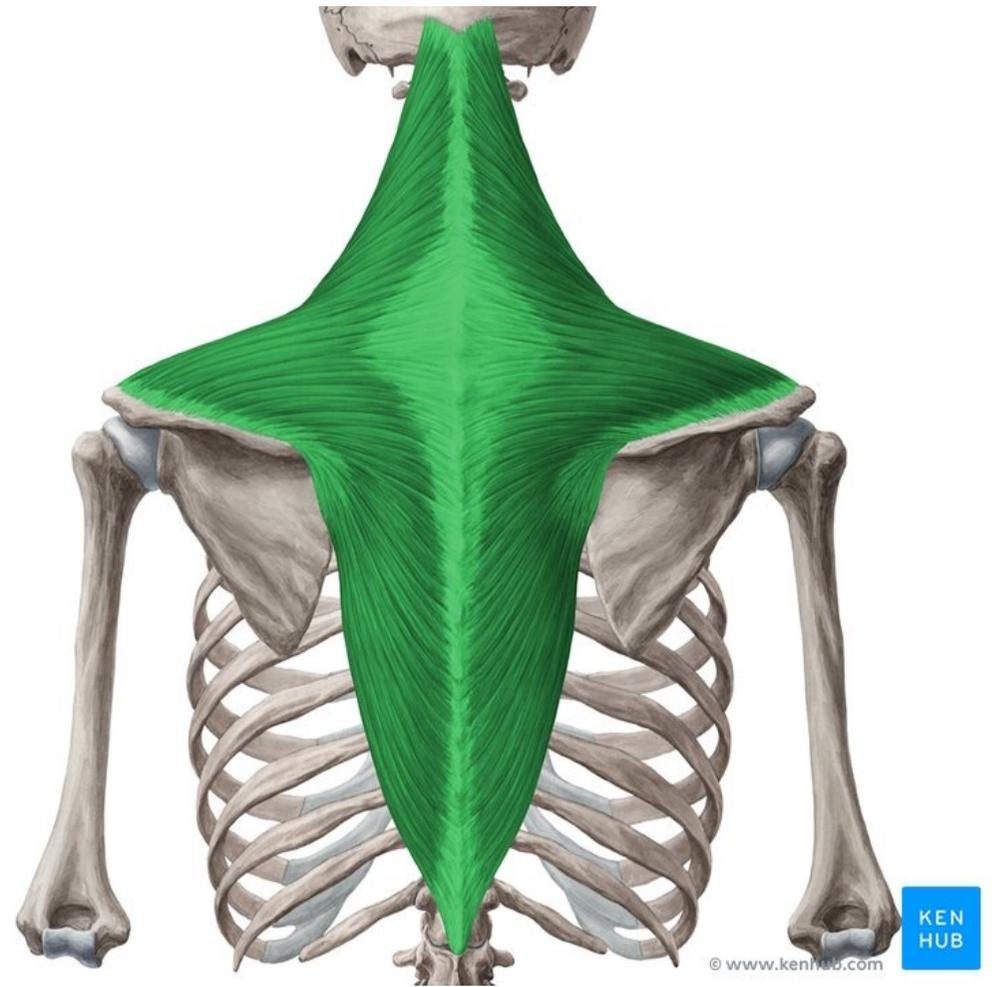

Trapezius



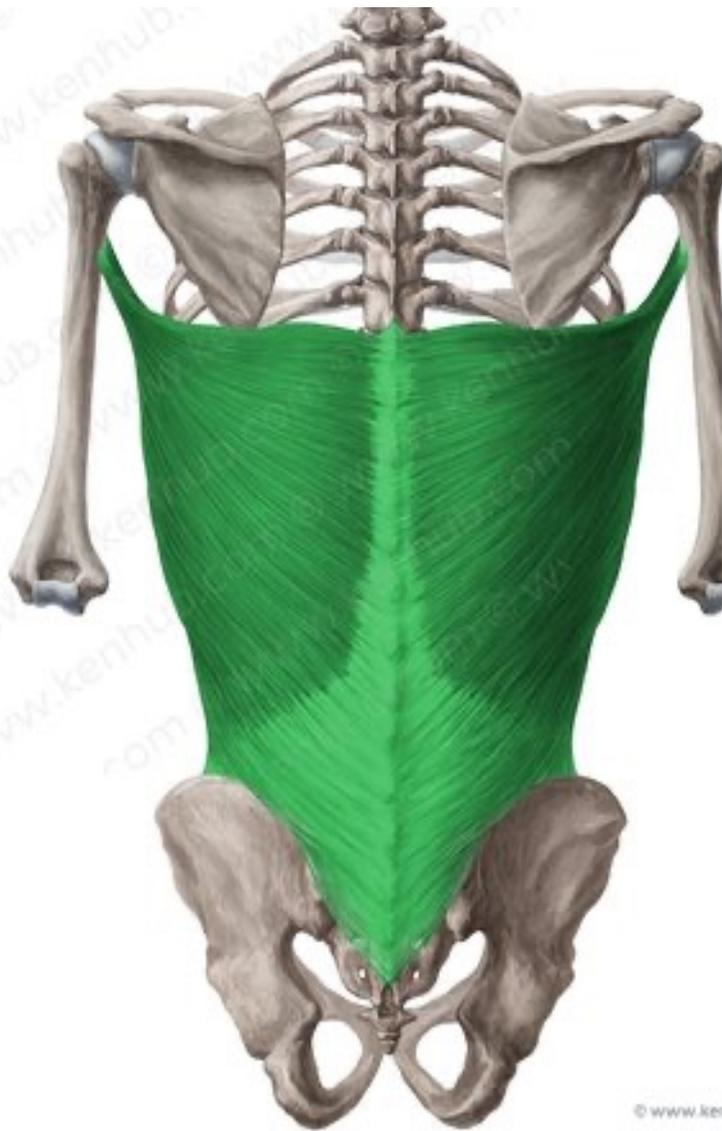

Latissimus dorsi



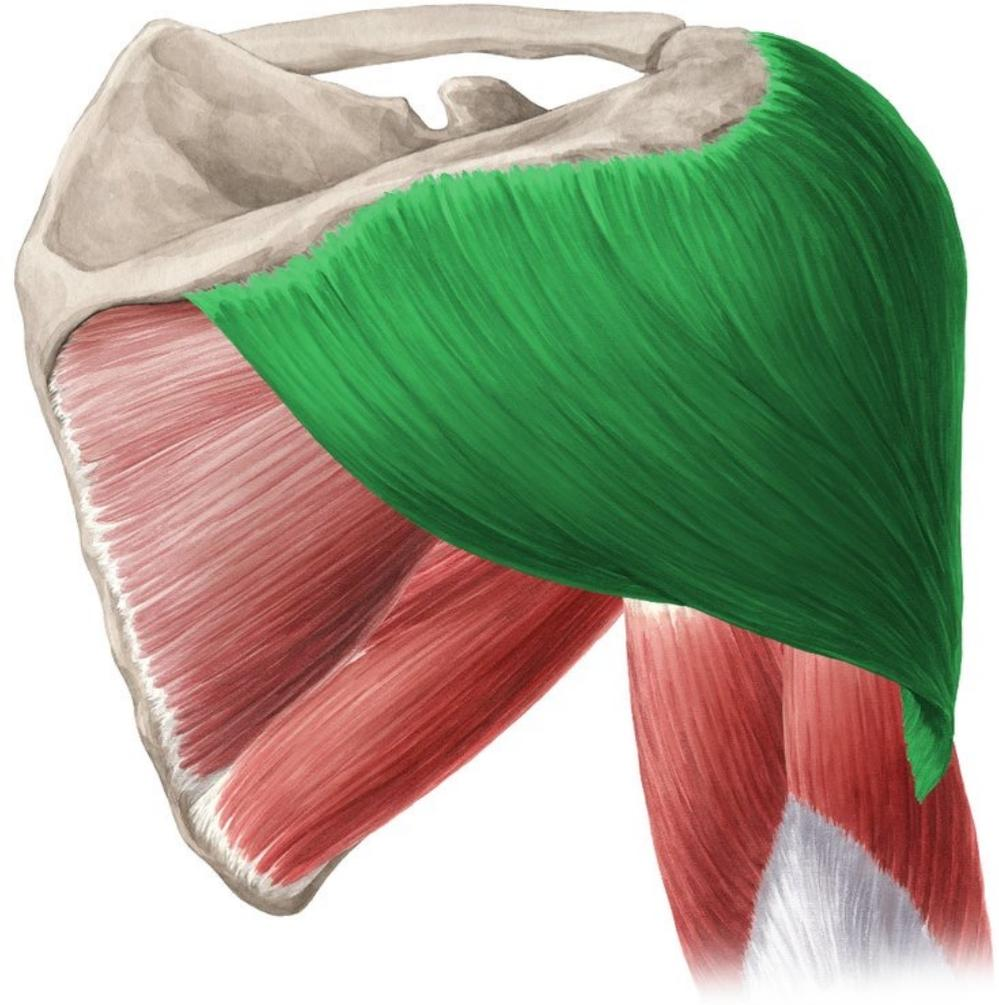

Deltoid (Green one)



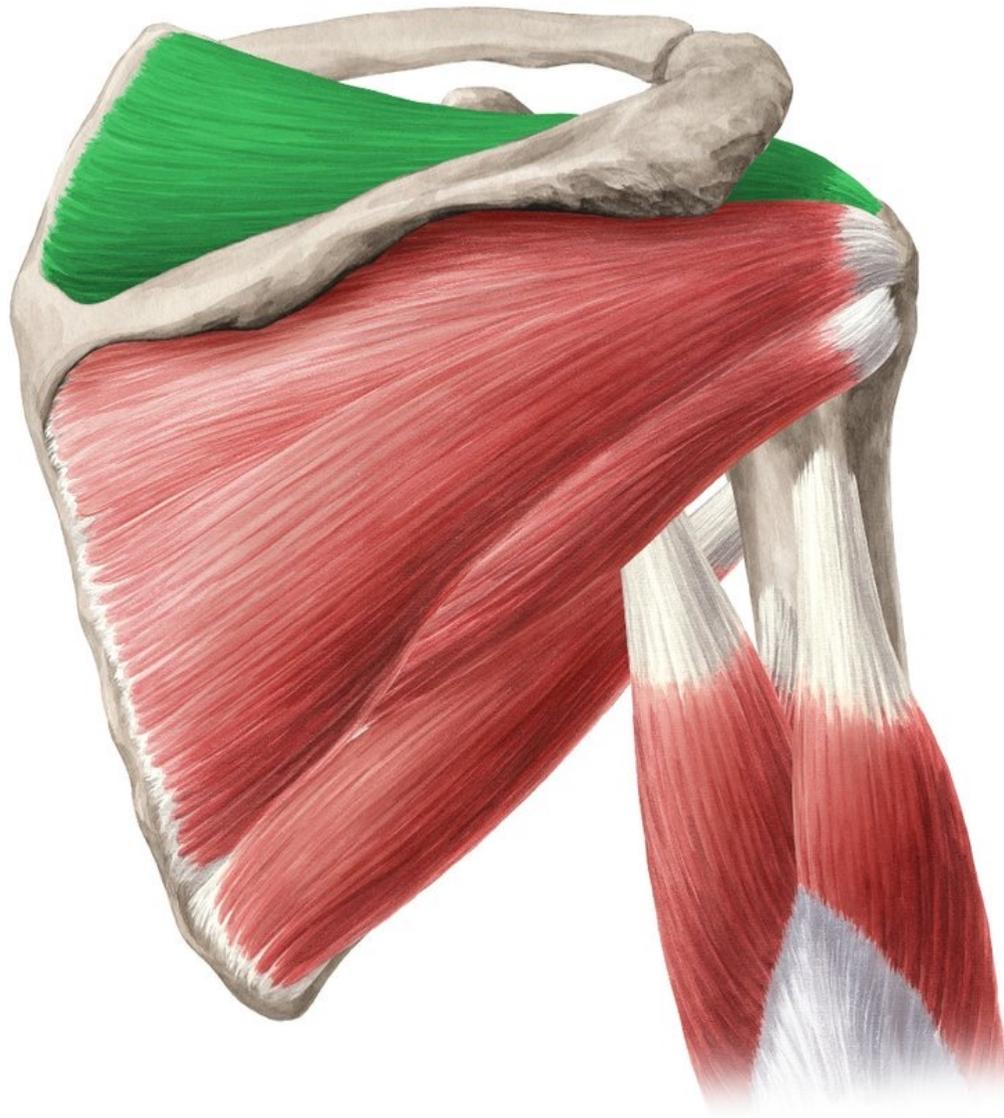

Supraspinatus (Green one)



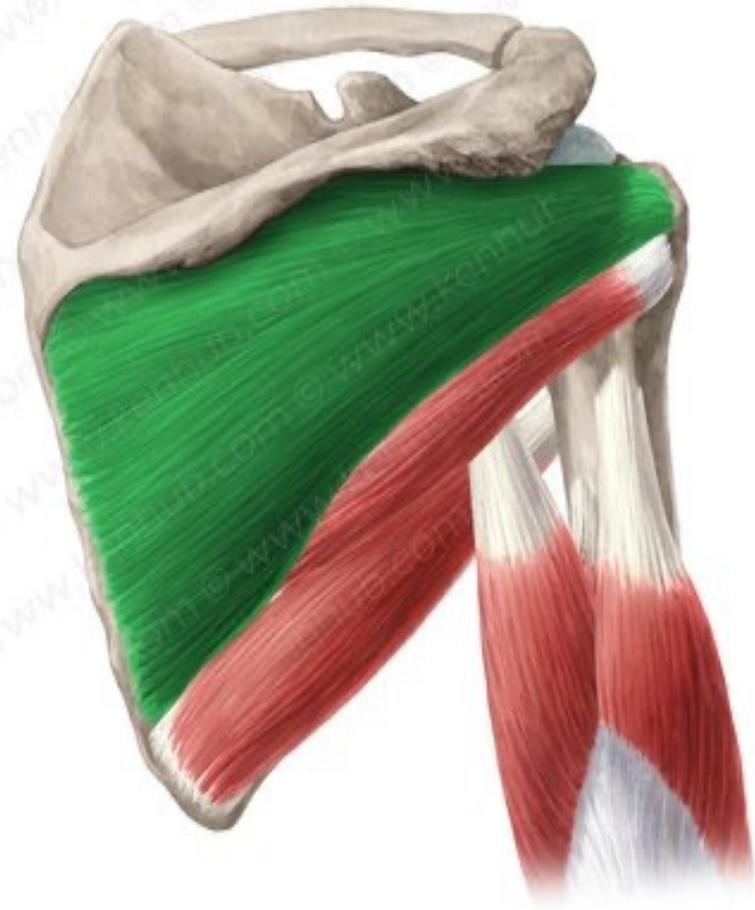

Infraspinatus (Green one)



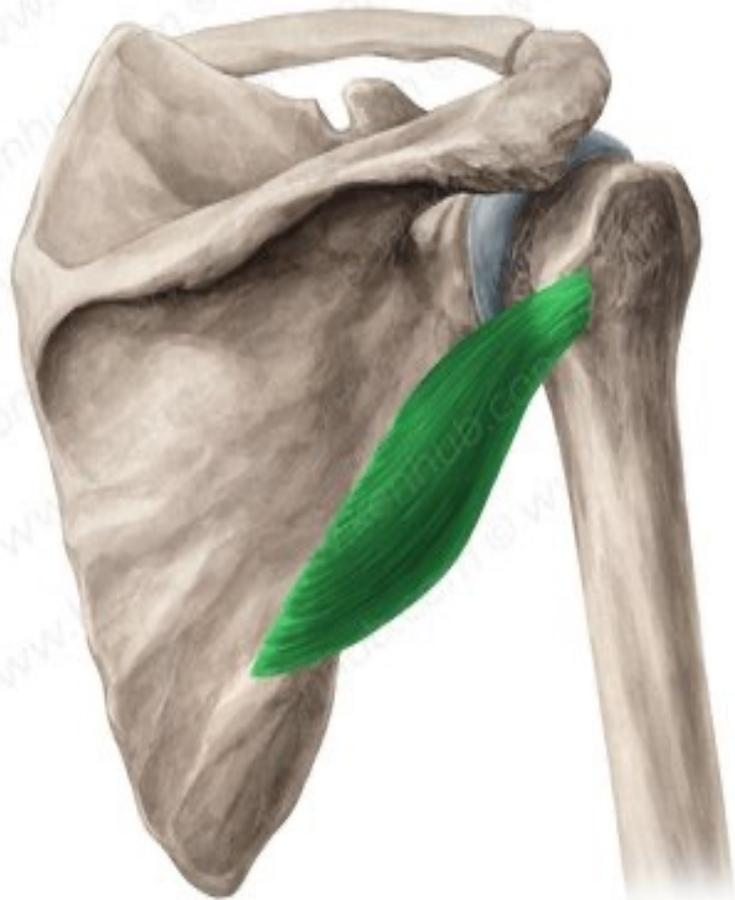

© www.kenhub.com 

Teres minor

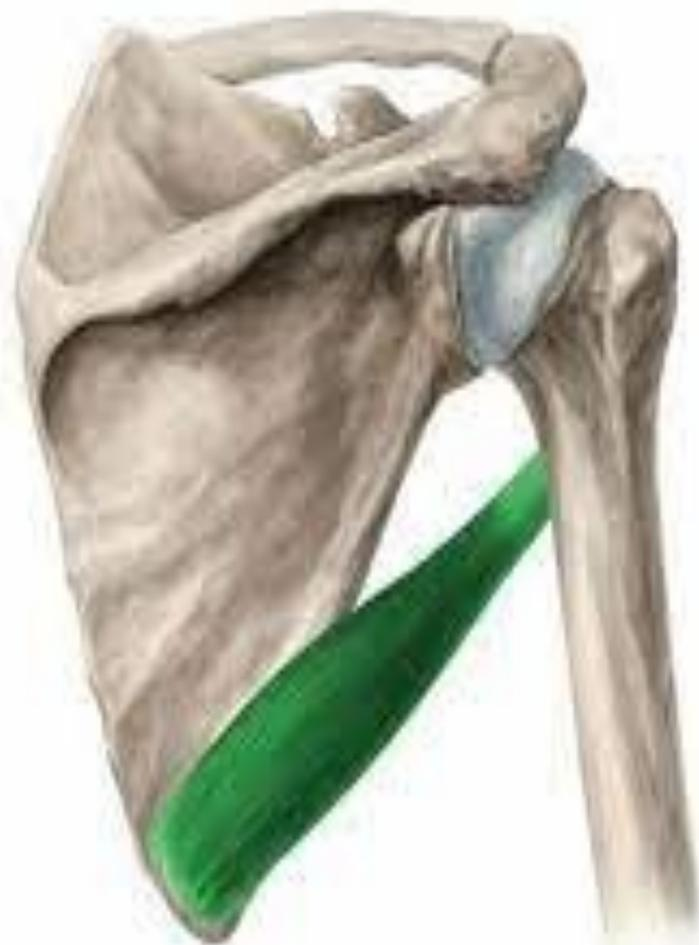

© www.kenhub.com 

Teres major



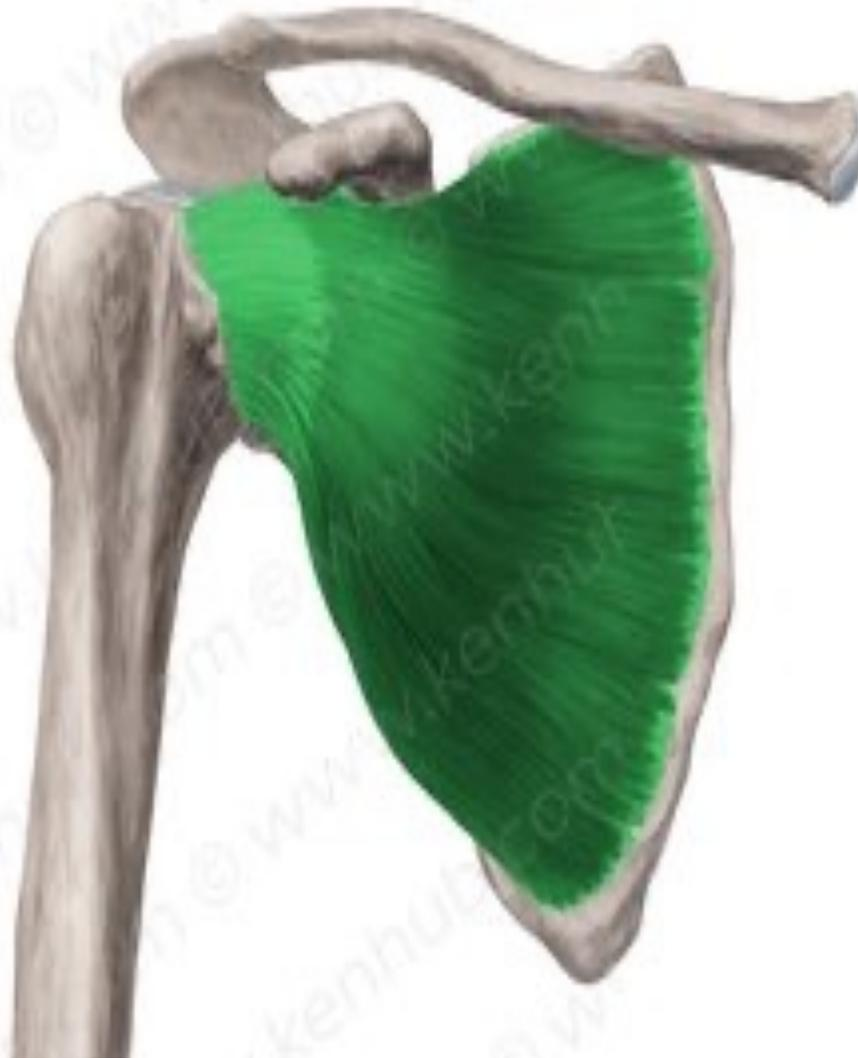

Subscapularis



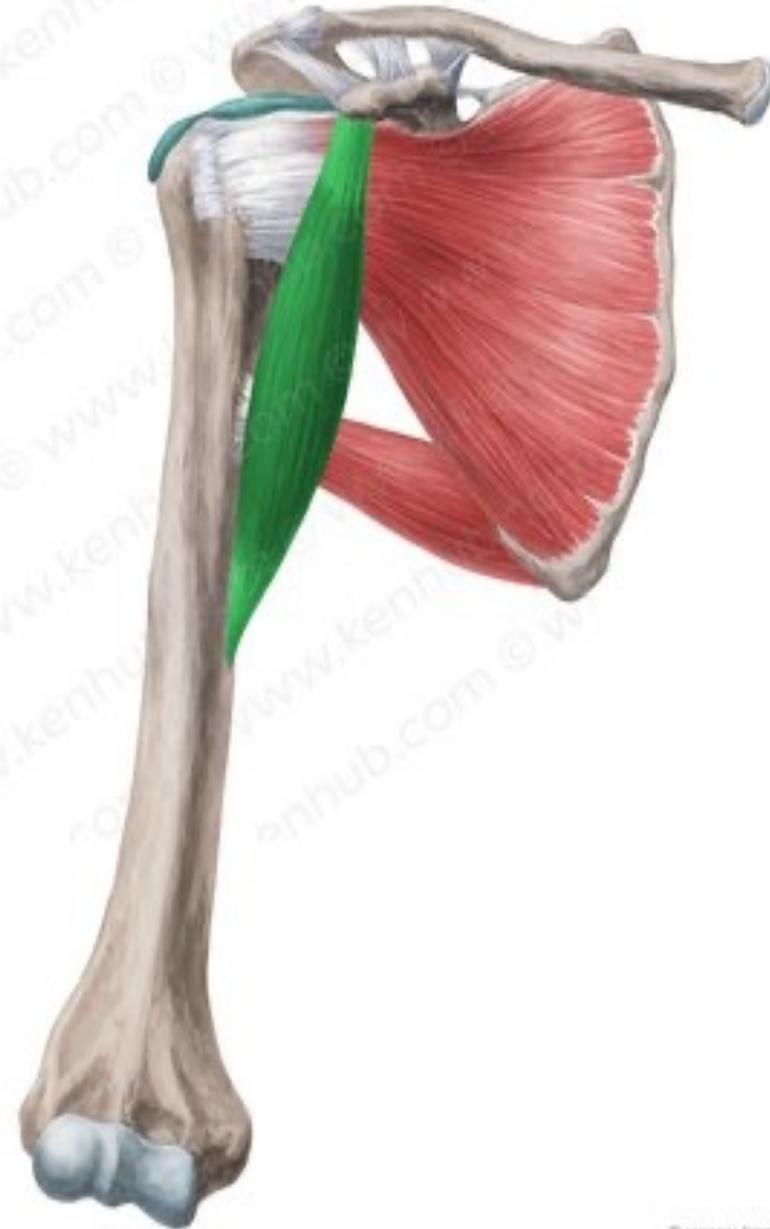

Coracobrachialis (Green one)

**Long
Head**

**Short
Head**

Biceps brachii (Green one)



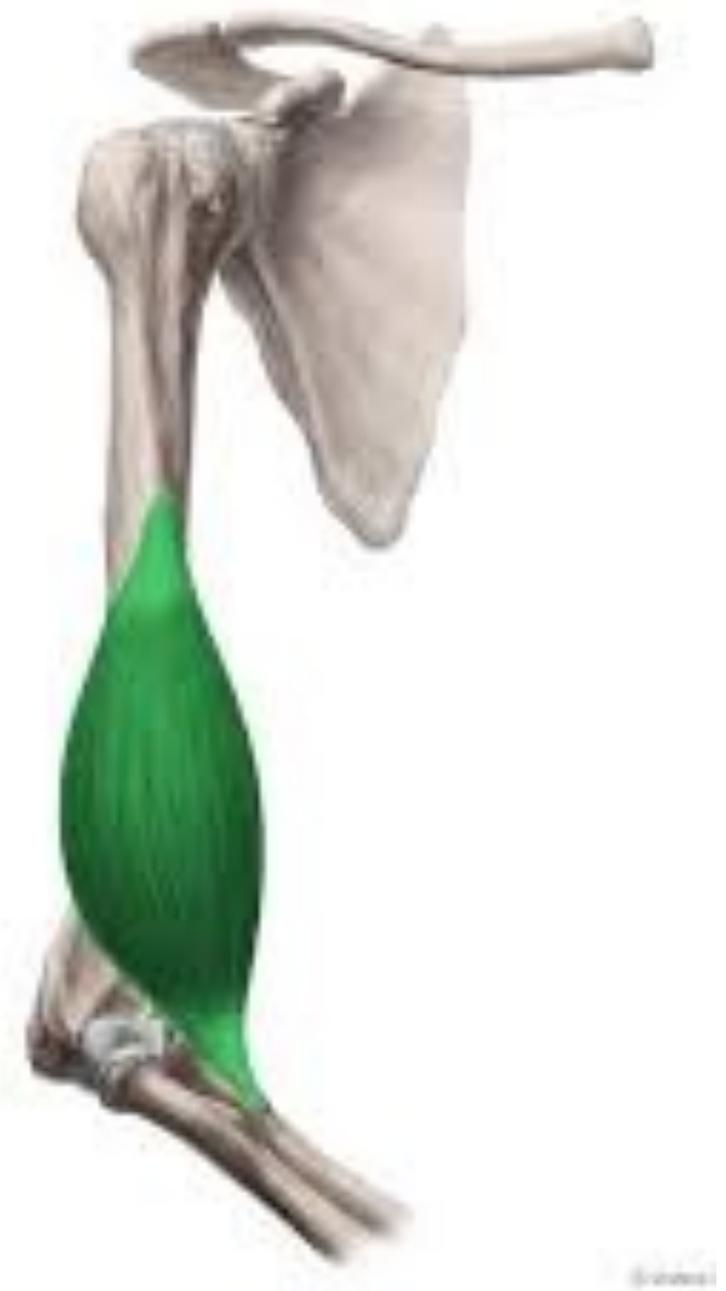

Brachialis



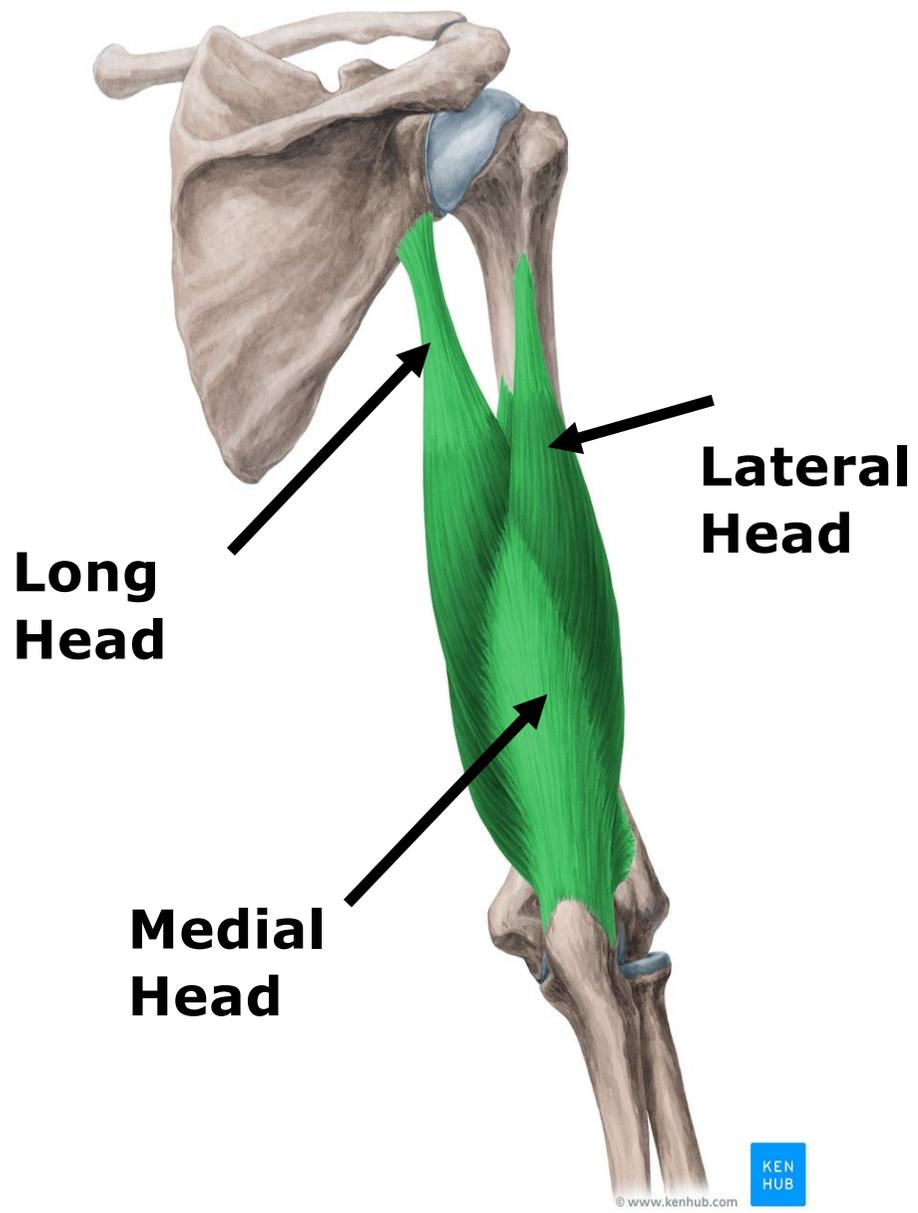

Triceps brachii



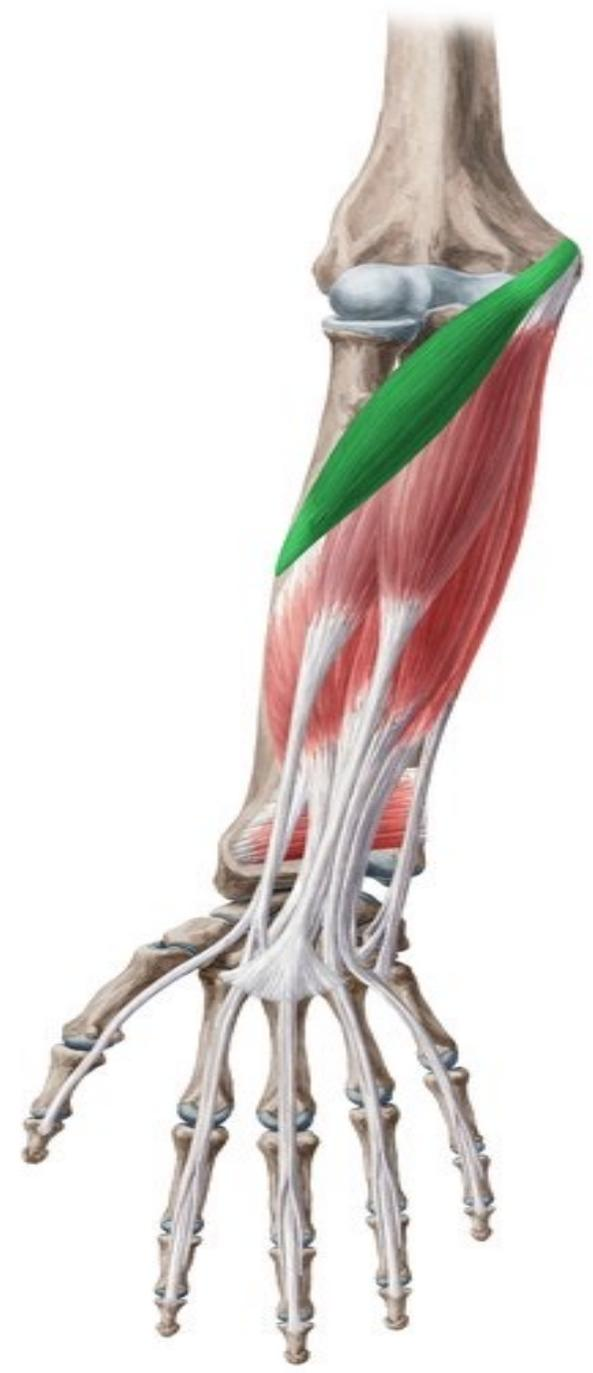

Pronator teres



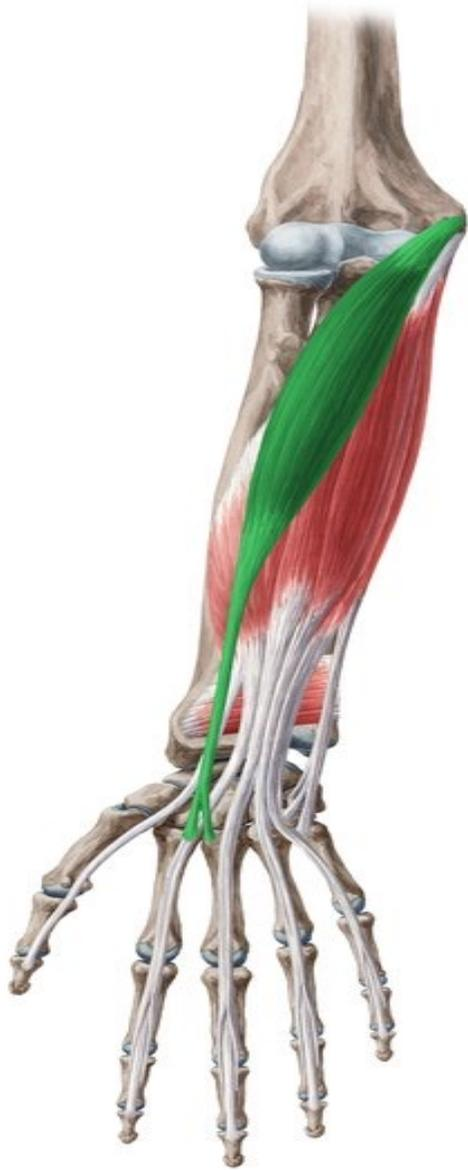

**Flexor carpi radialis
(Green one)**



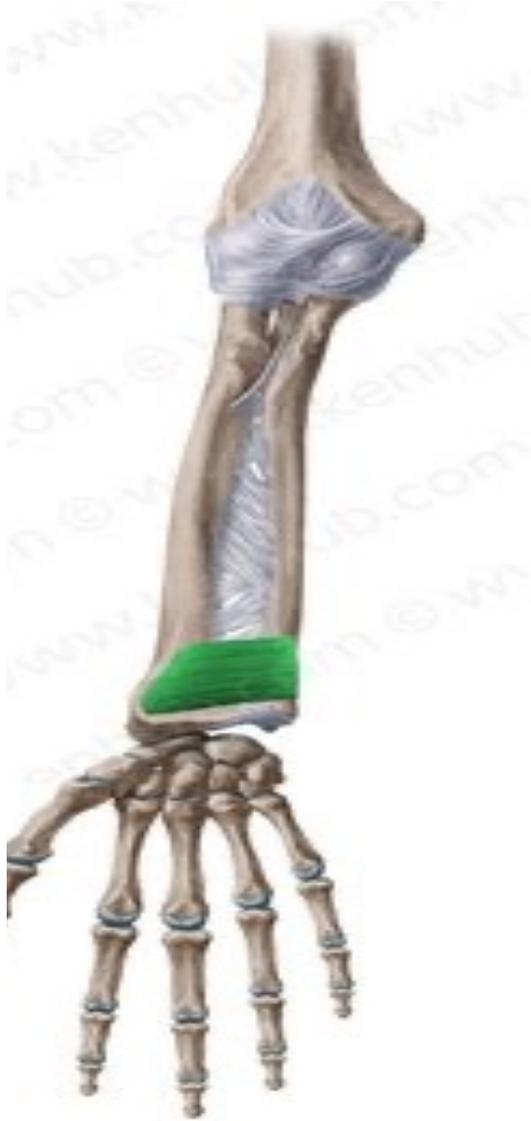

Pronator Quadratus



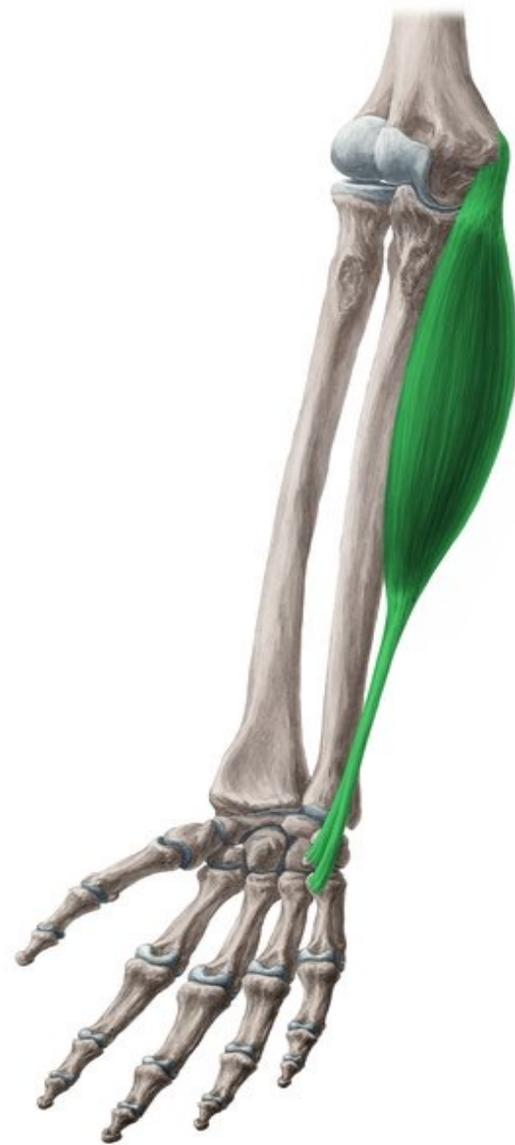

Flexor carpi ulnaris



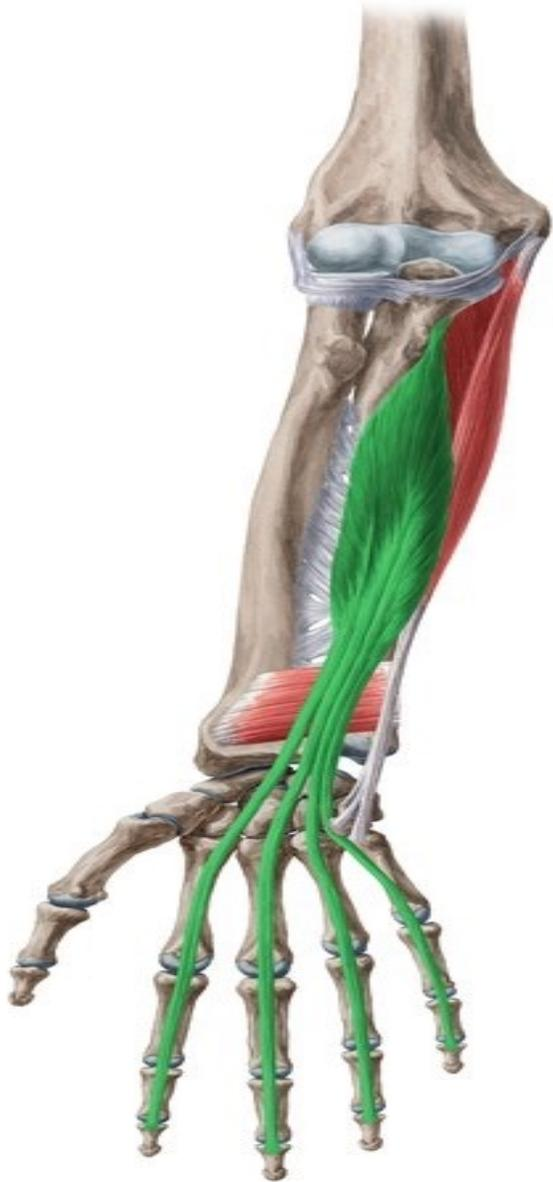

Flexor digitorum Profundus



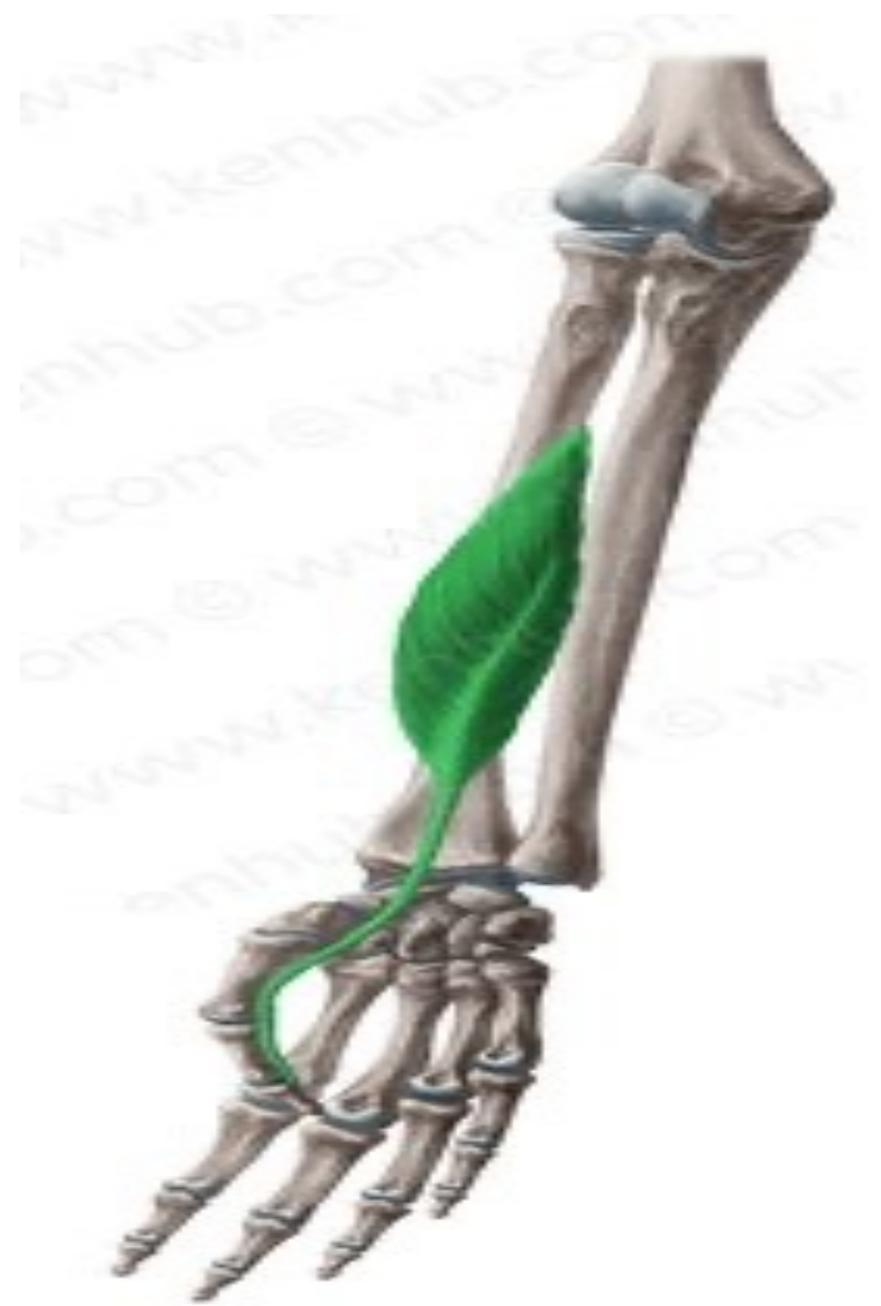

Flexor pollicis longus



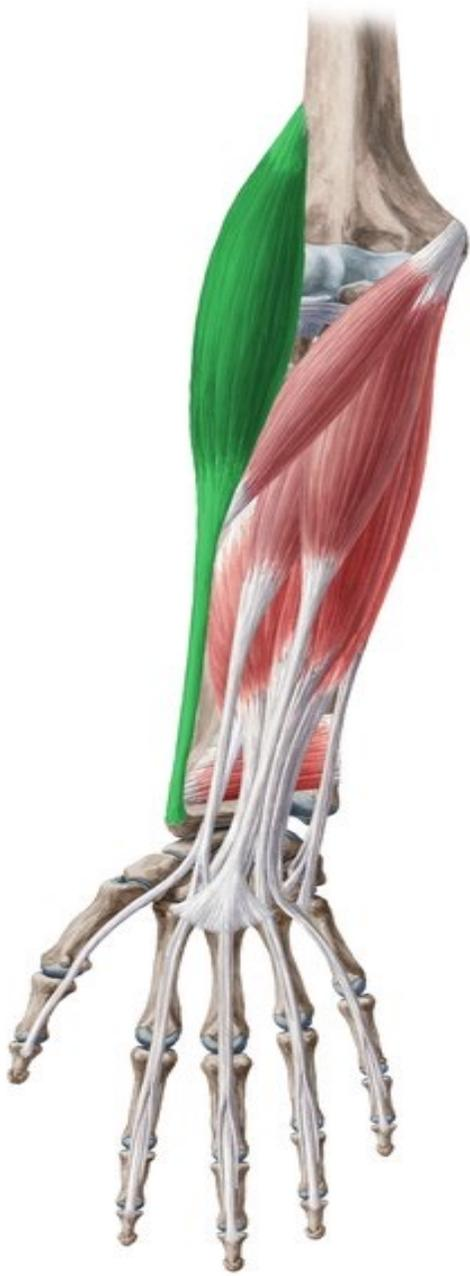

Brachioradialis



Extensor Digitorum



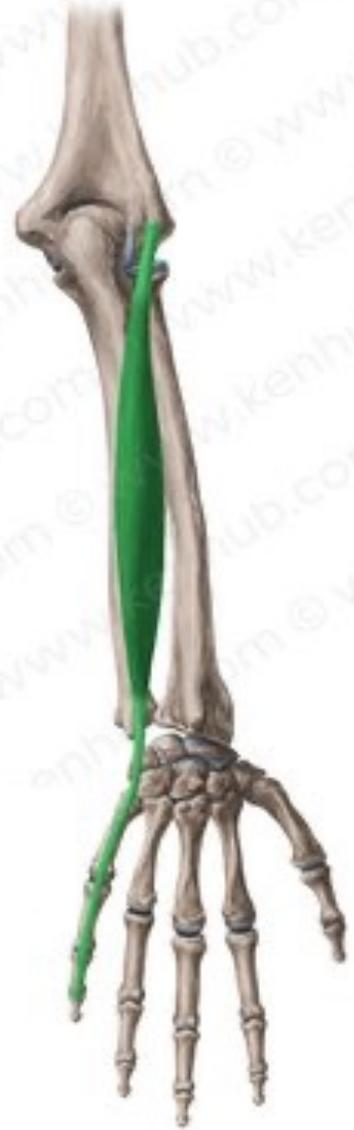

Extensor Digiti Minimi



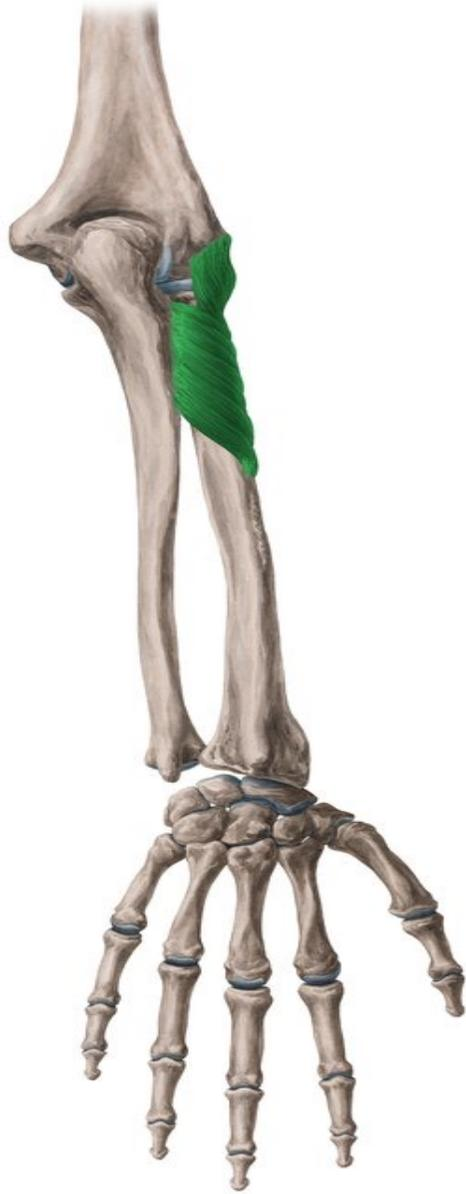

Supinator



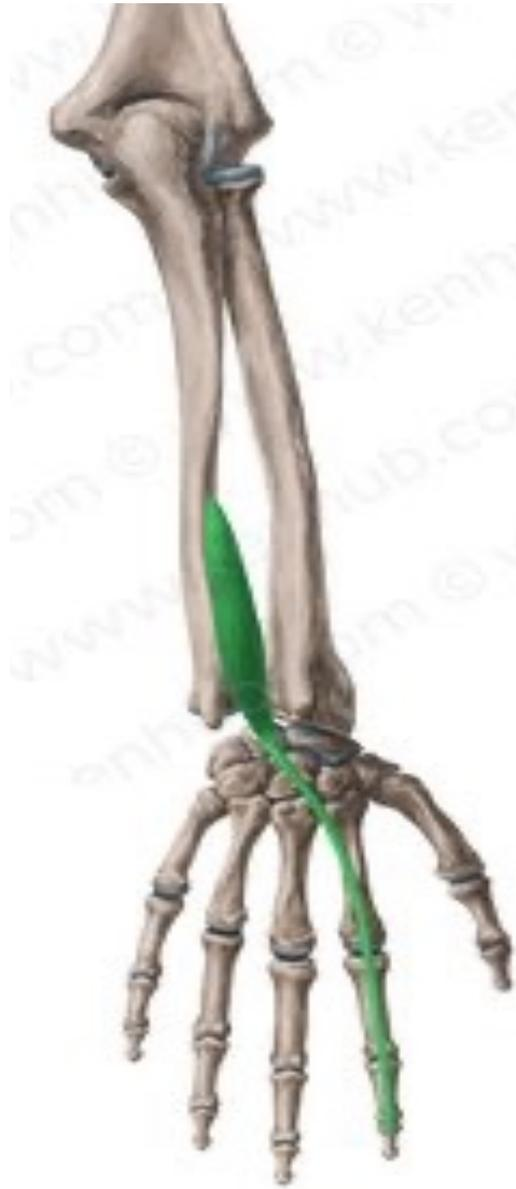

Extensor indicis



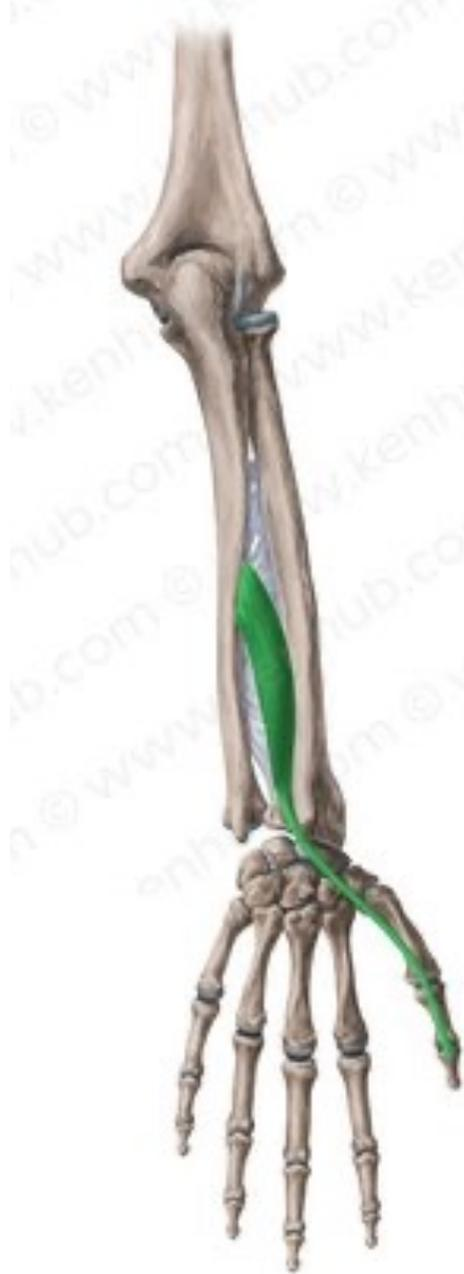

Extensor indicis



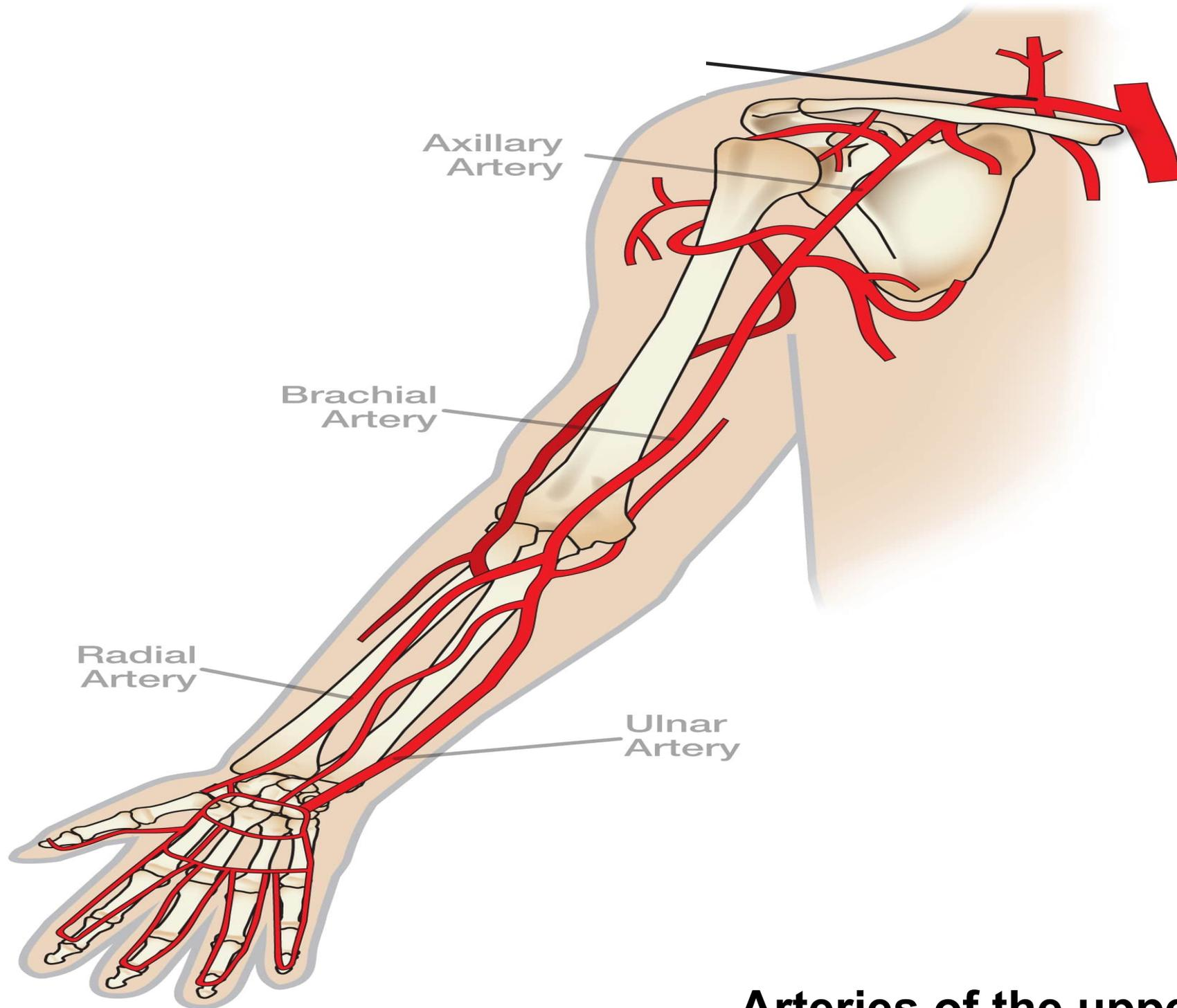

Arteries of the upper limb