

**The University Of Jordan
Faculty Of Medicine**

Hip Bone and Femur

Dr.Ahmed Salman

Associate Professor of Anatomy

Hip Bone

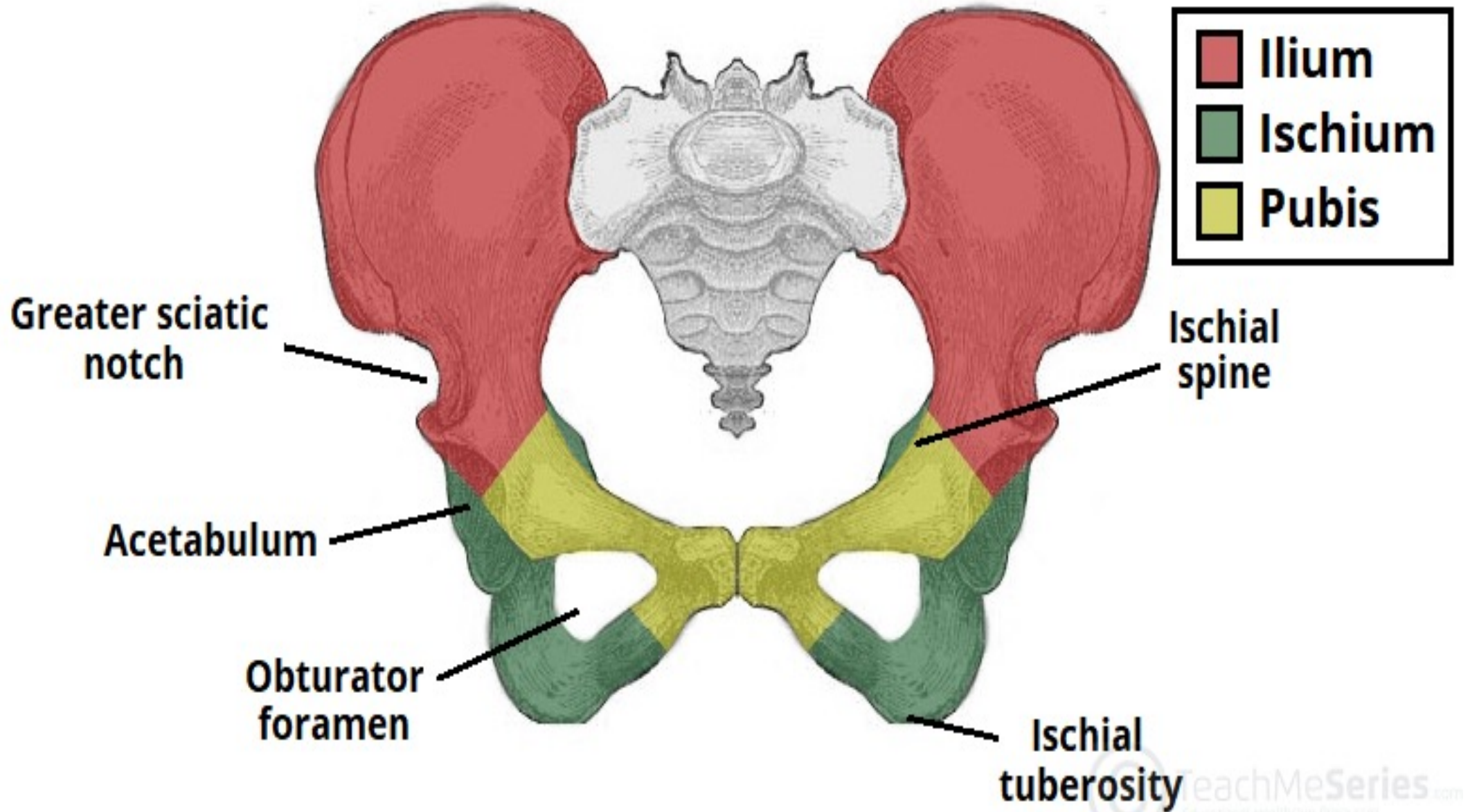

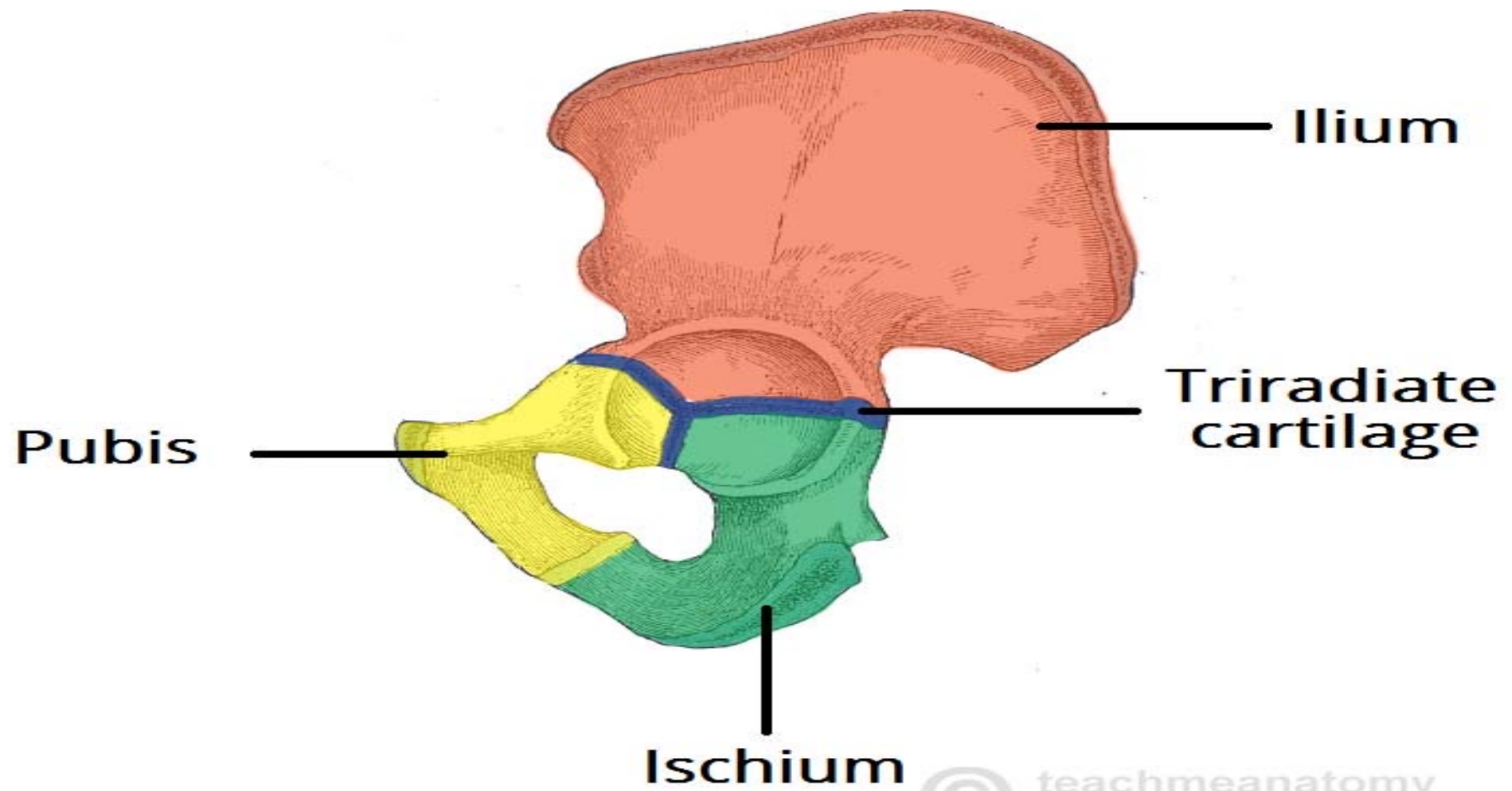

teachmeanatomy

The #1 Applied Human Anatomy Site on the Web

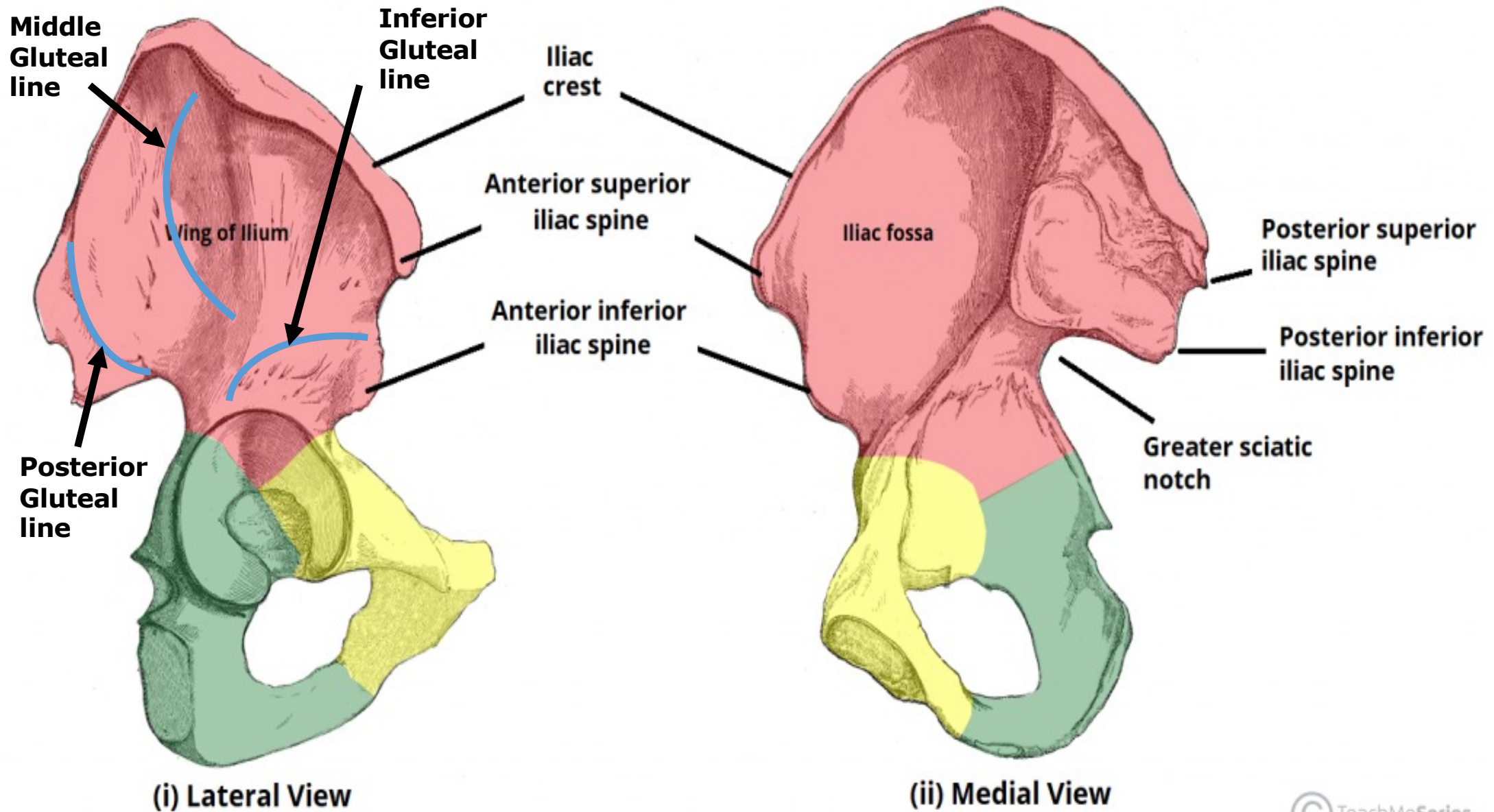

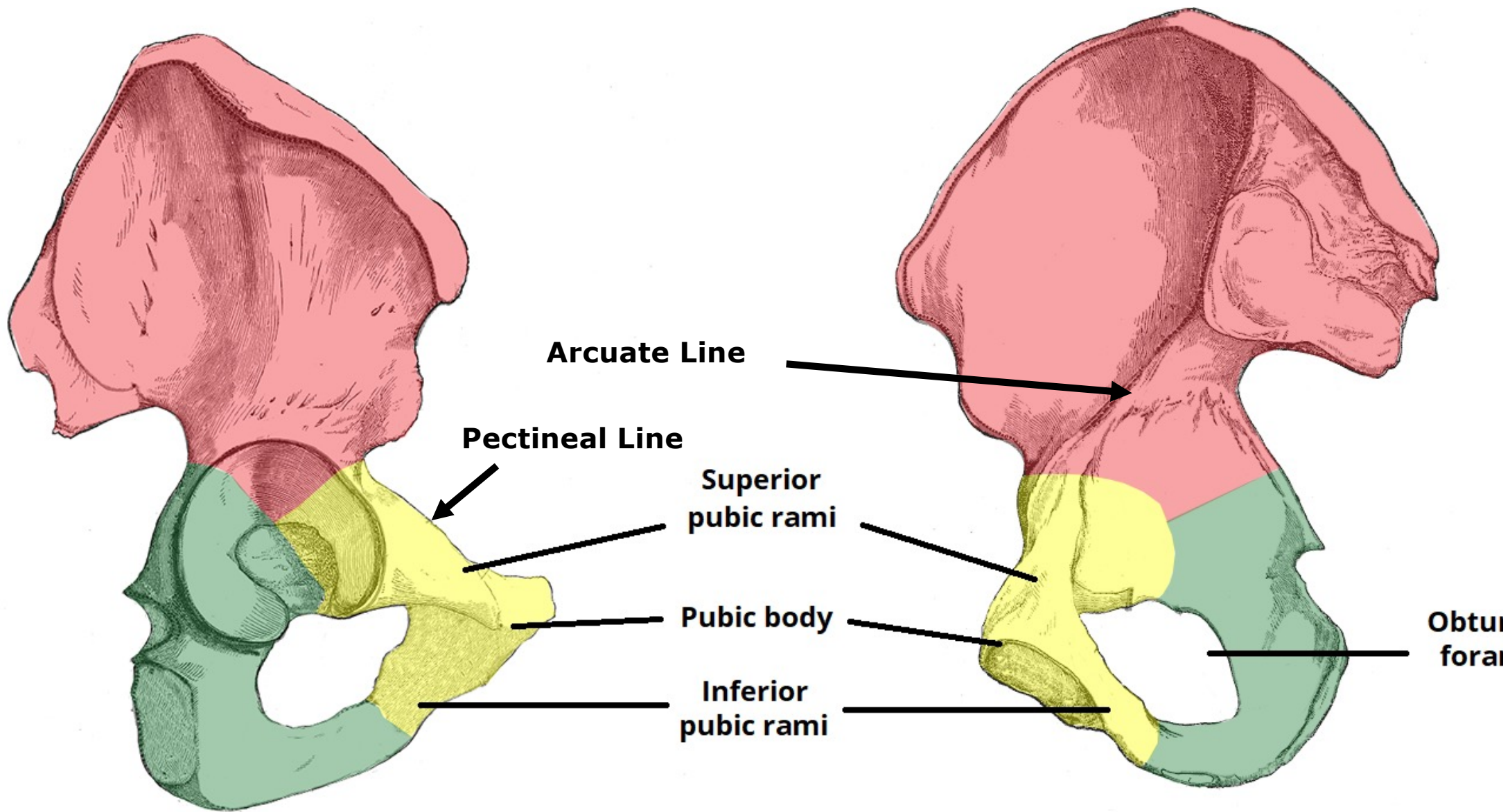

(i) Lateral View

(ii) Medial View

(i) Lateral View



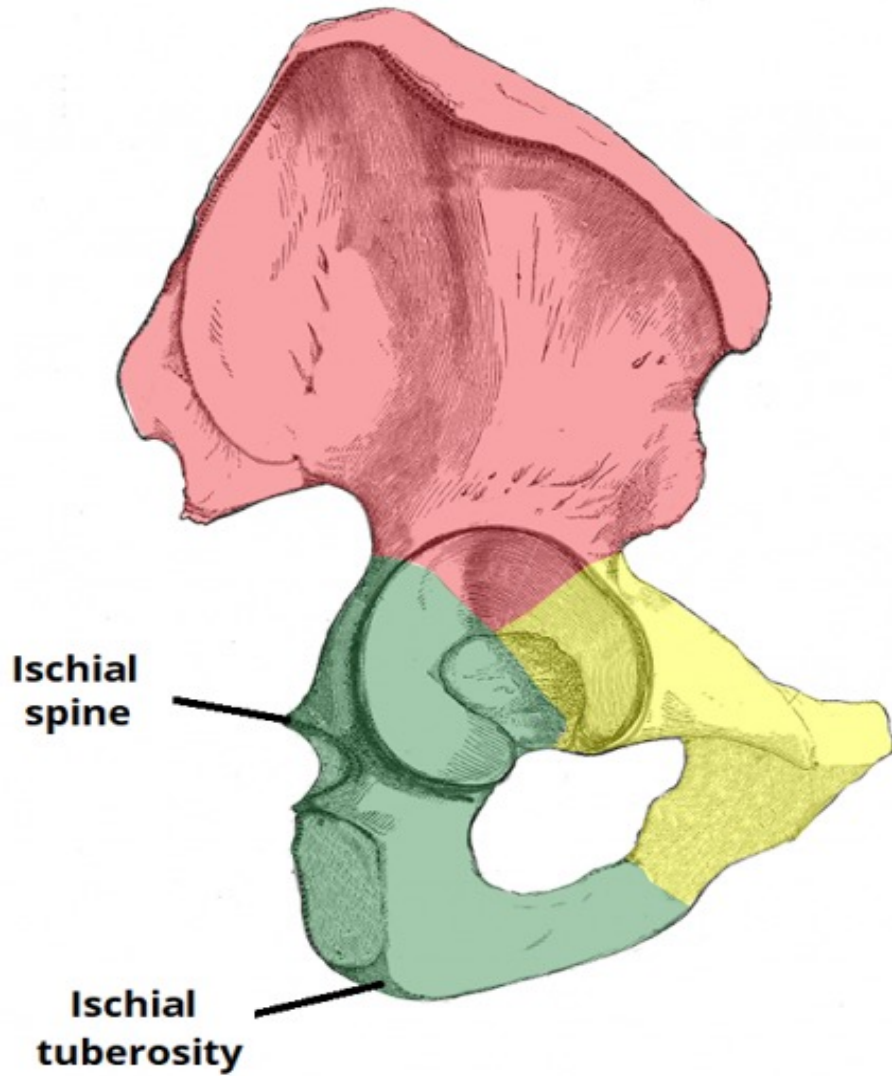

(ii) Medial View



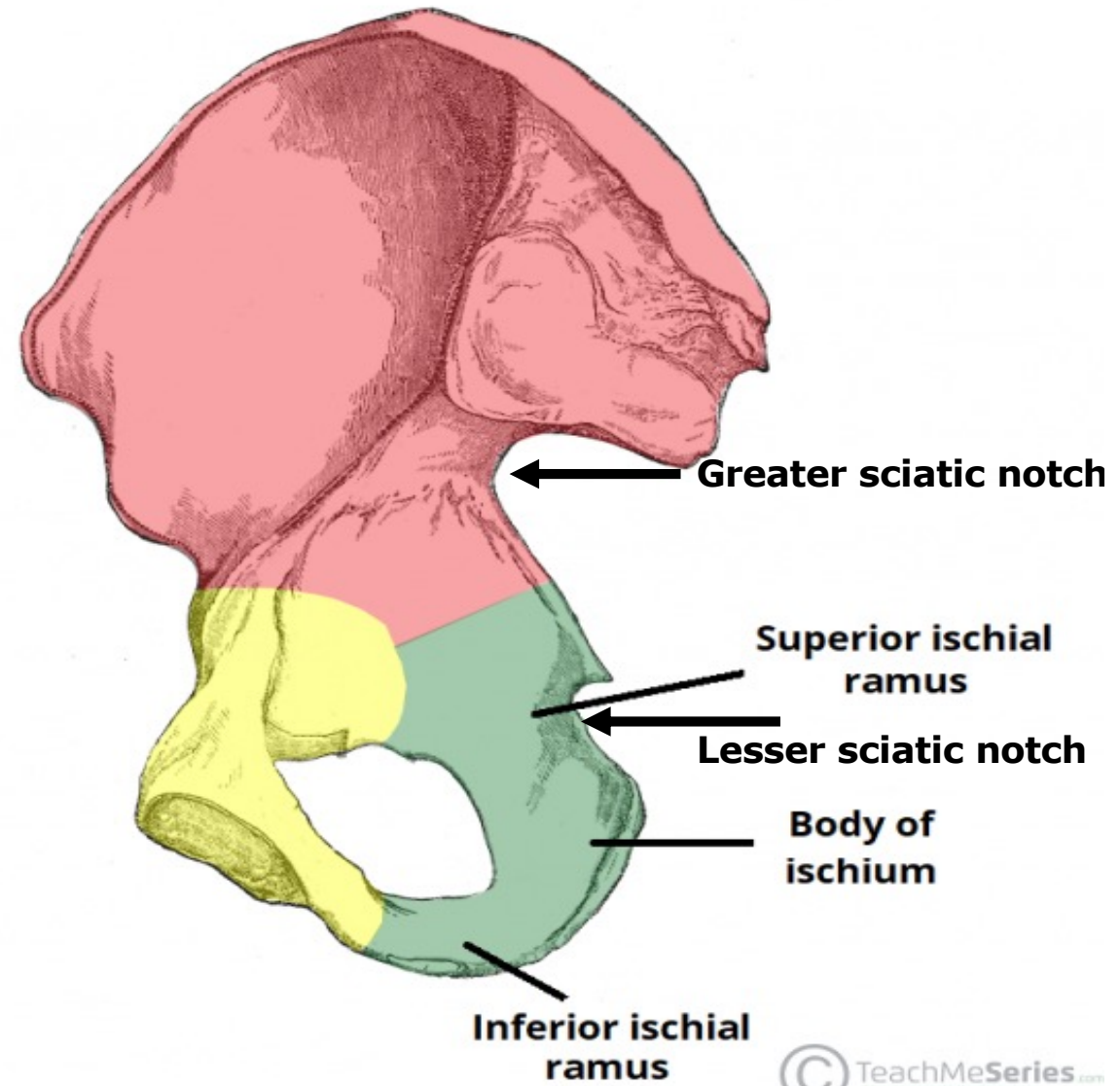

TEST YOUR KNOELDGE

Anterior superior iliac spine



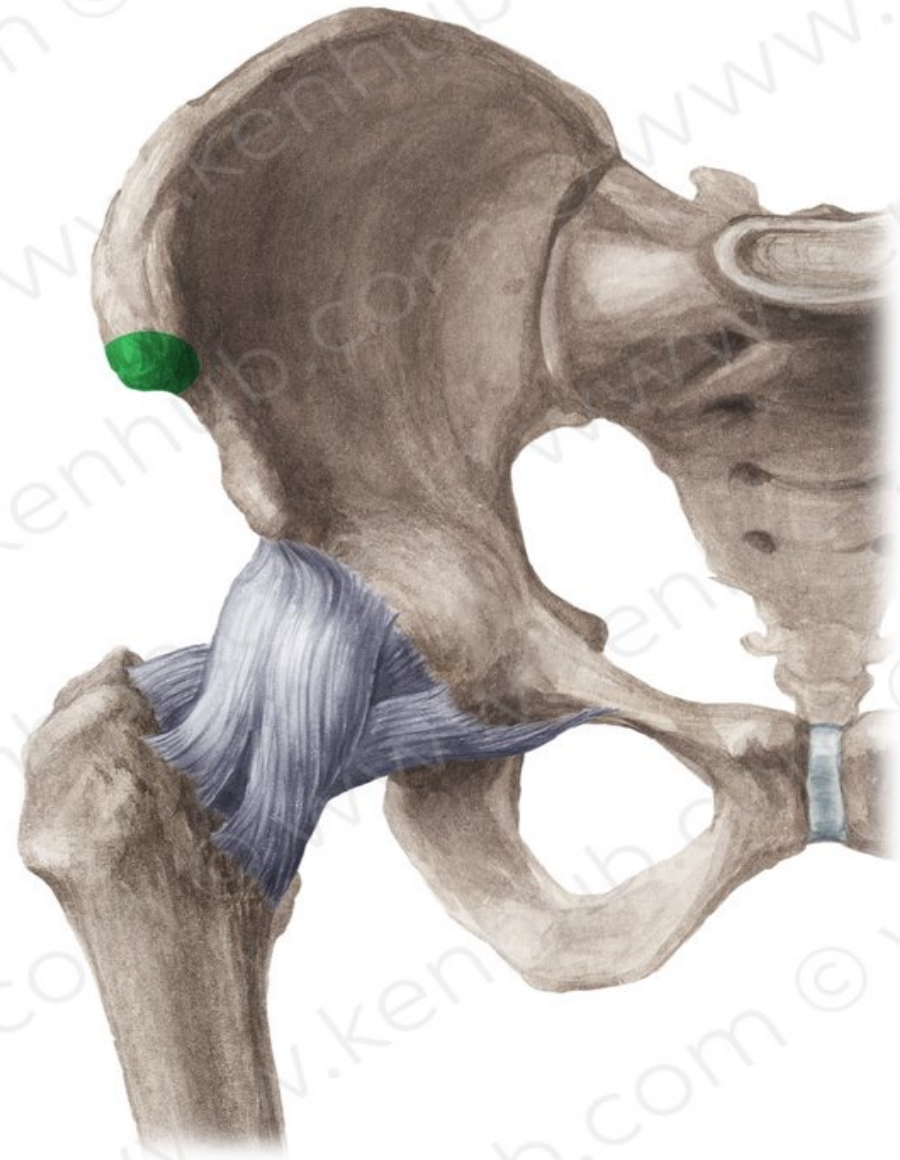

Arcuate line



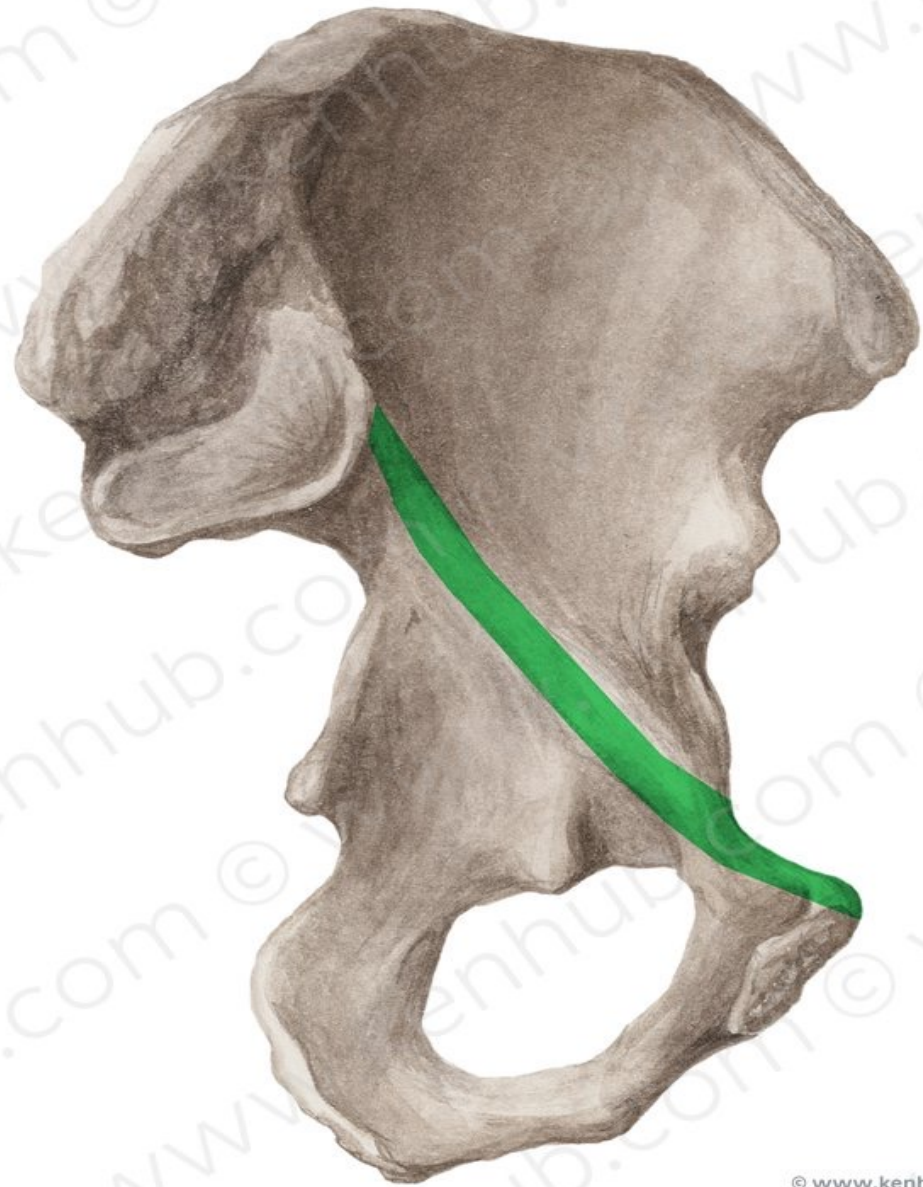

Inferior Gluteal line



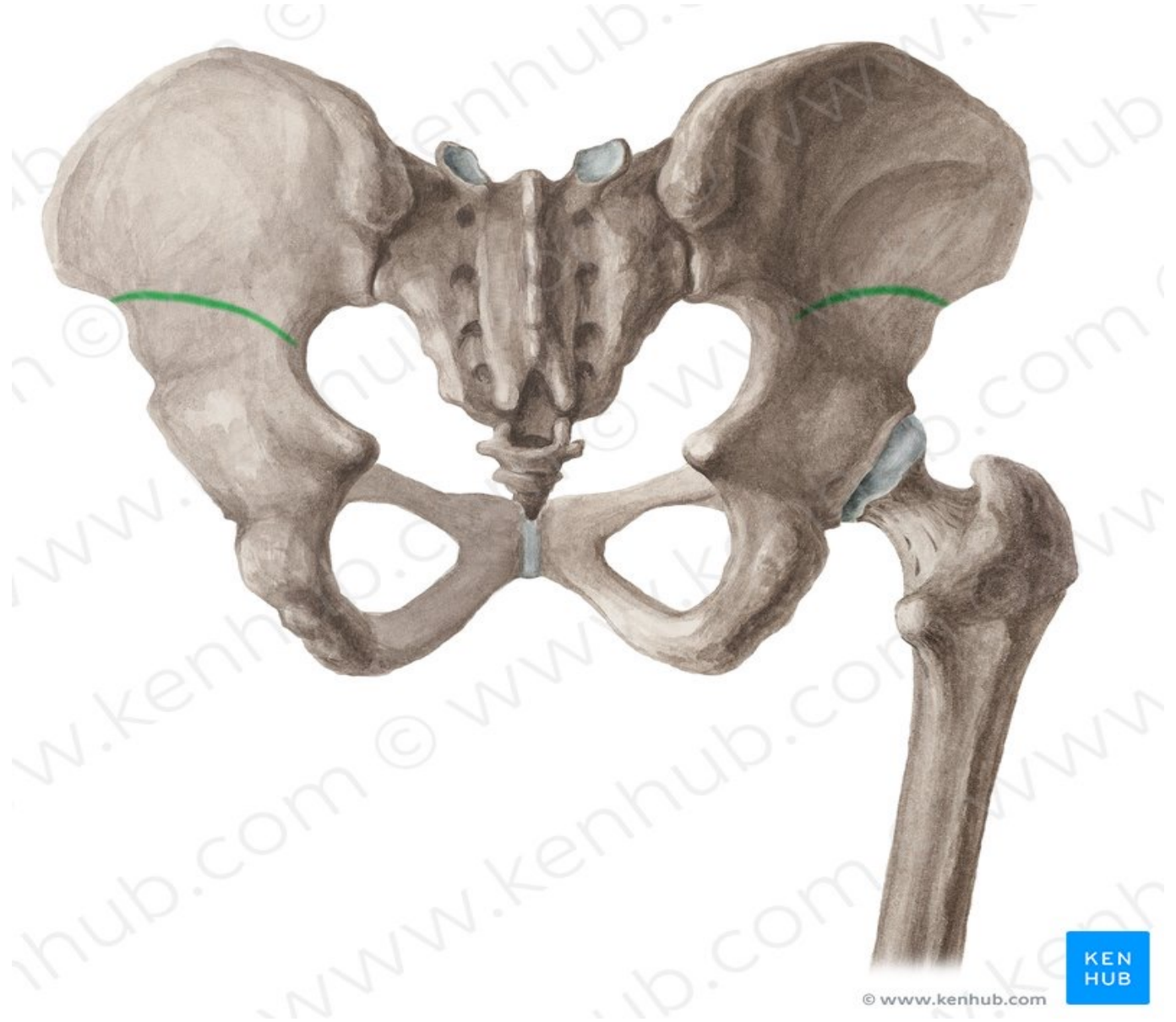

Middle Gluteal line



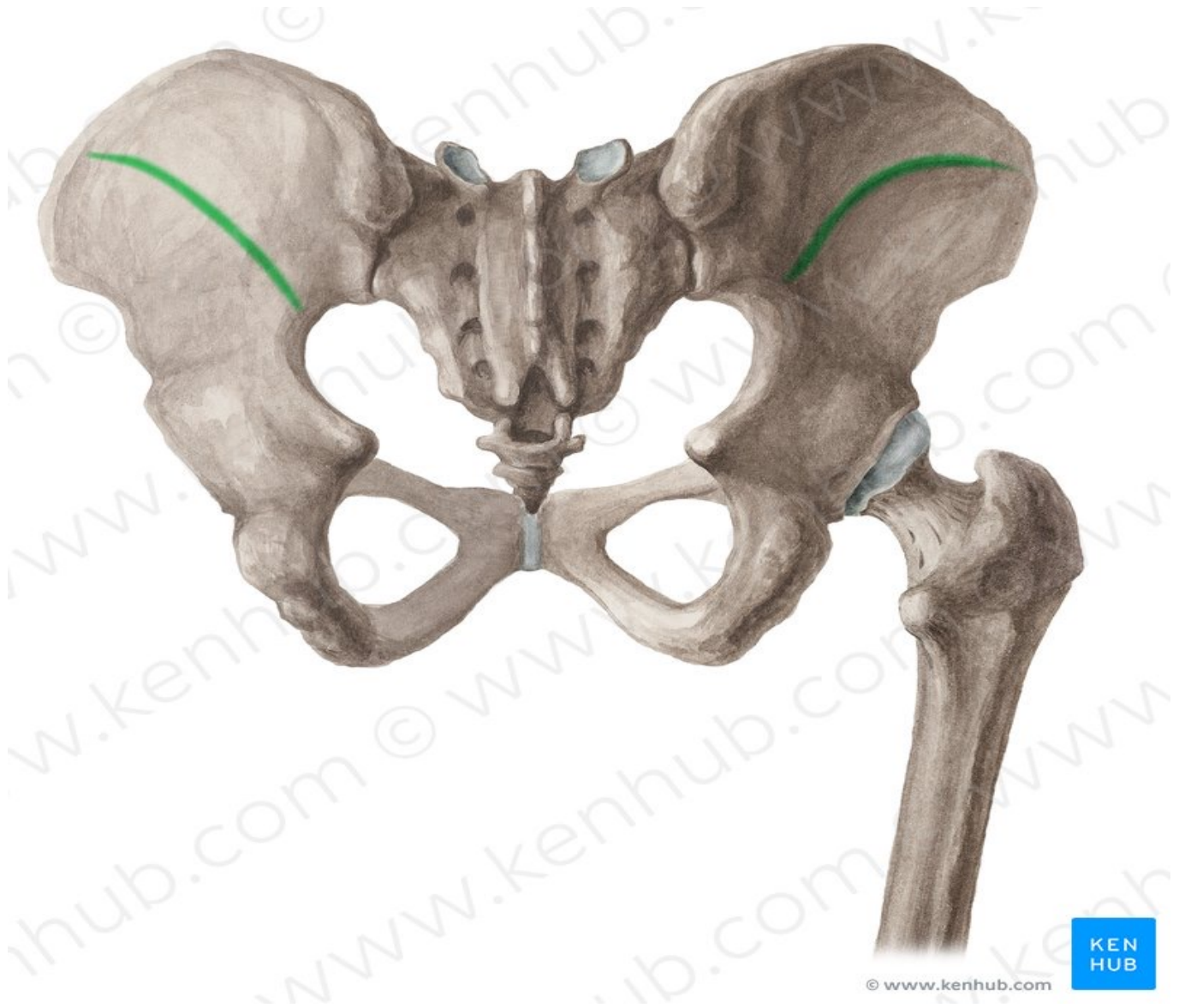

Posterior Gluteal line



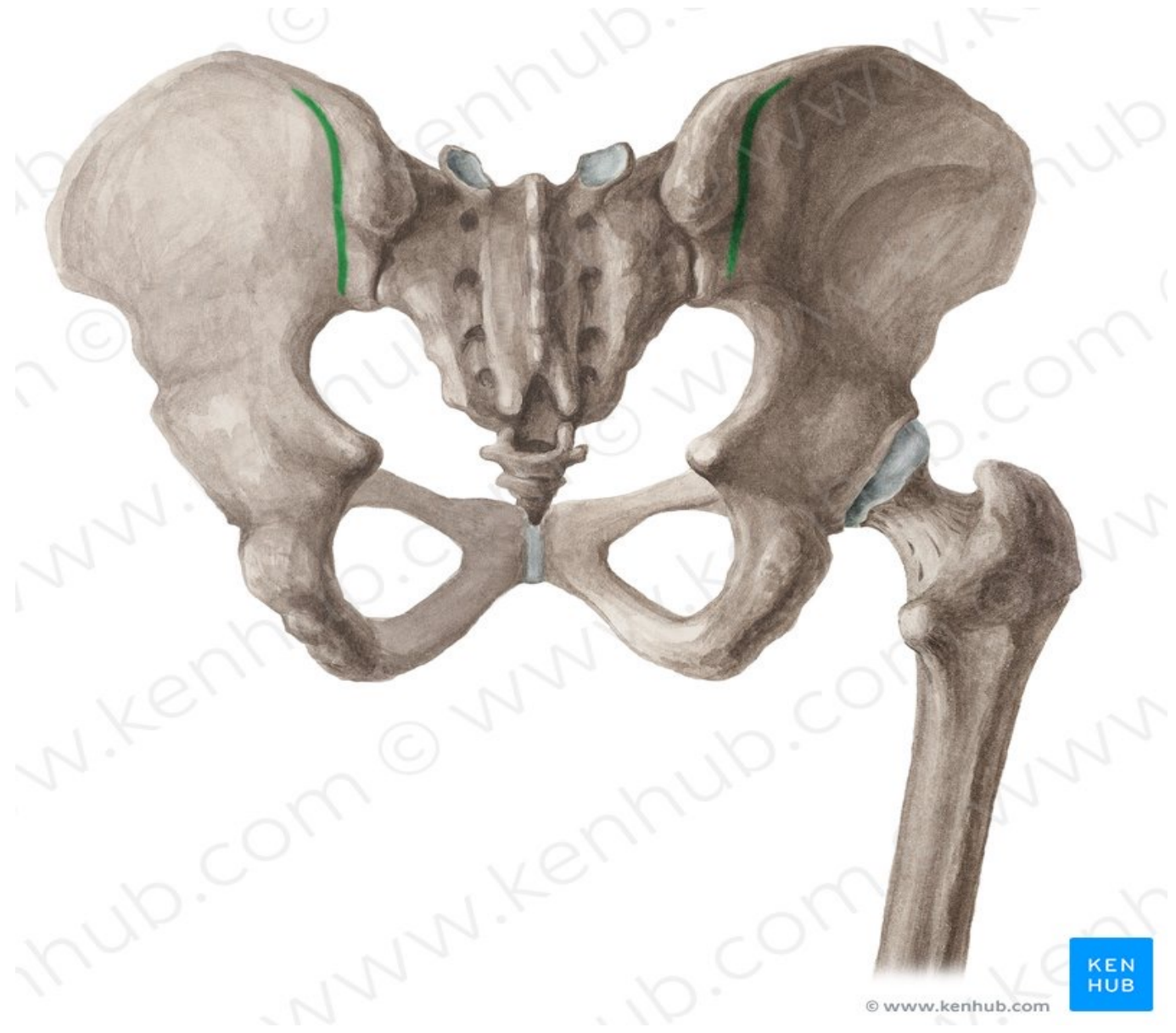

Iliac Fossa



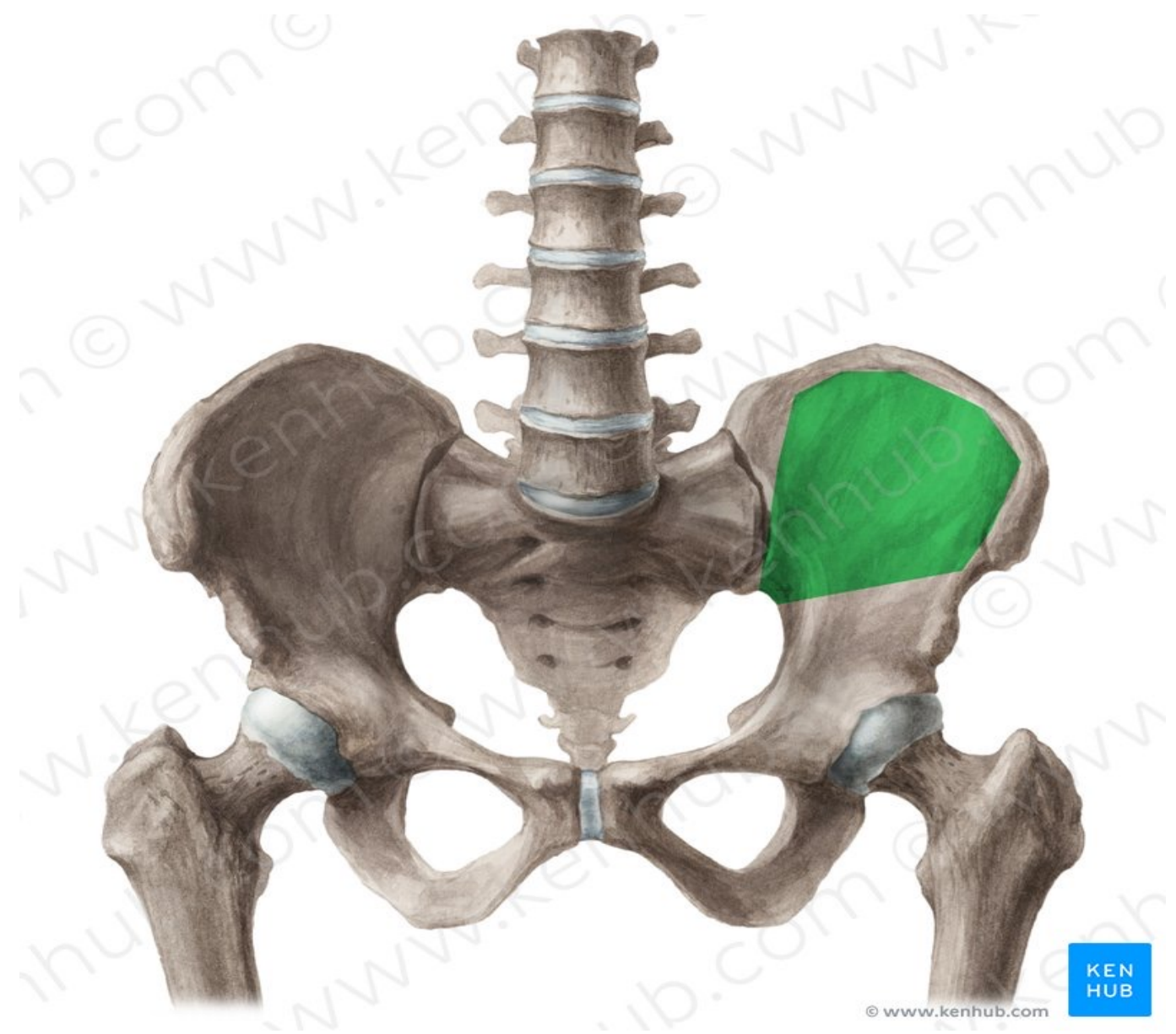

Iliac crest



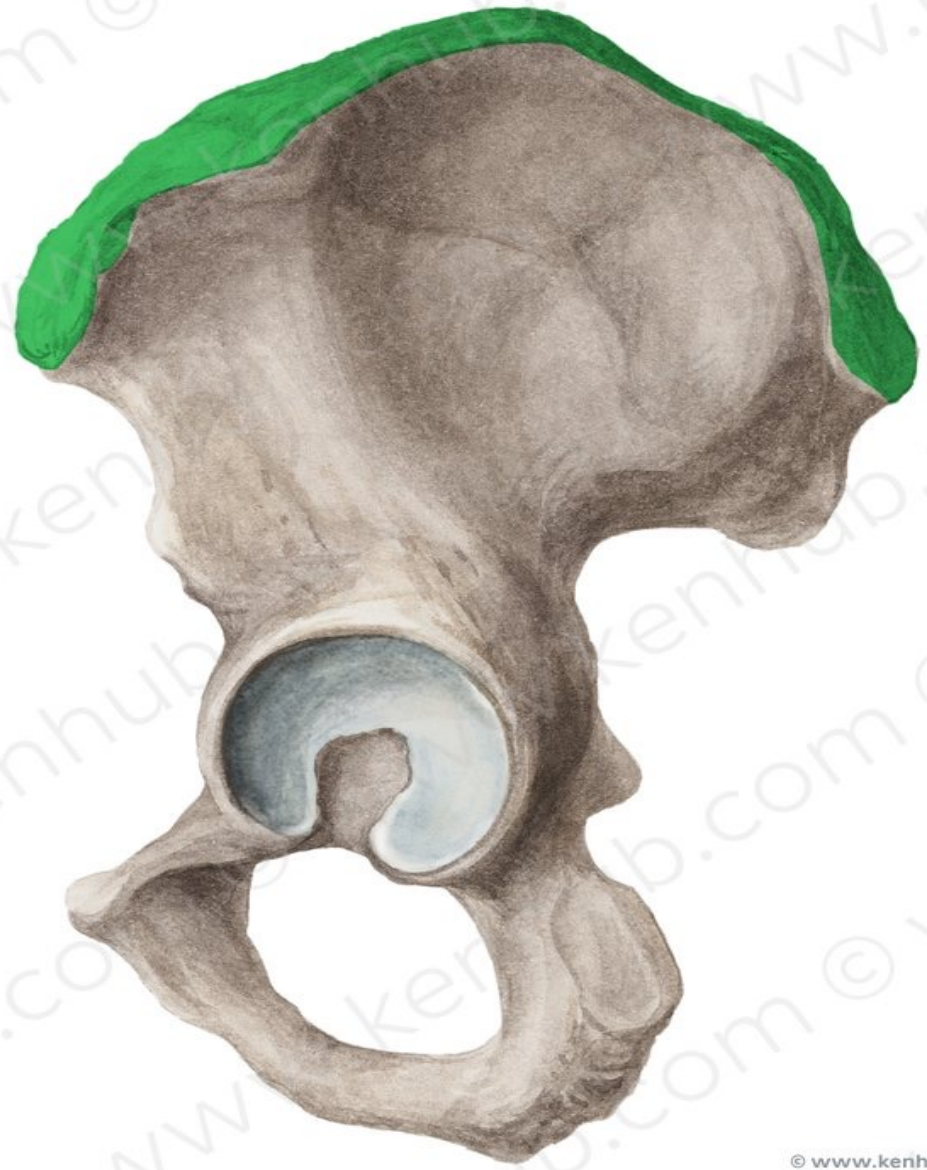

Auricular surface



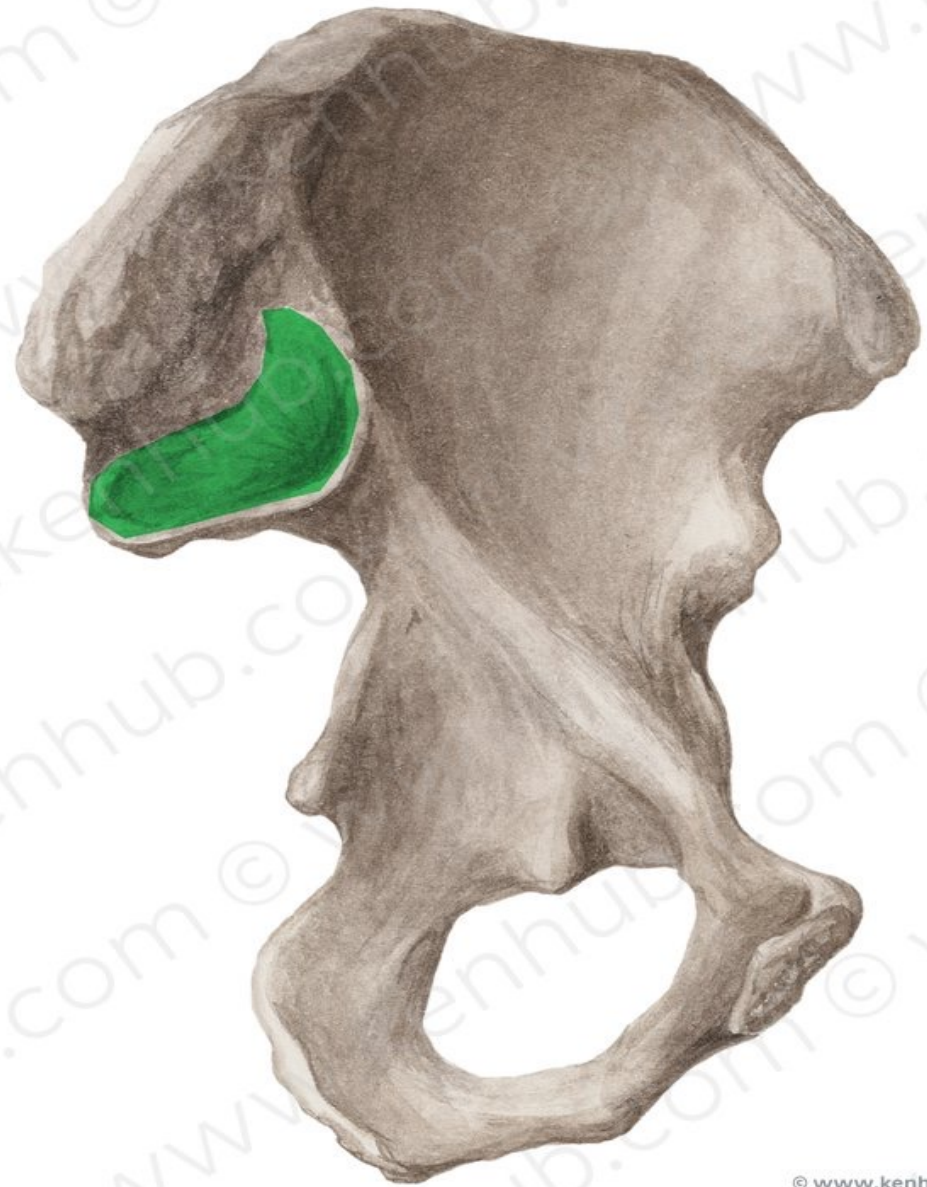

Ischial spine



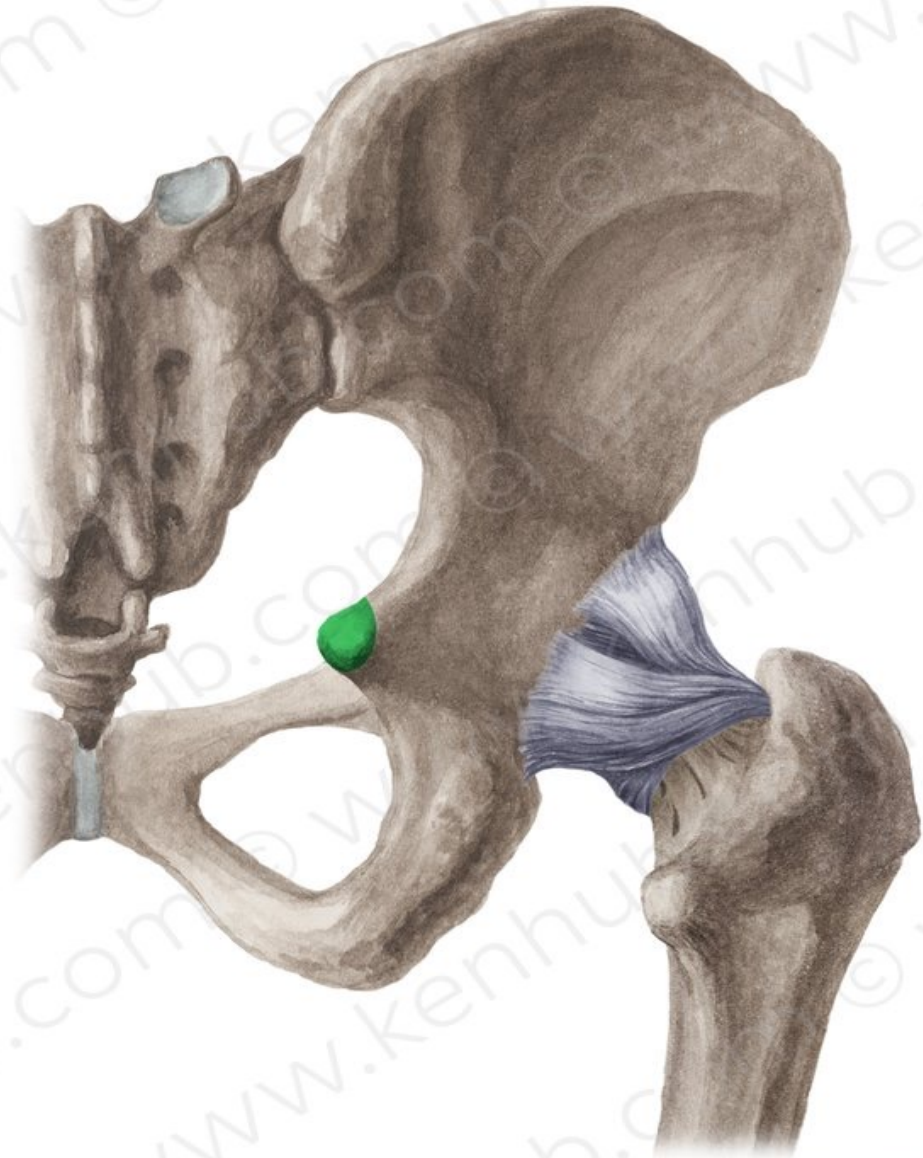

Ischial Tuberosity



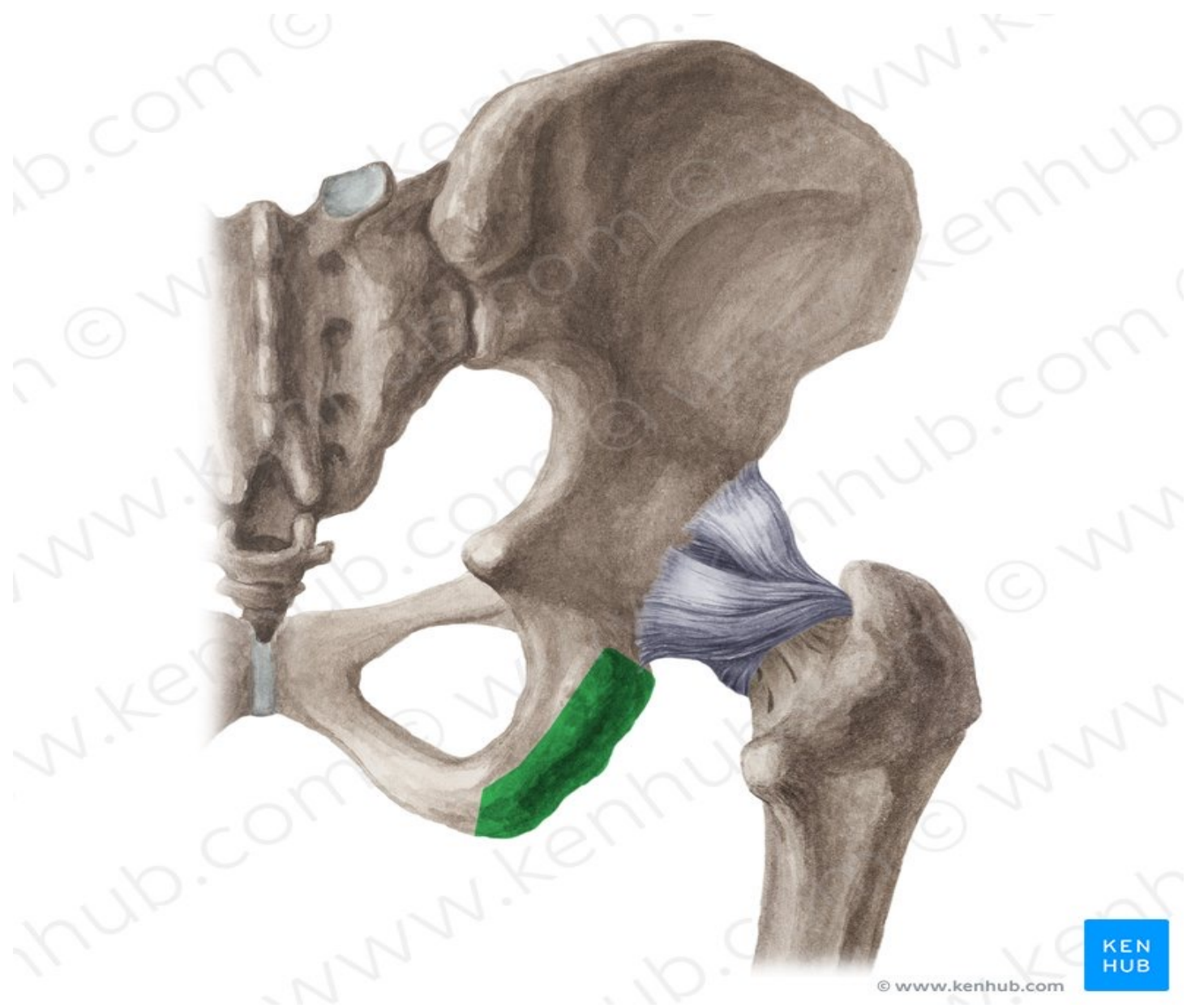

Ischial ramus



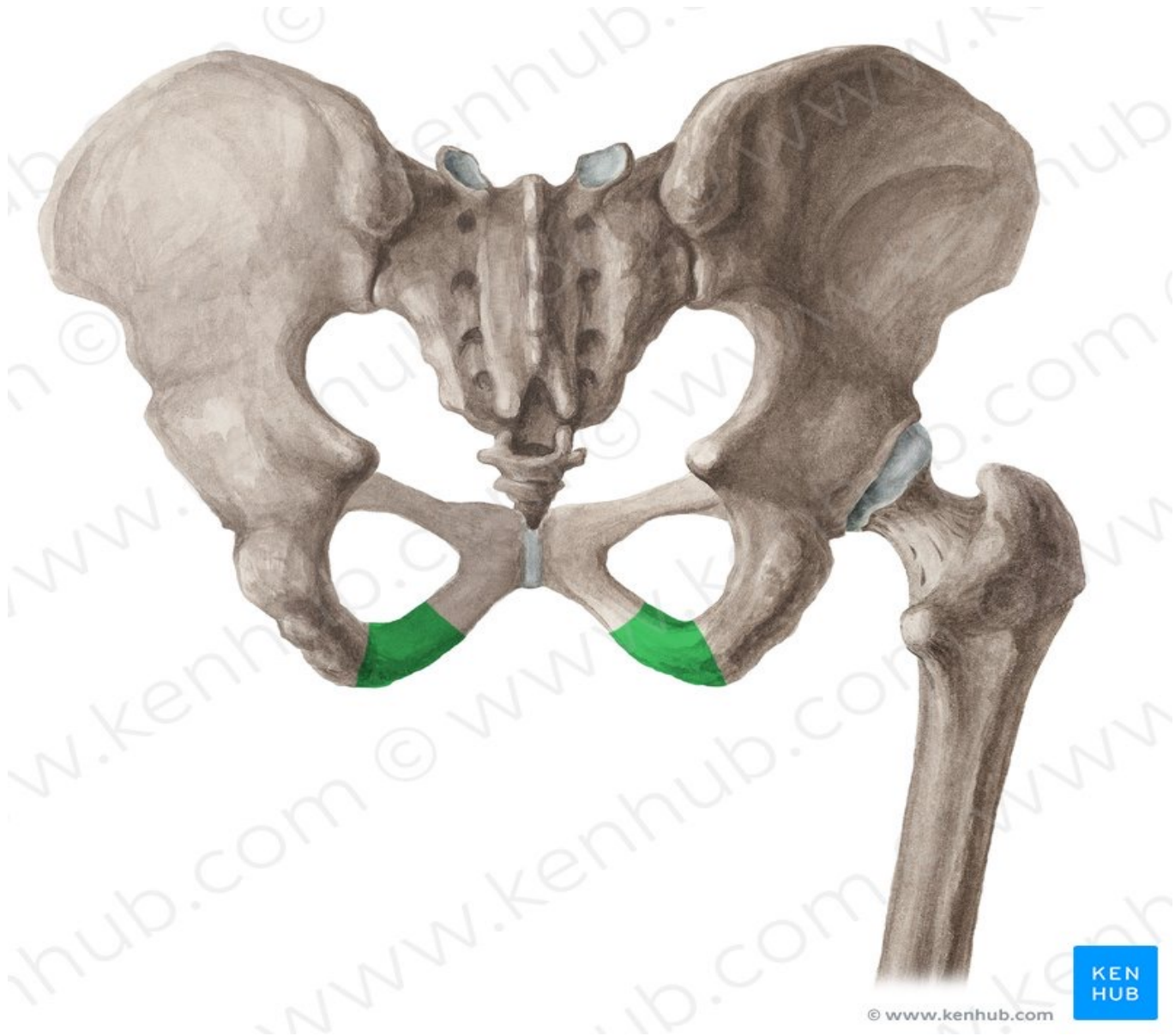

Pubic tubercle

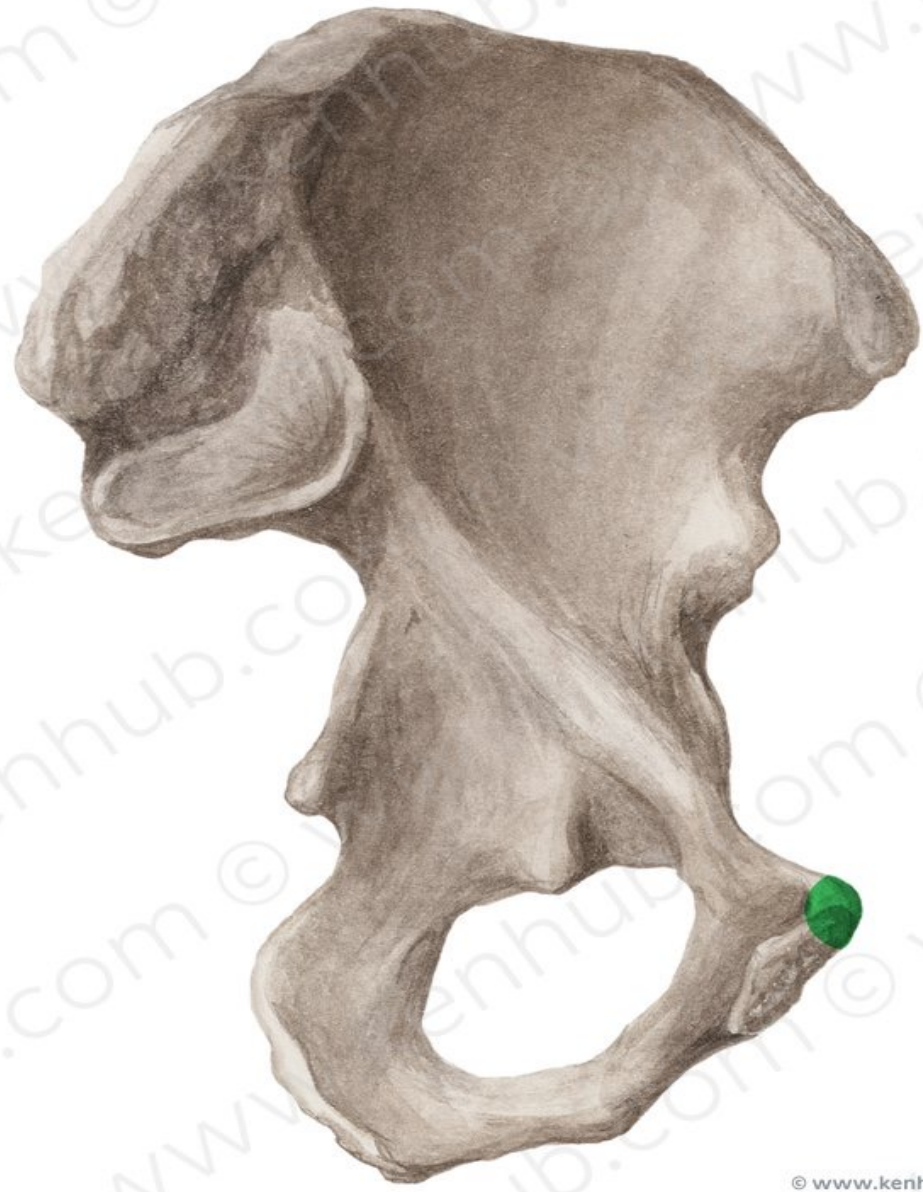

Superior pubic ramus

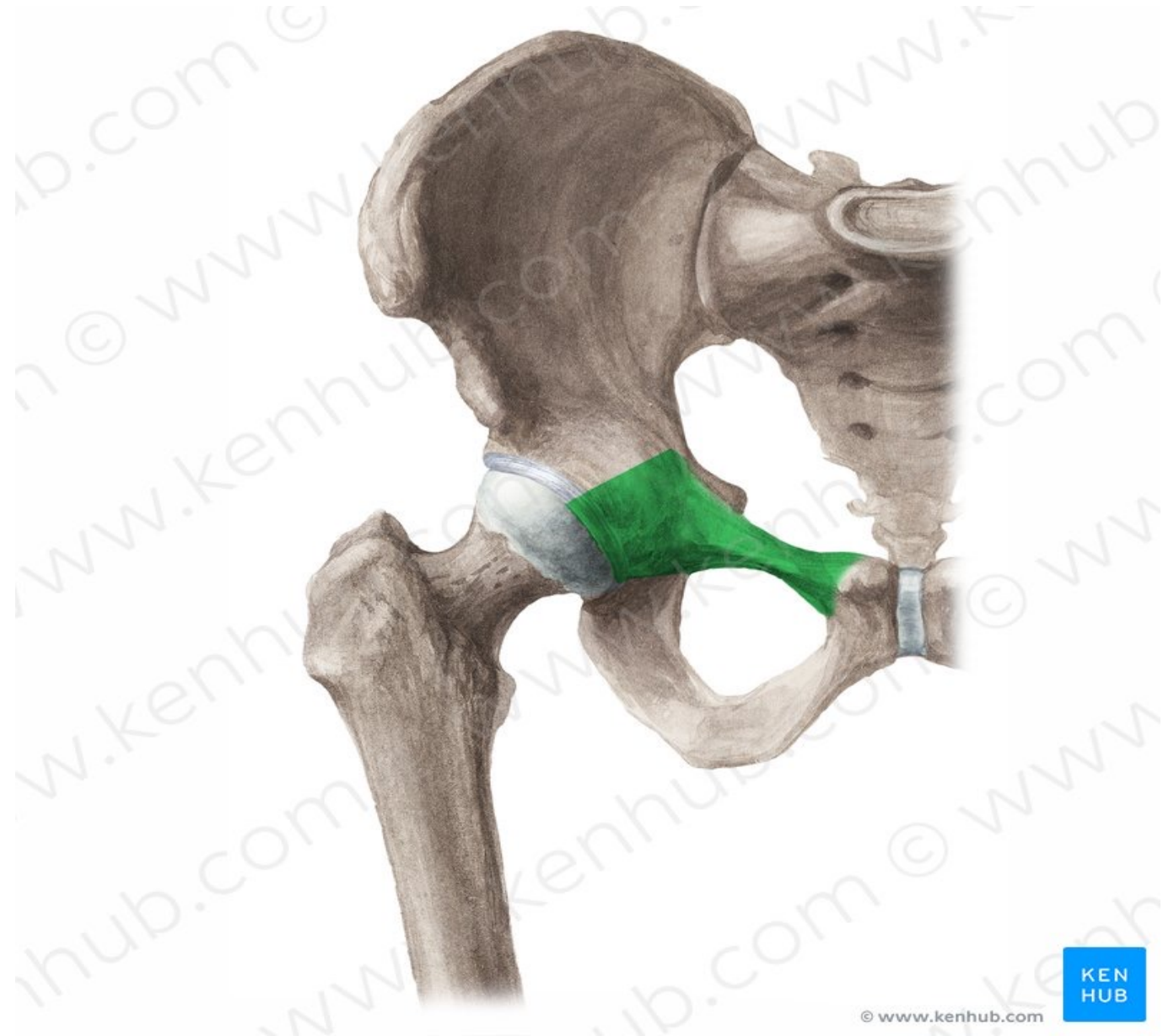

FEMUR

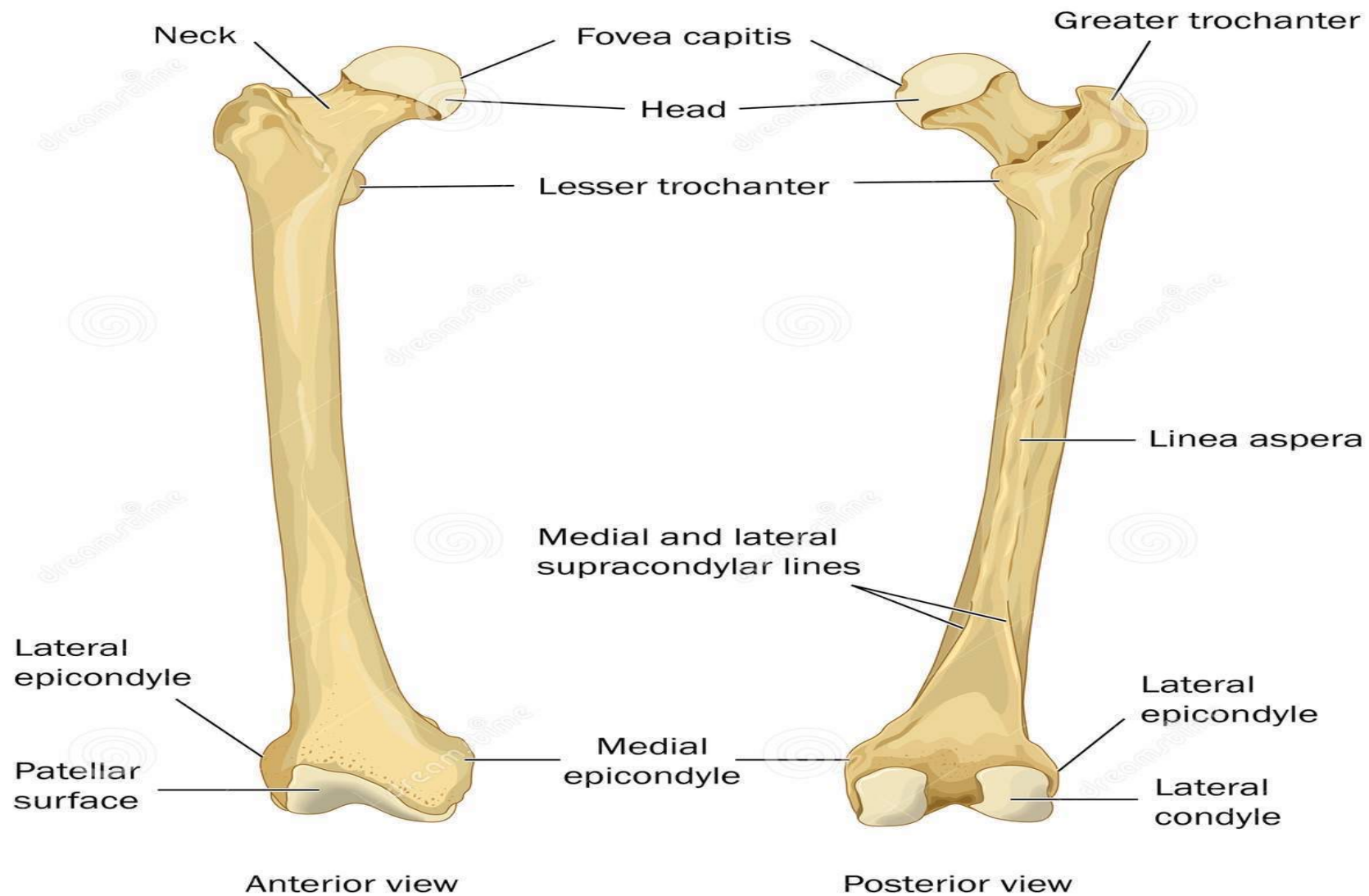

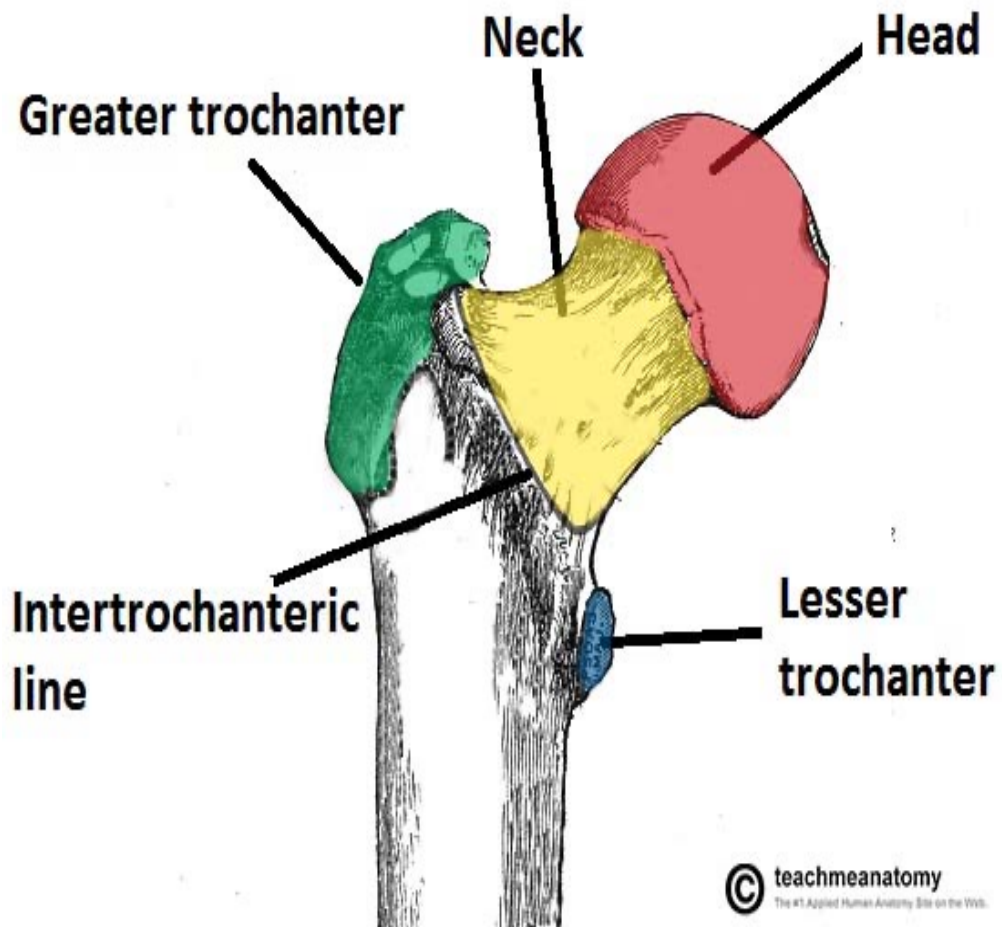

Anterior View



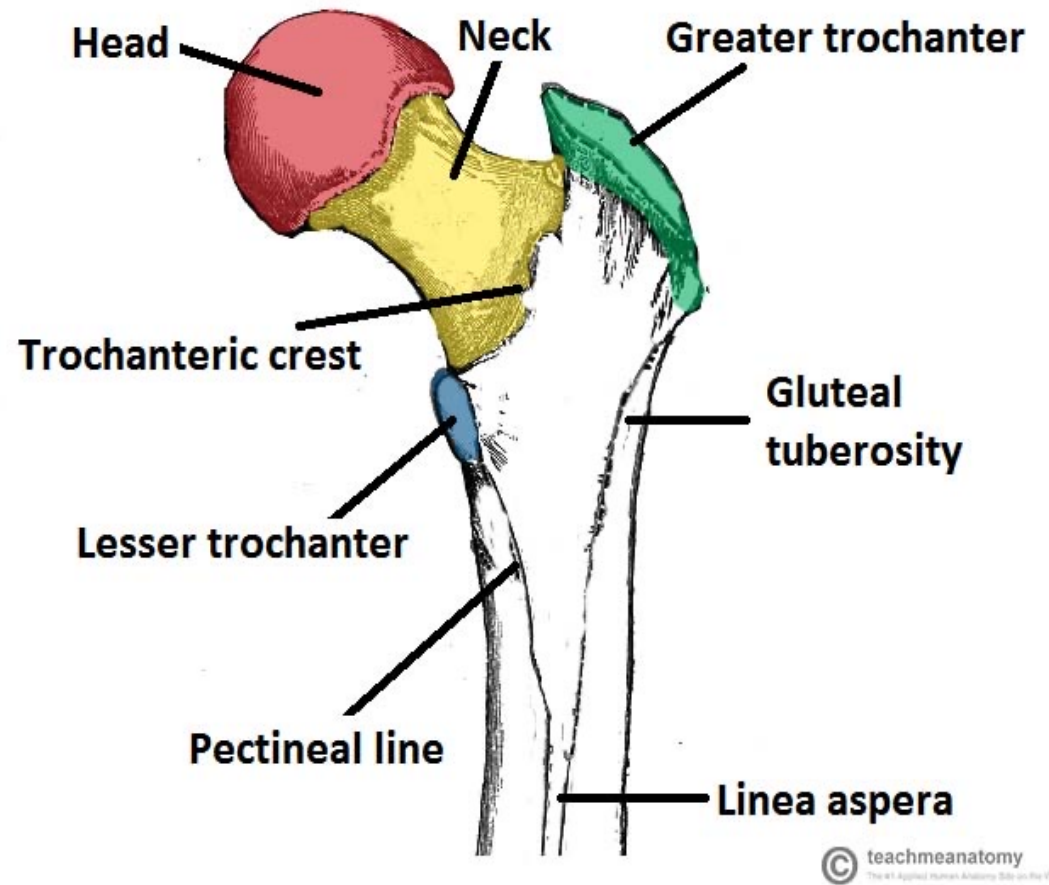

Posterior View



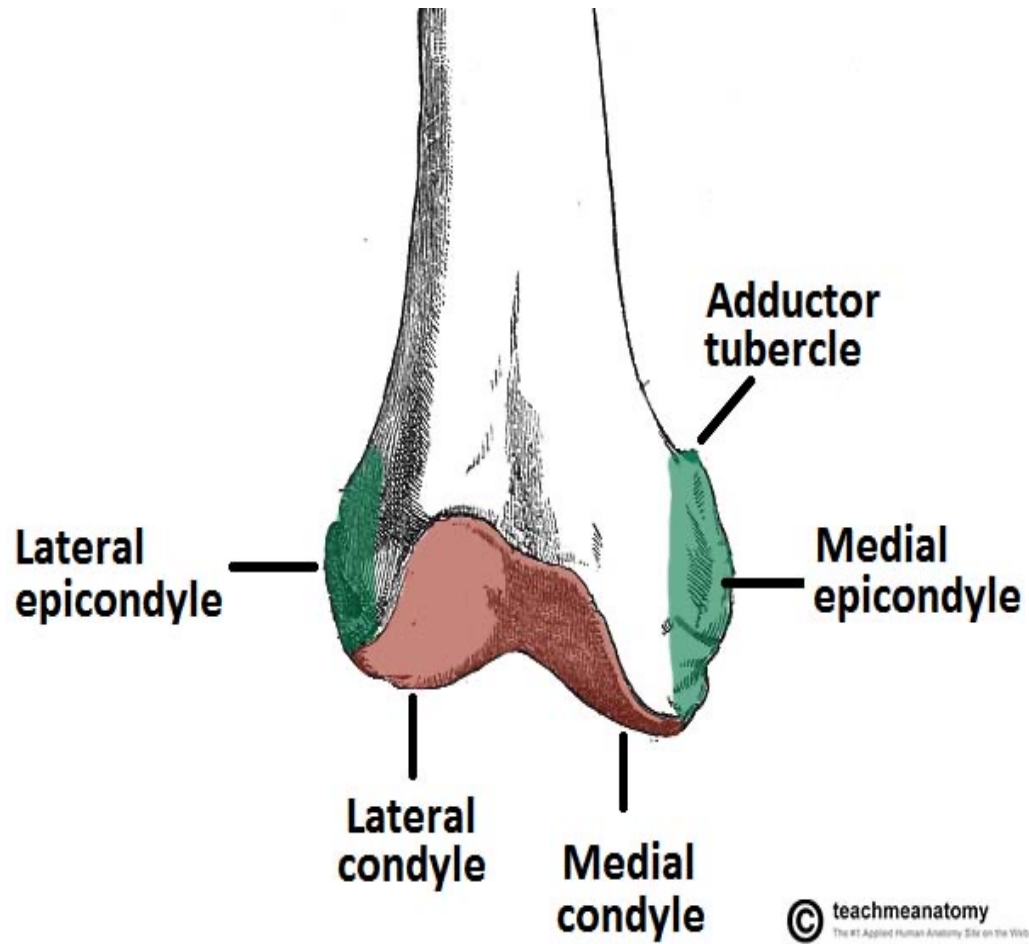

Anterior View



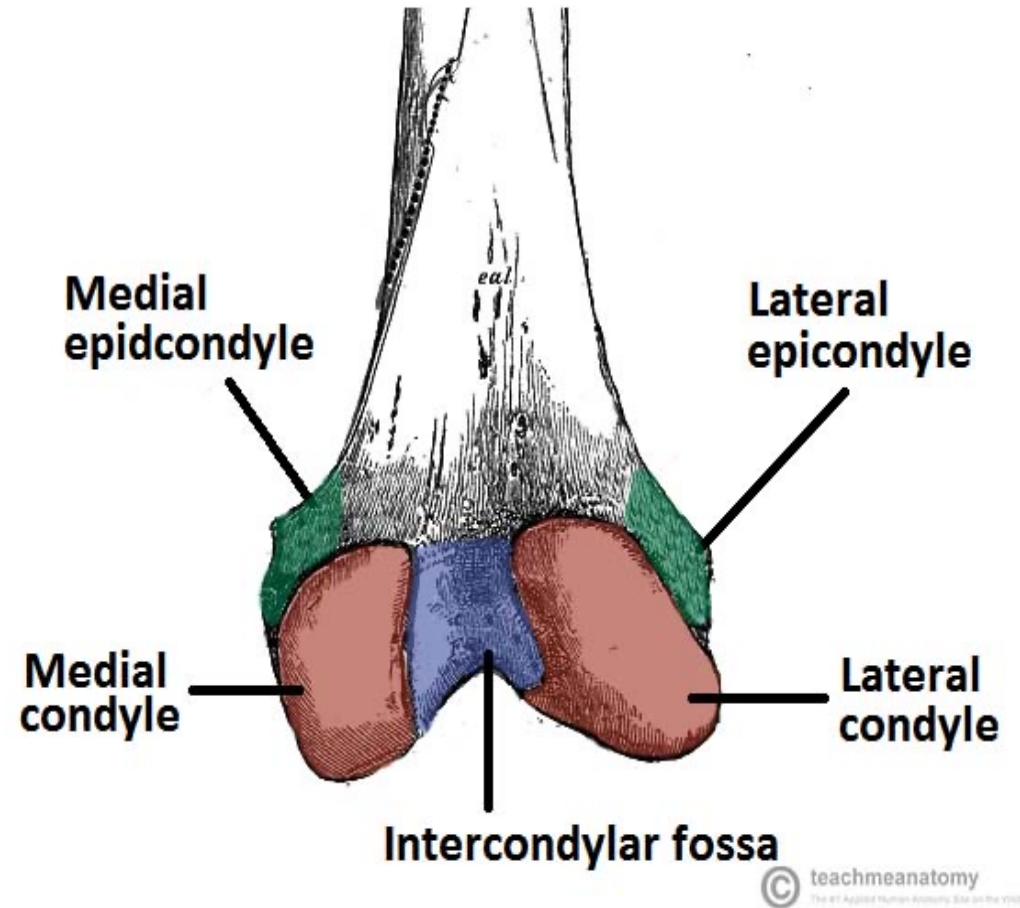

Posterior View





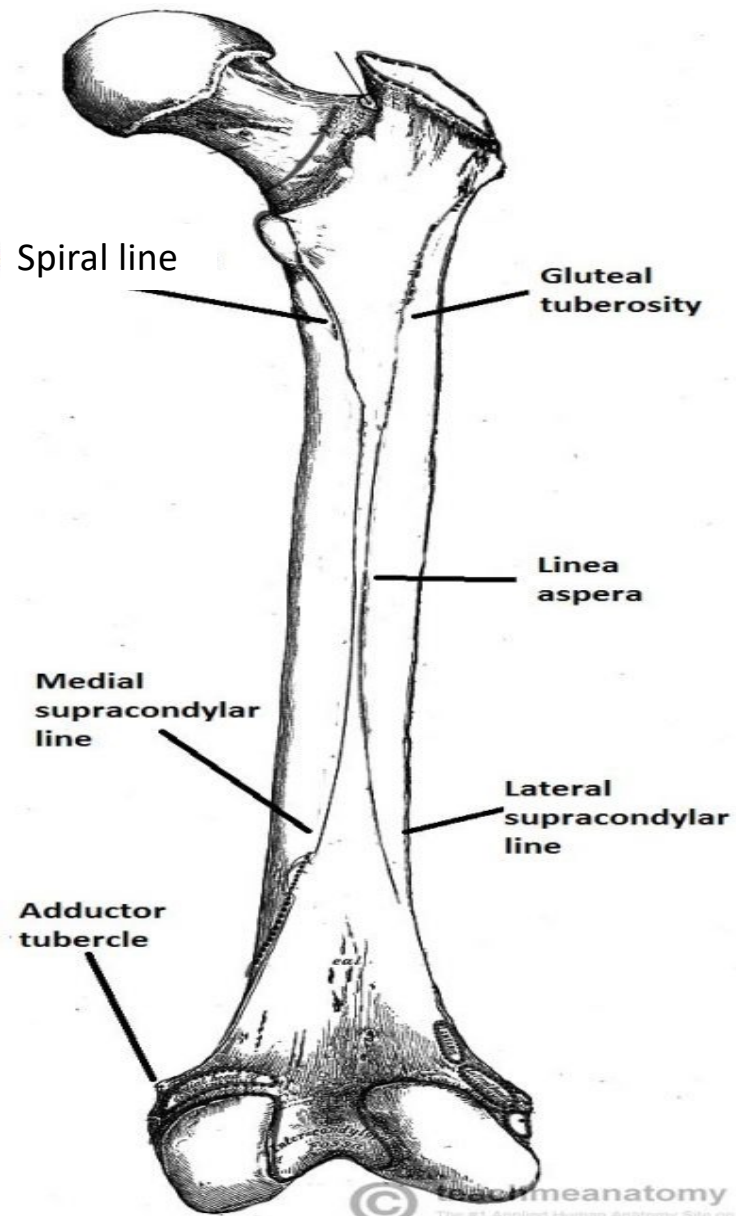

TEST YOUR KNOELDGE

Intercondylar fossa



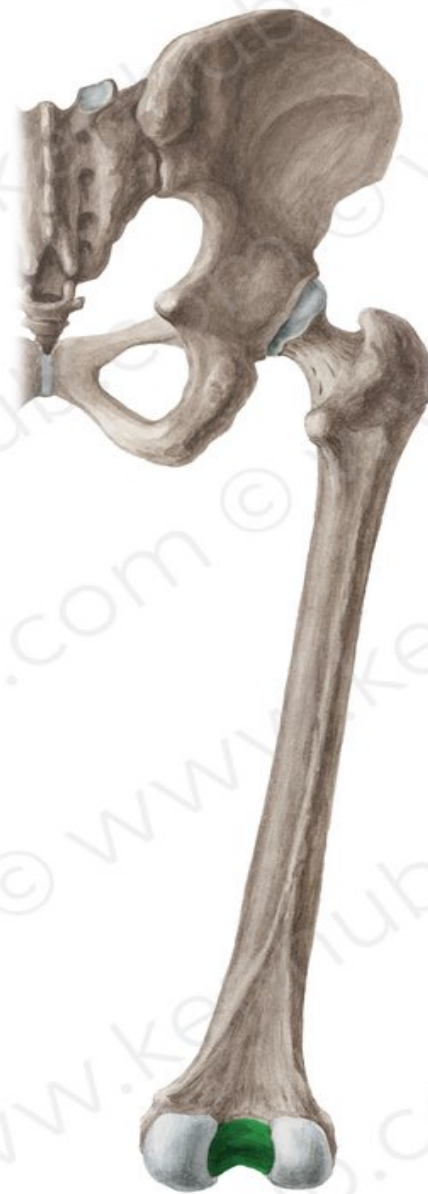

- 1-Linea Aspera**
- 2-Medial supracondylar line**
- 3-Lateral supracondylar line**



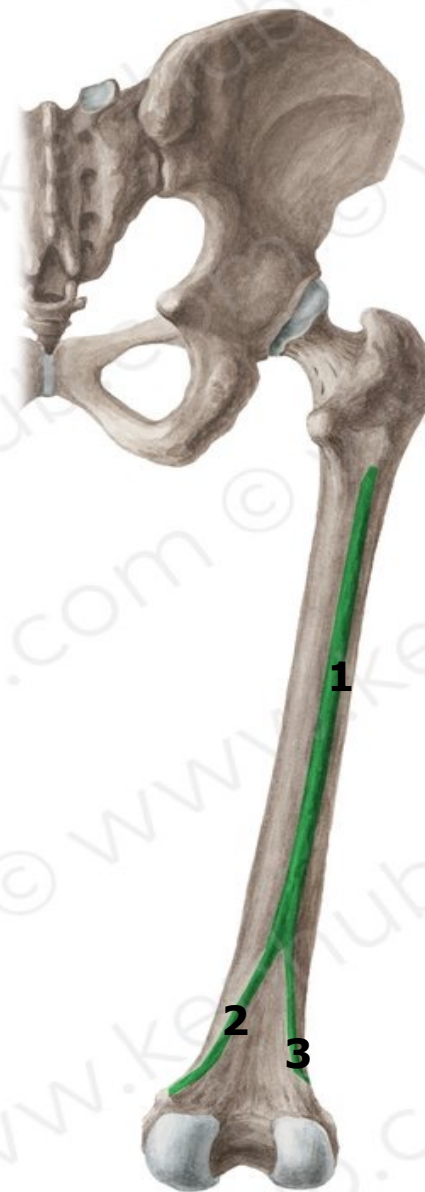

Intertrochanteric crest



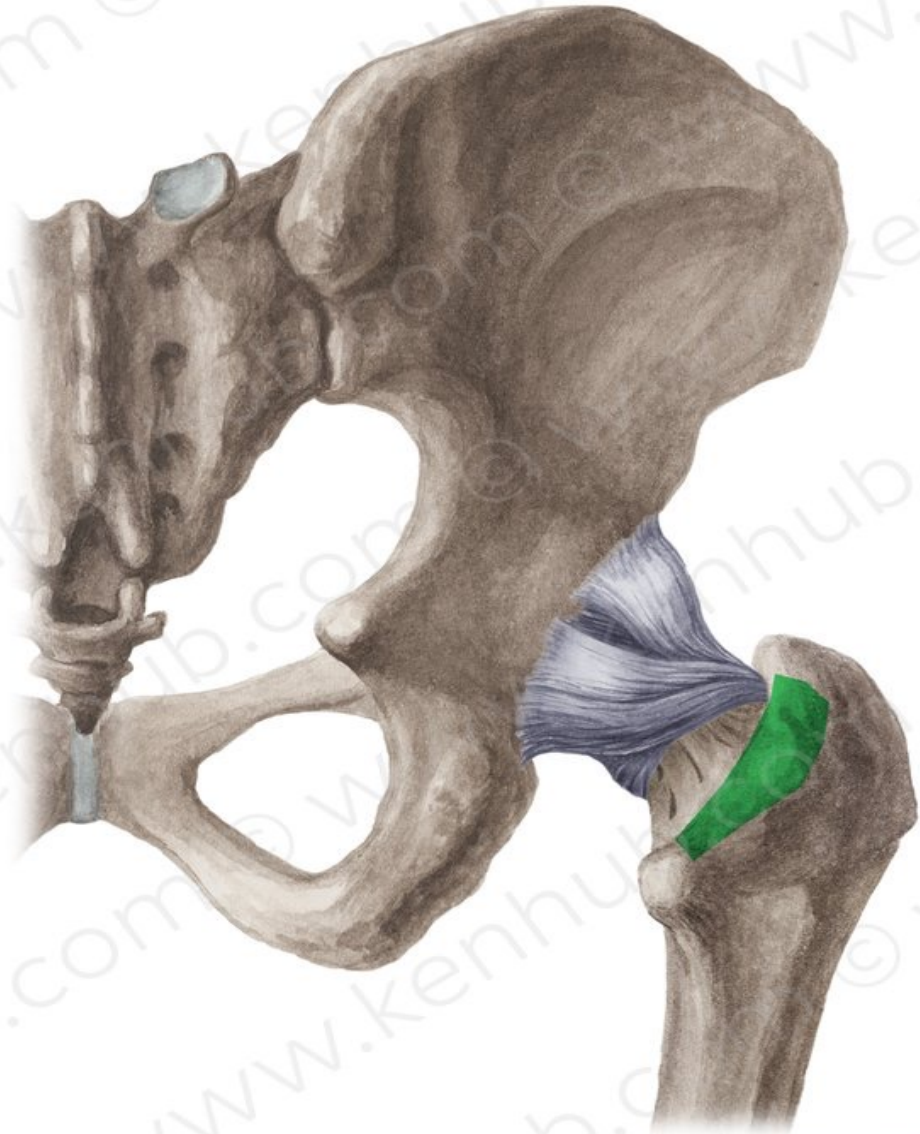

Intertrochanteric line



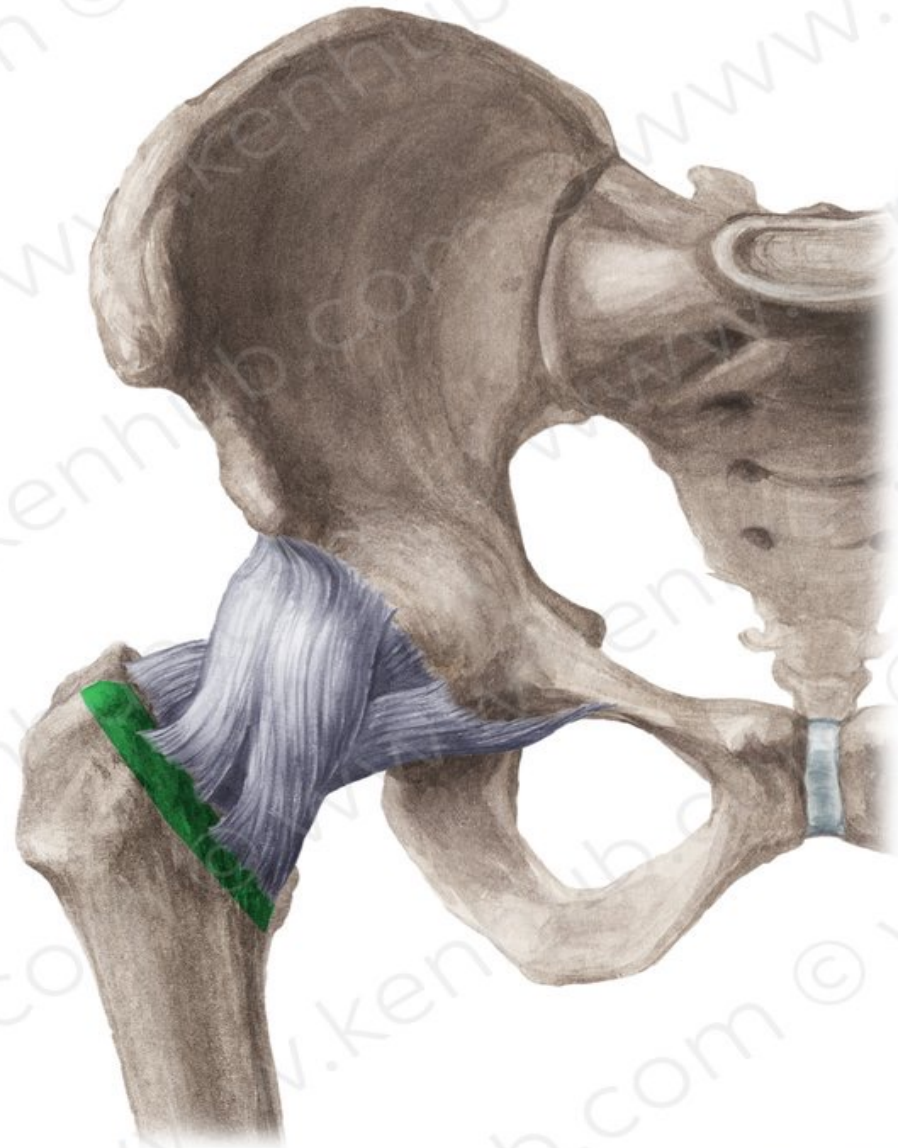

Lesser Trochanter



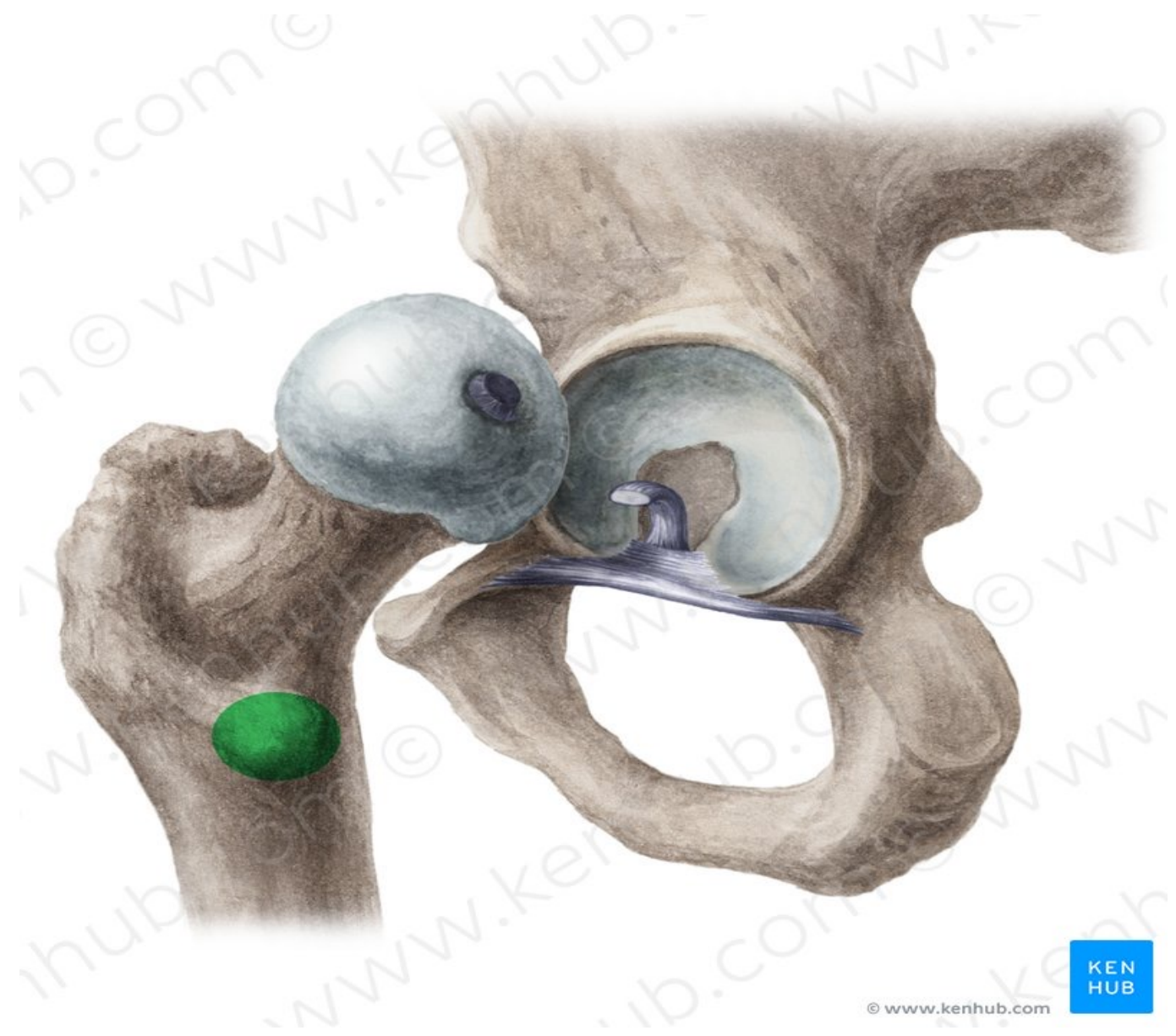

Greater Trochanter



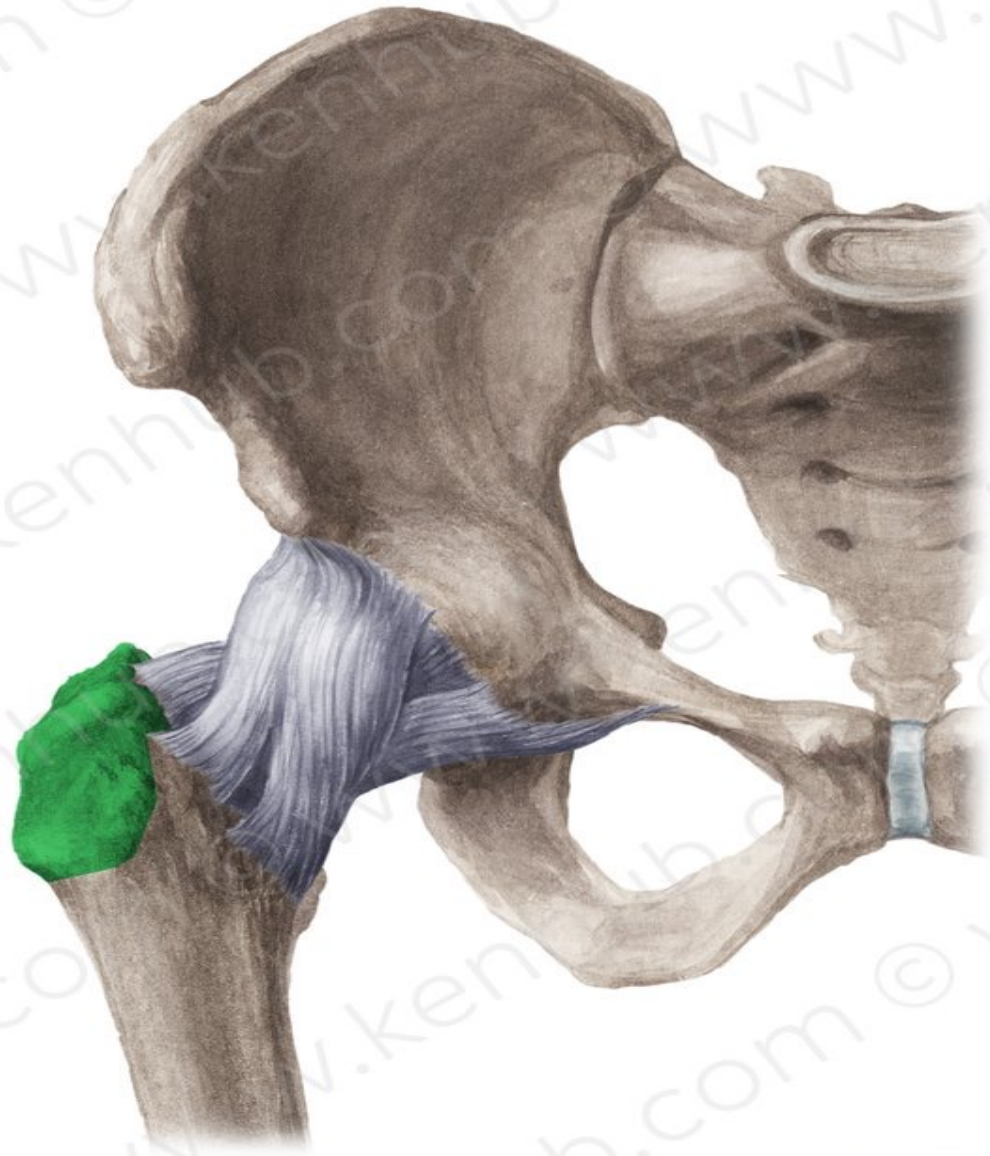

Neck



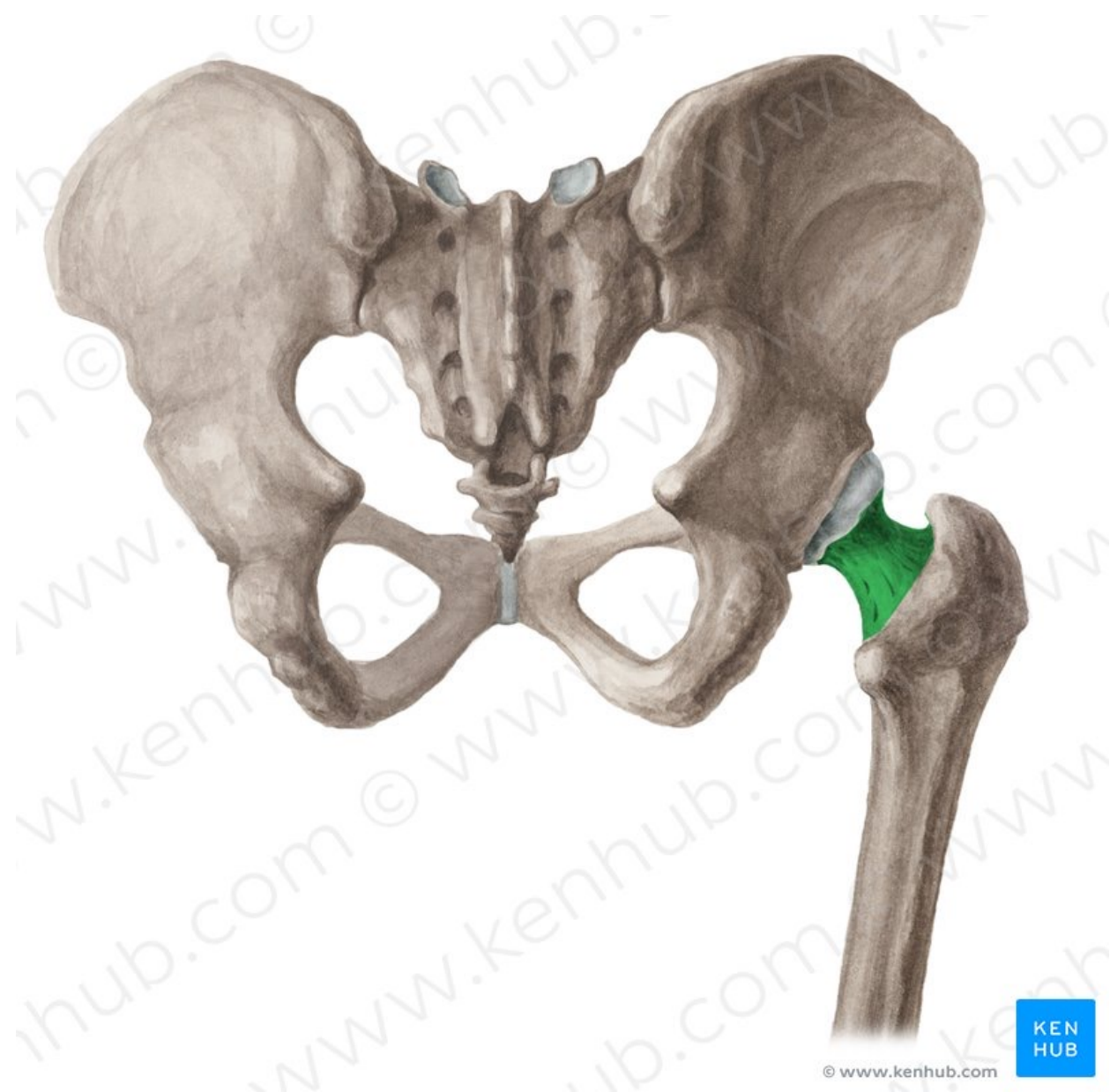

Head



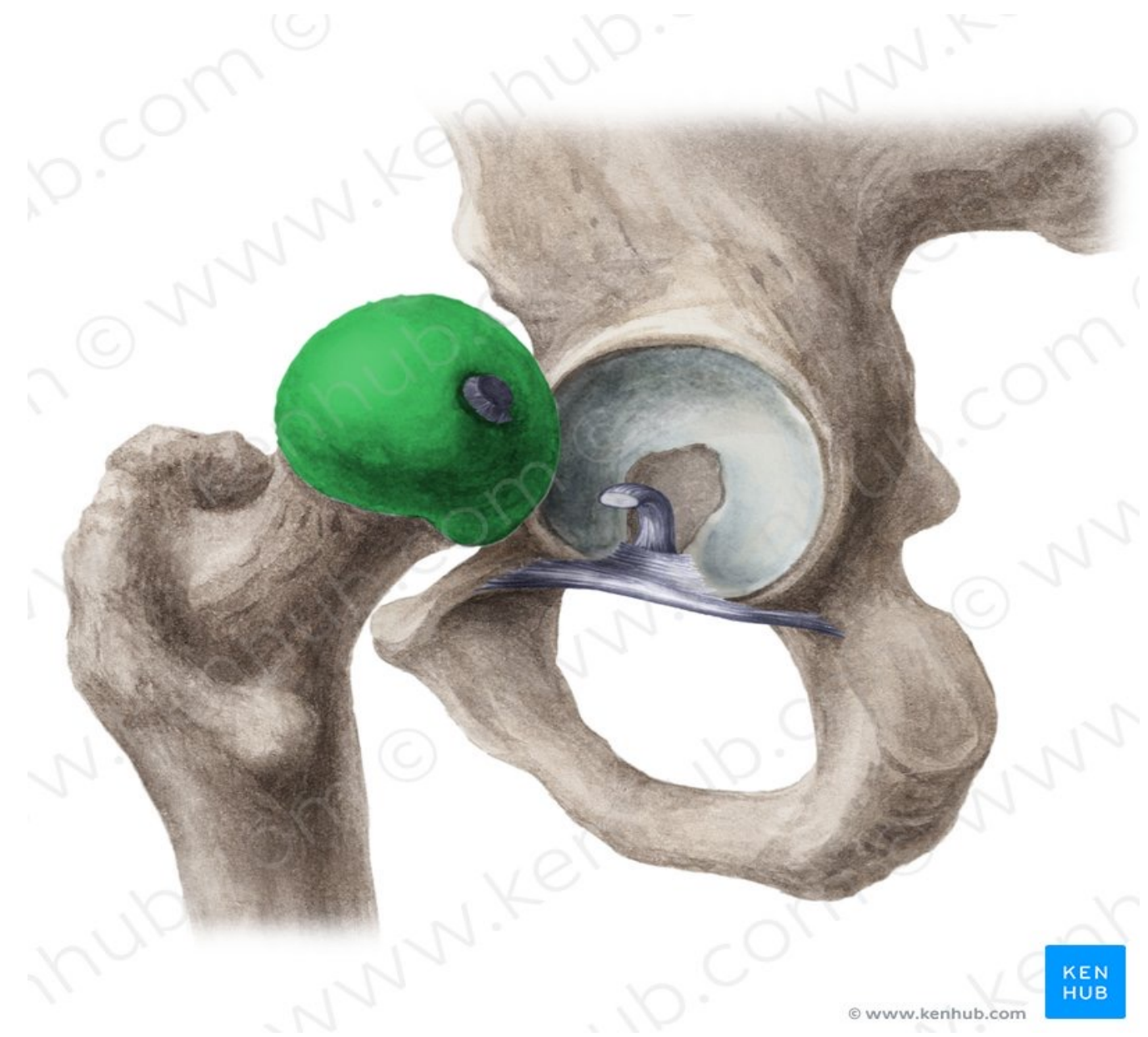

Spiral line



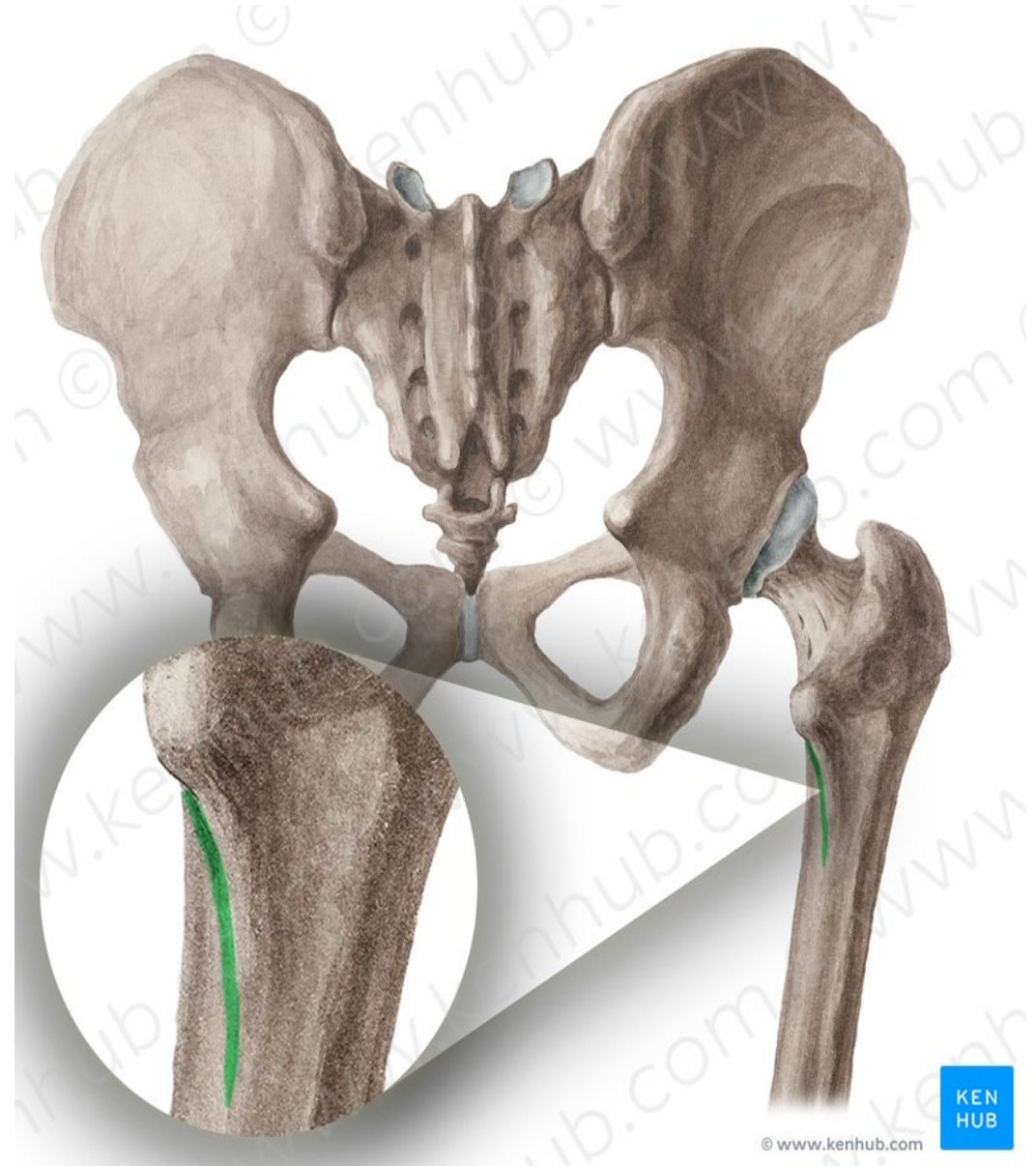

Adductor tubercle



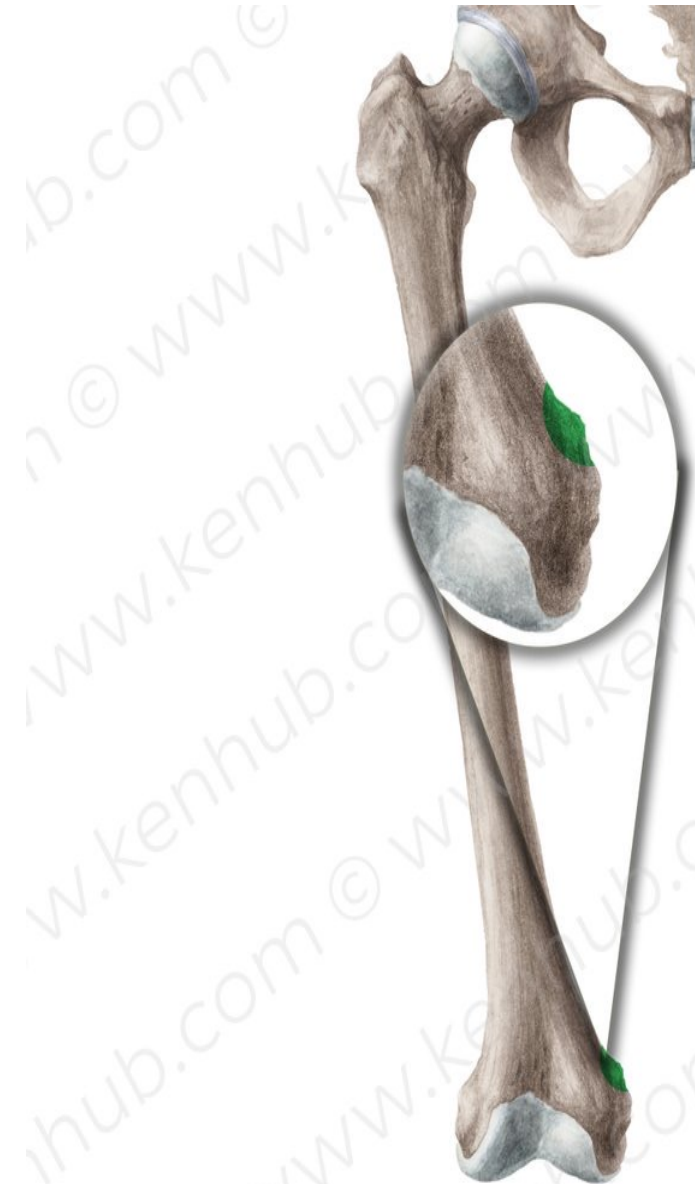

Medial condyle



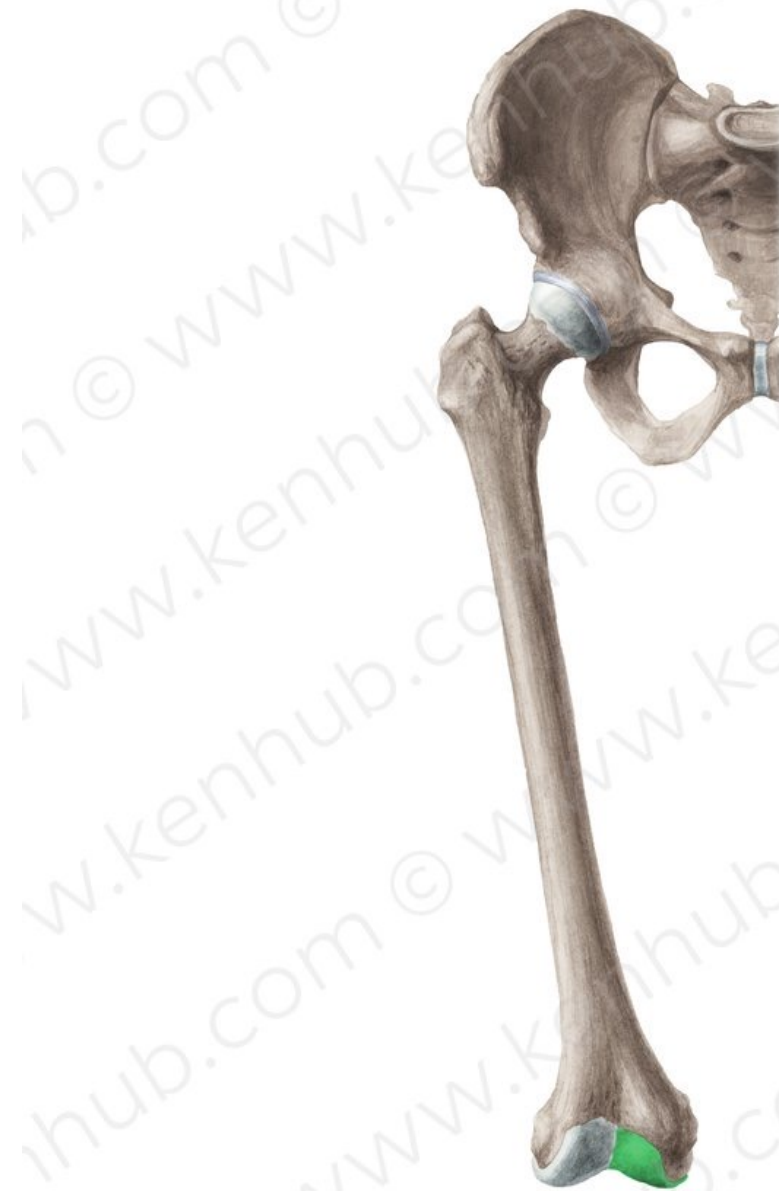

Lateral condyle

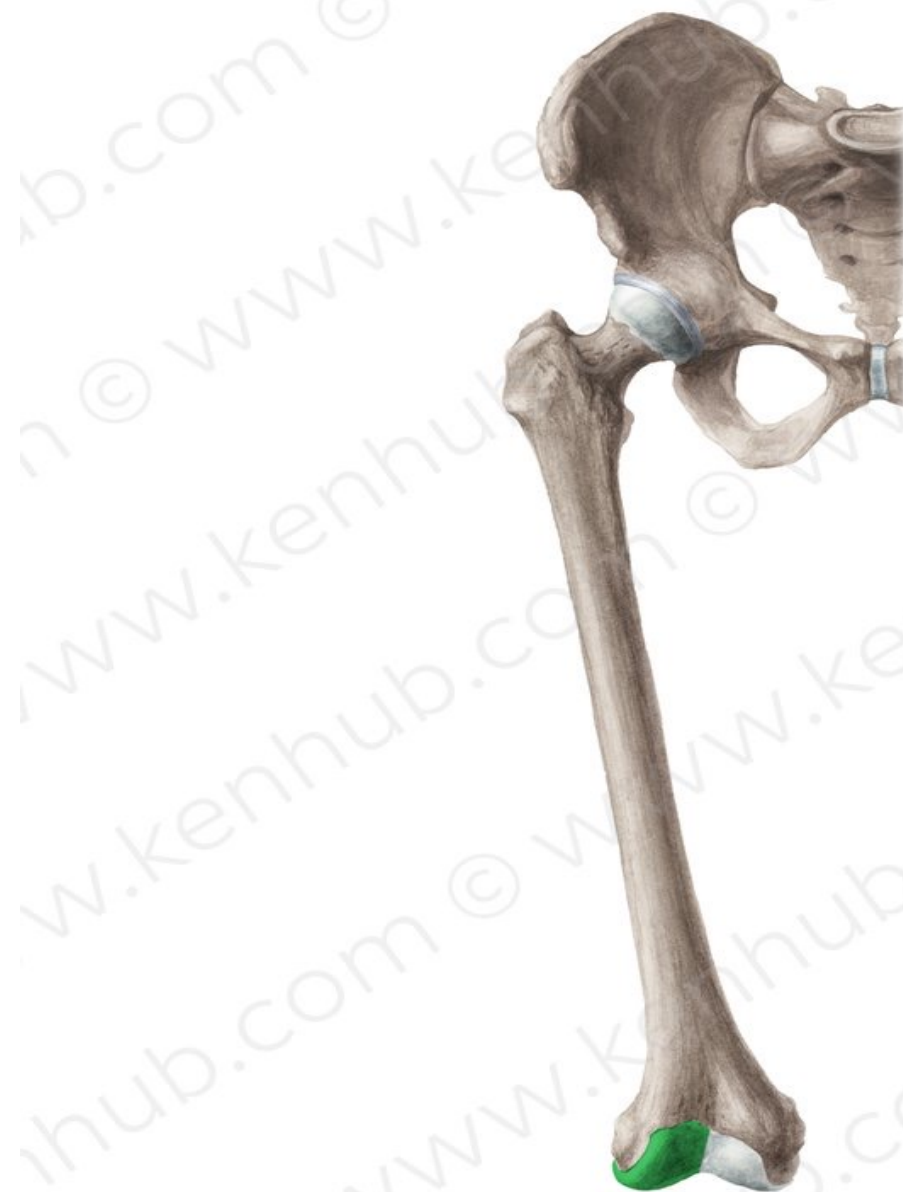

Tibia

**Patella
tendon**



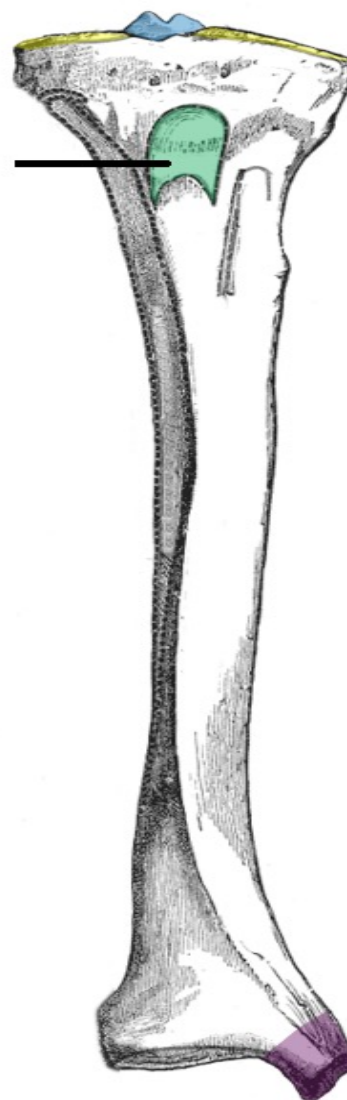

Anterior

**Soleal
line**



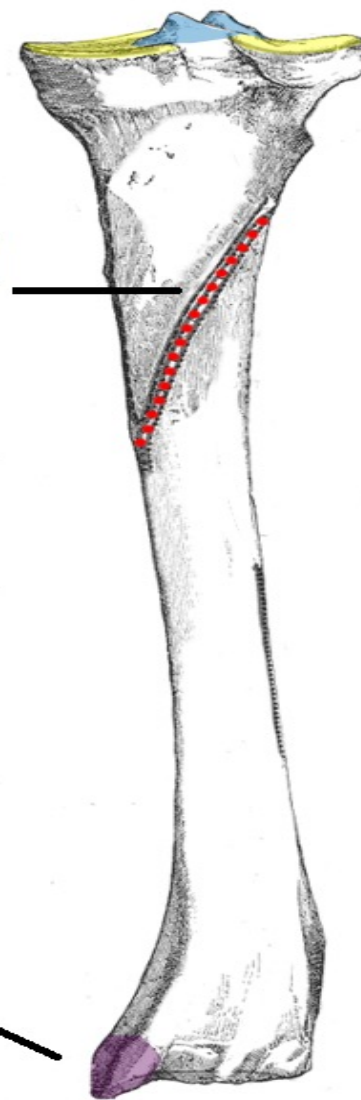

**Medial
malleolus**

Posterior

Anterior

Intercondylar Area

**Tibial
tuberosity**

**Medial
condyle**

**Lateral
condyle**

Intercondylar eminence

Posterior



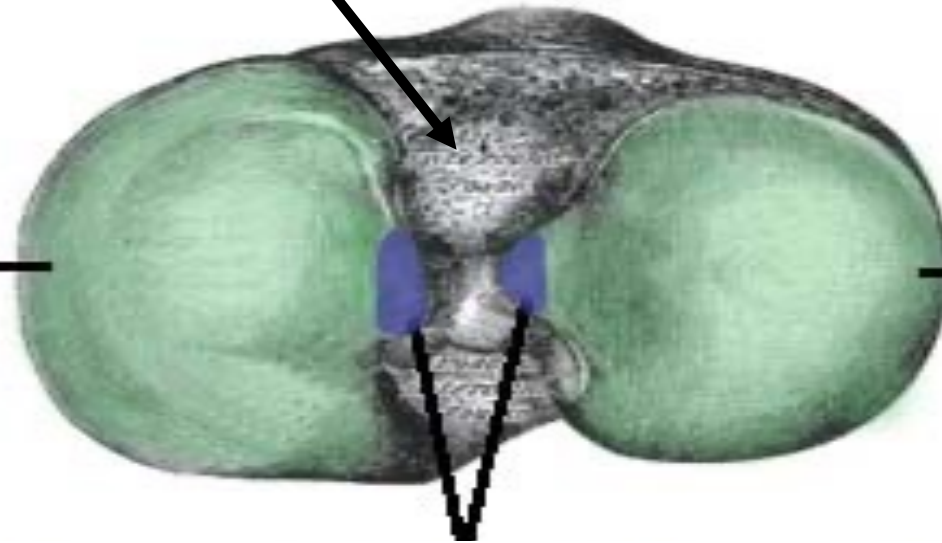

Anterior



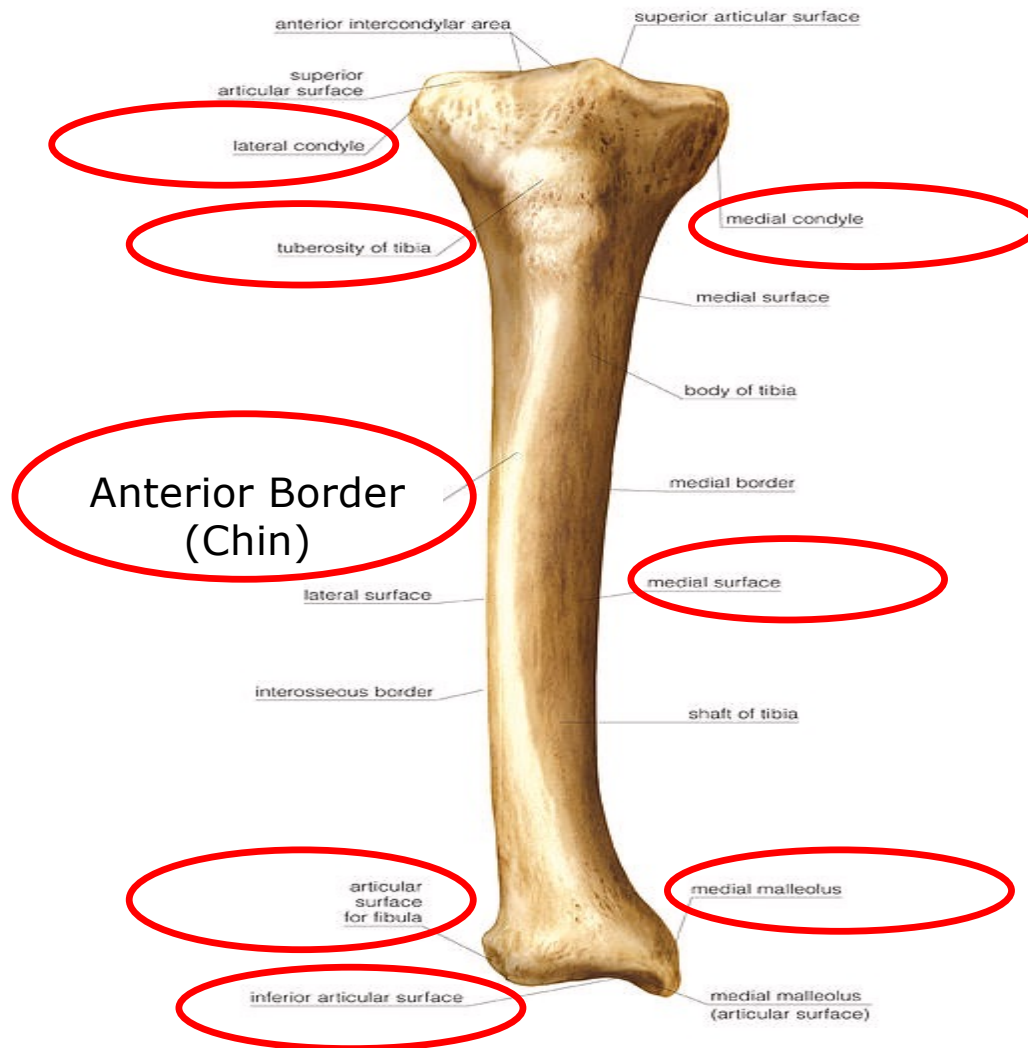

Posterior





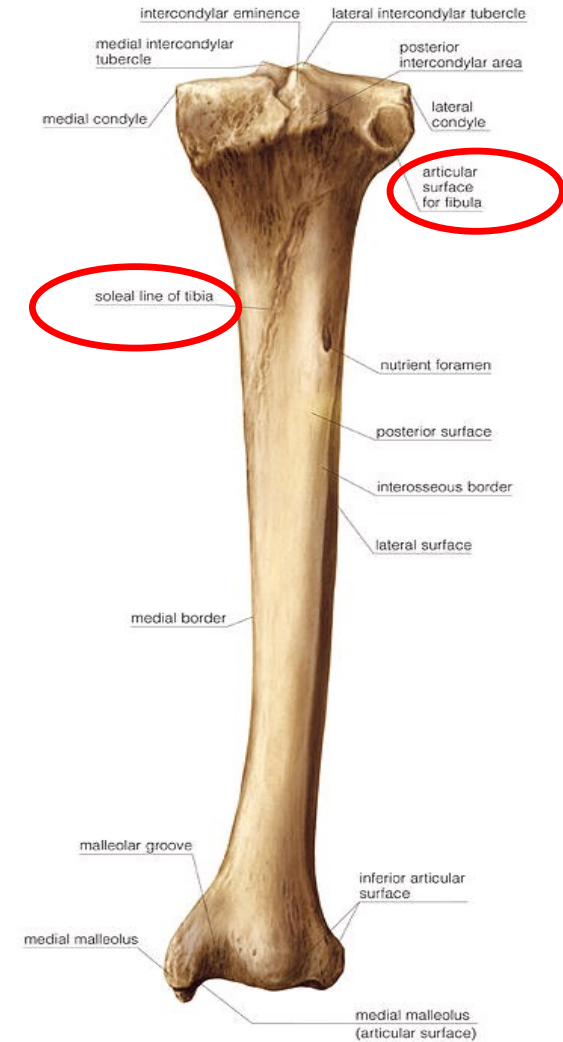

TEST YOUR KNOWLEDGE

Tibial tuberosity



Soleal line



Anterior border (Chin of the tibia)



Medial (subcutaneous surface)



Intercondylar eminence



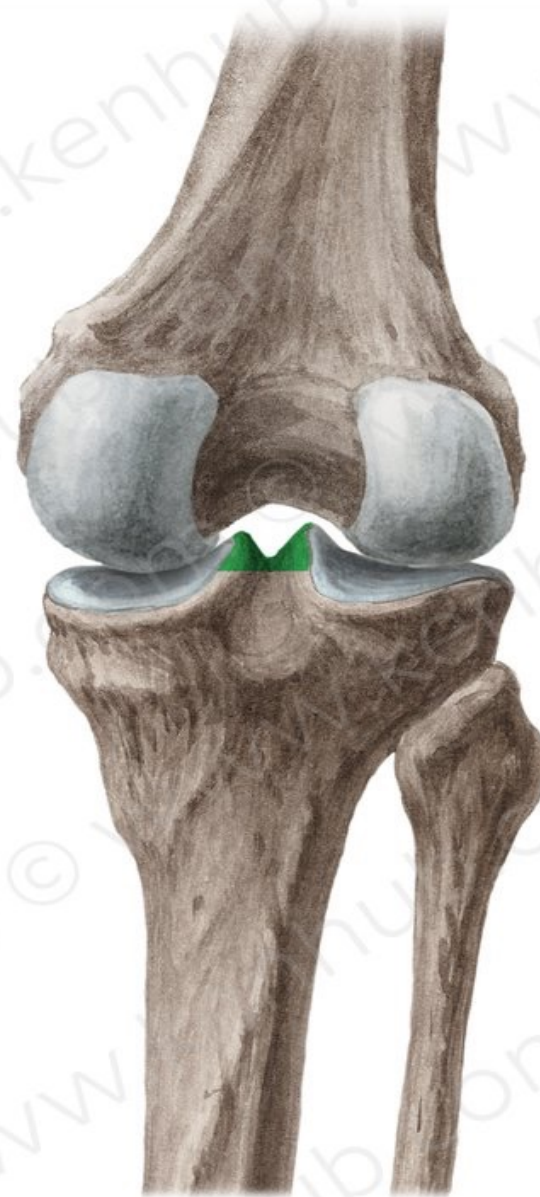

Medial condyle

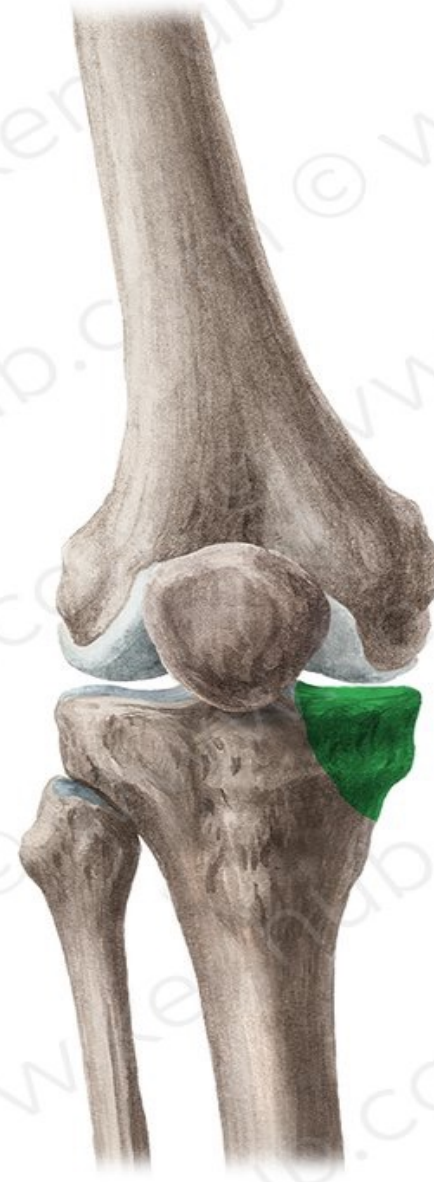

Lateral condyle



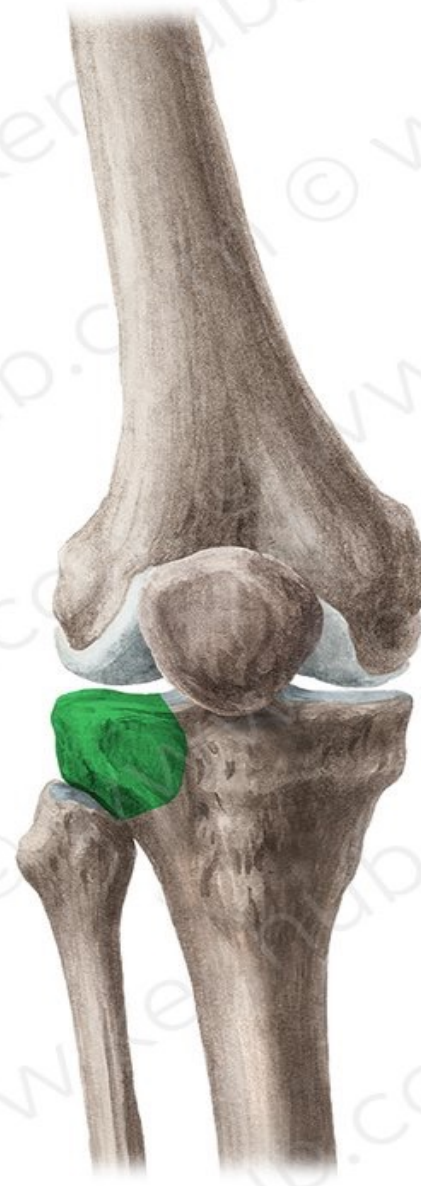

Fibula







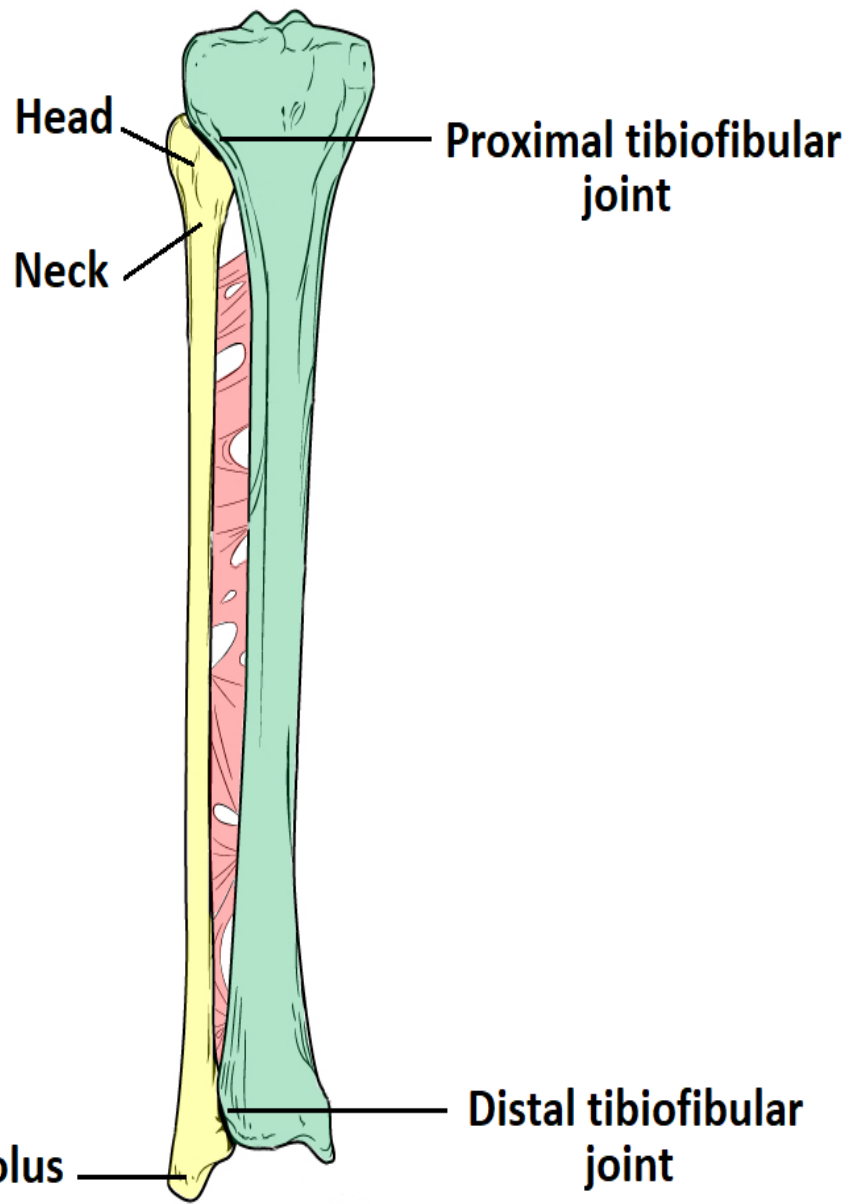

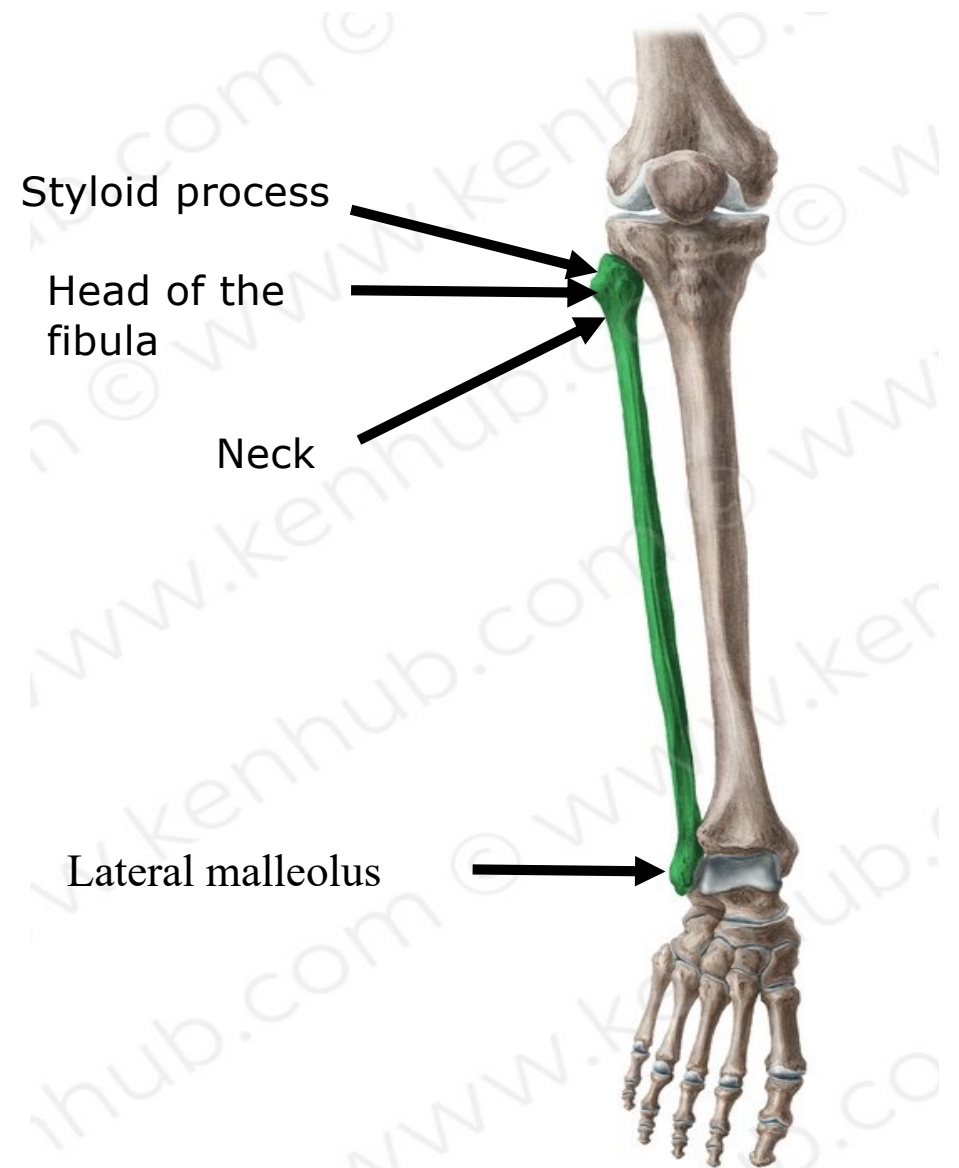

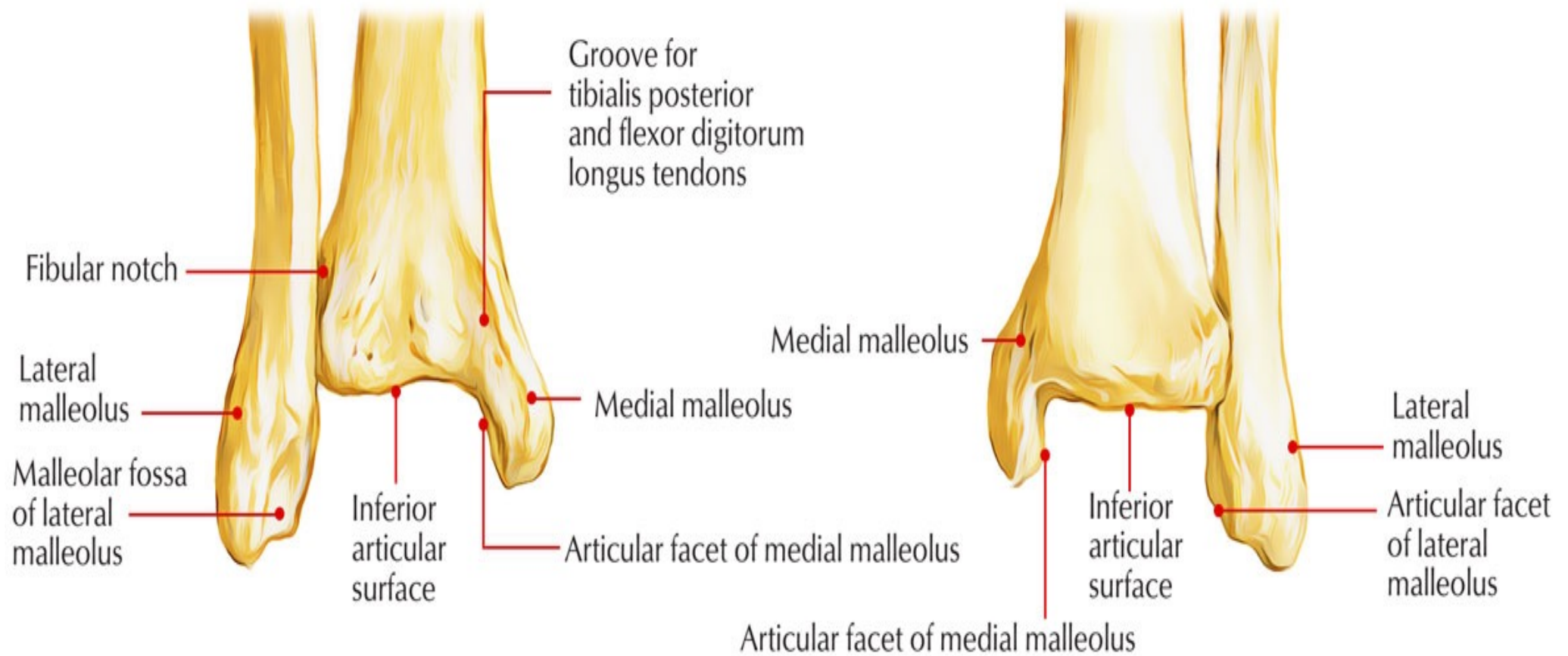

TEST YOUR KNOWLEDGE

Head of the fibula



Neck of the fibula

Lateral malleolus





Bones of the FOOT



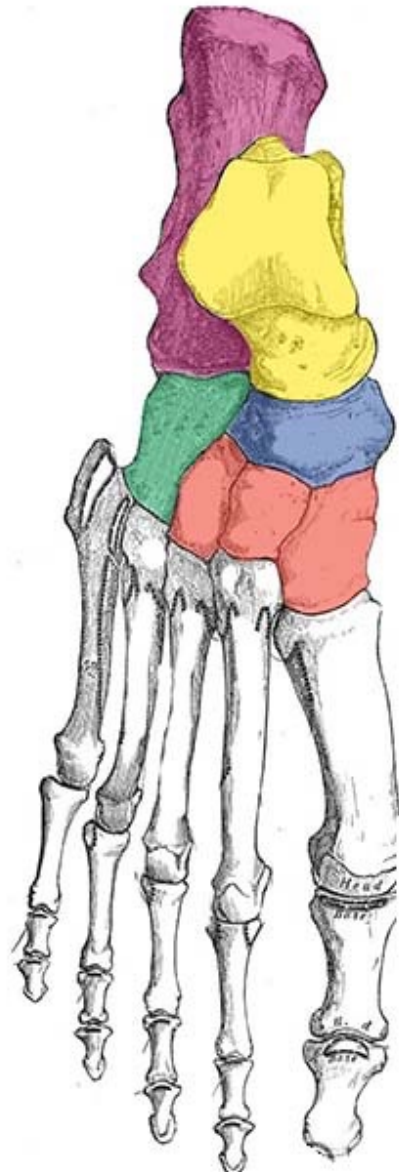

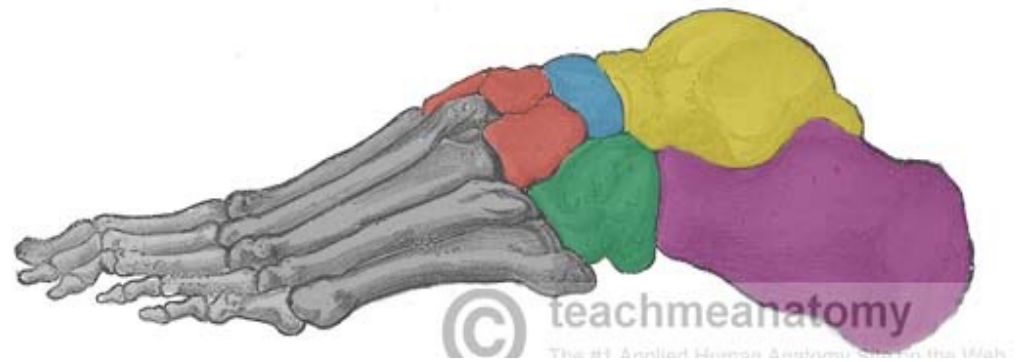

Tibia

Fibula

Medial
malleolus

Lateral malleolus

Talus

DR.Ahmed Salman



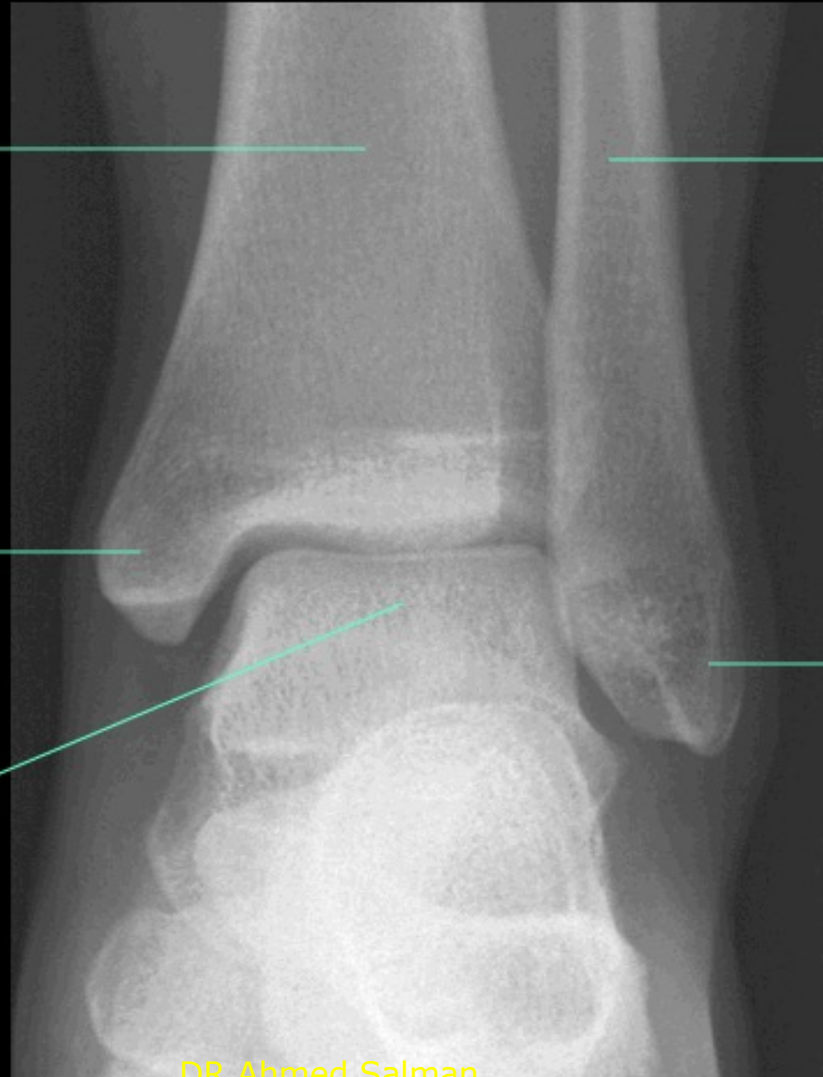

TEST YOUR KNOWLEDGE

Talus



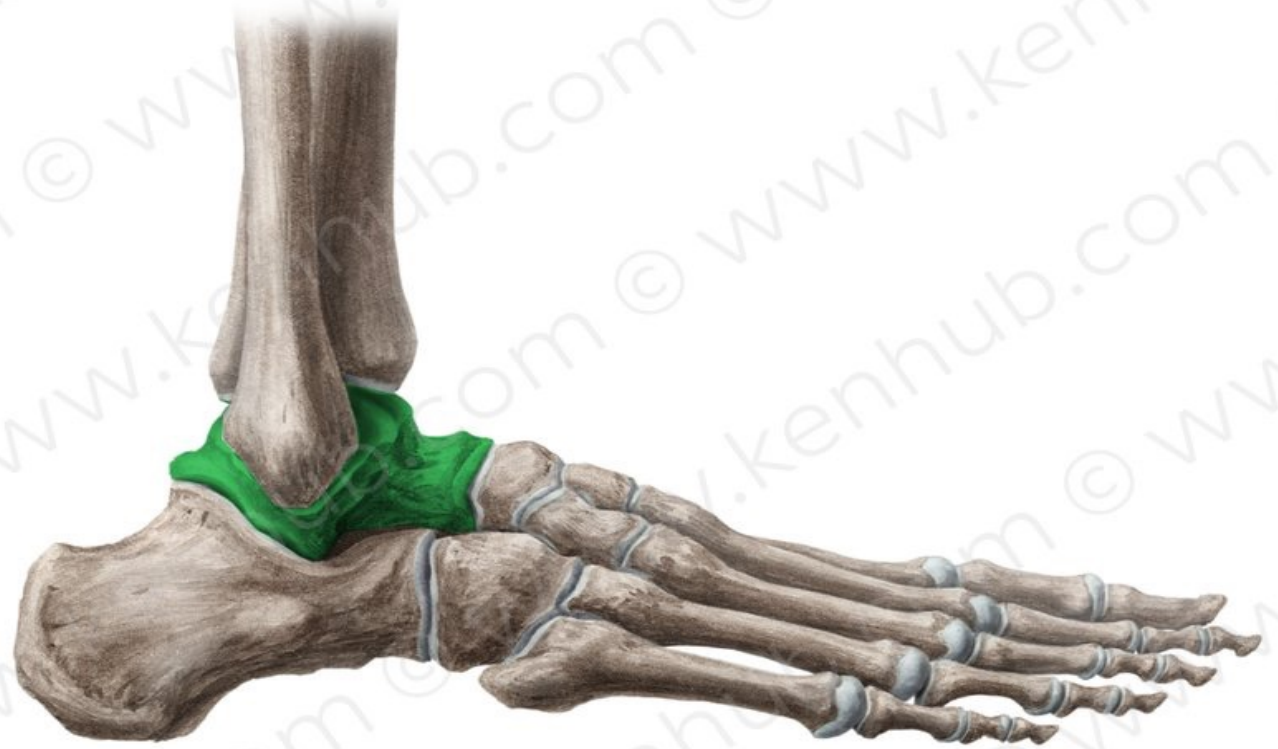

Phalanges



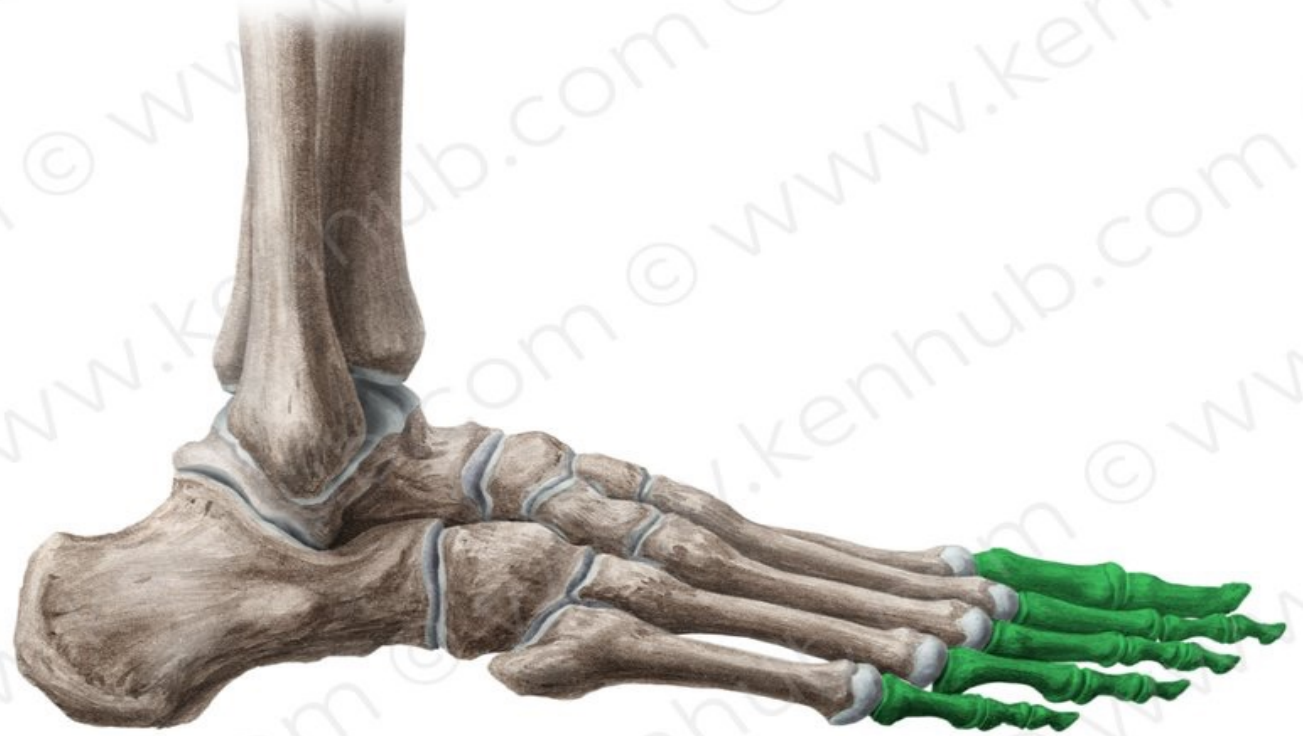

Proximal Phalanges



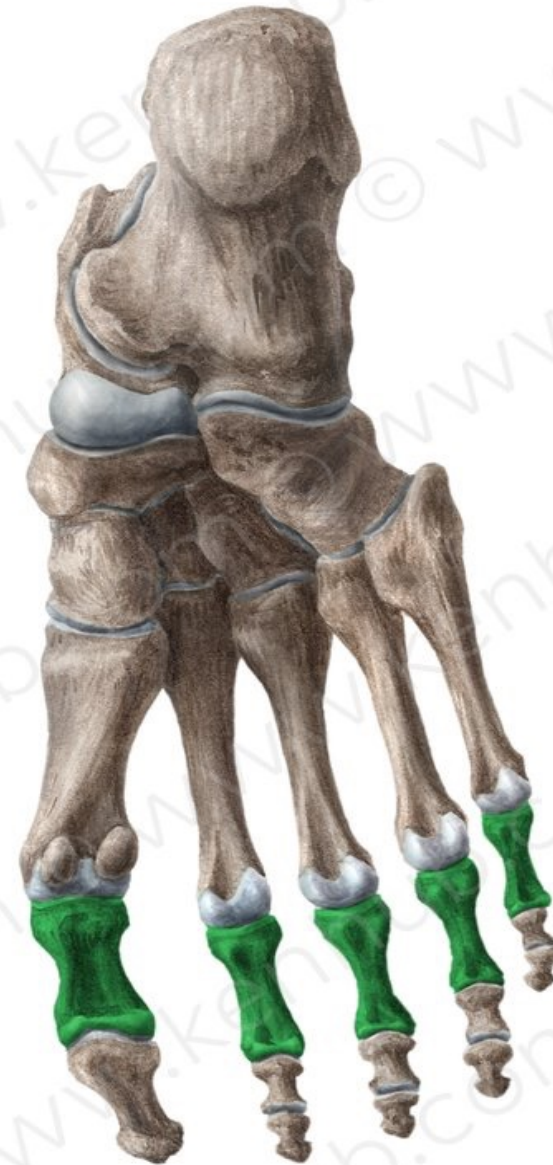

Metatarsal bone



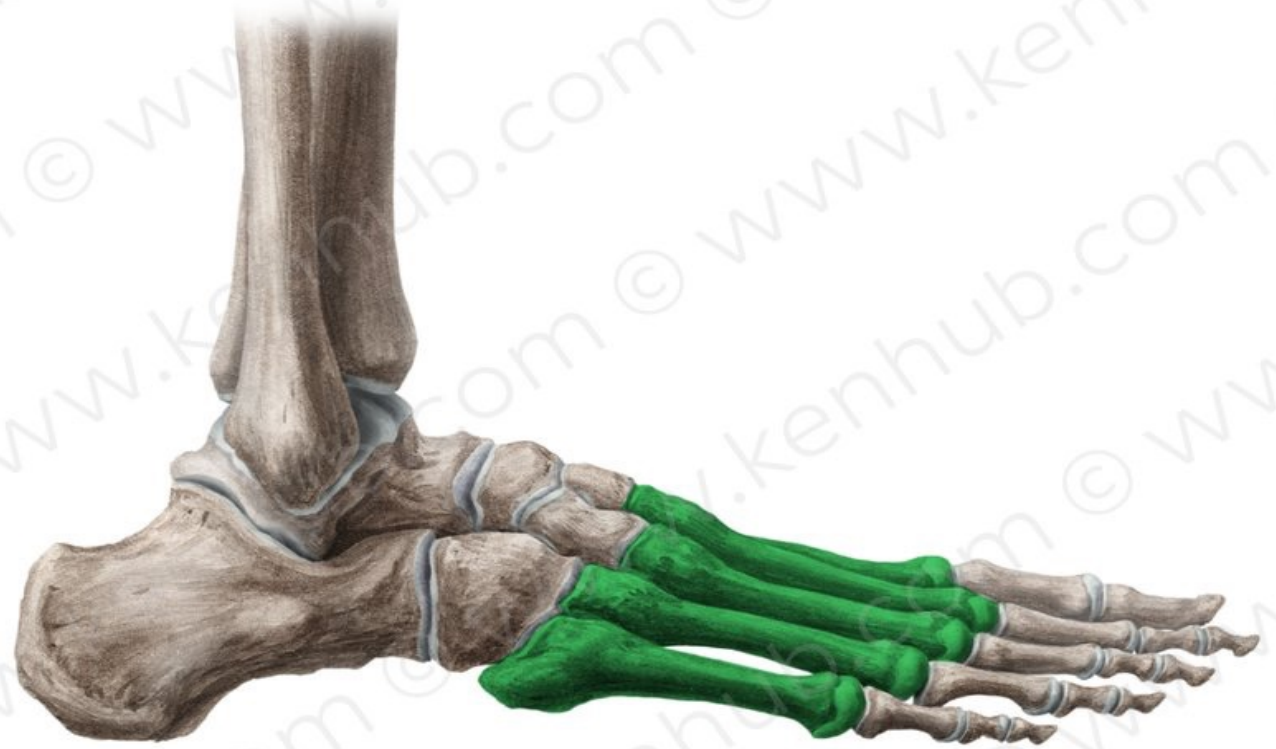

Navicular



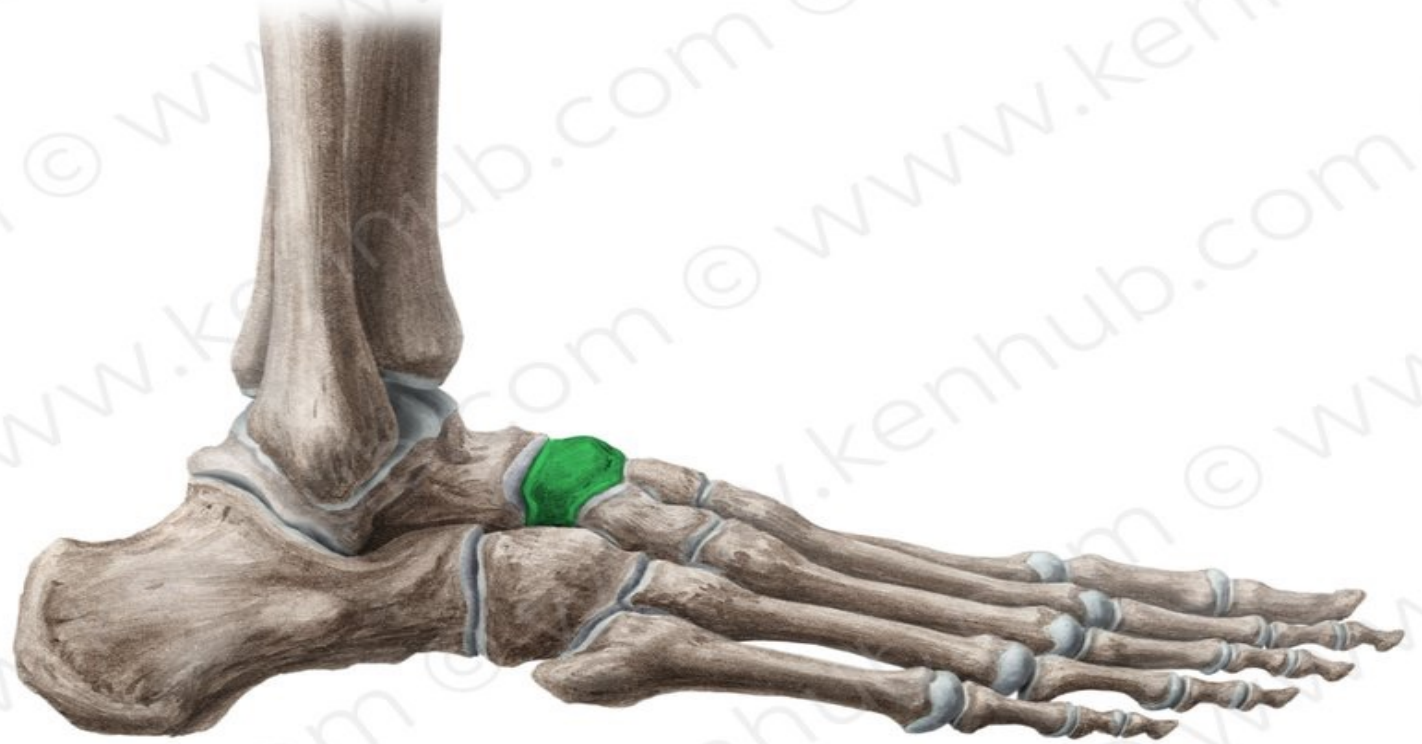

Lateral Cuneiform



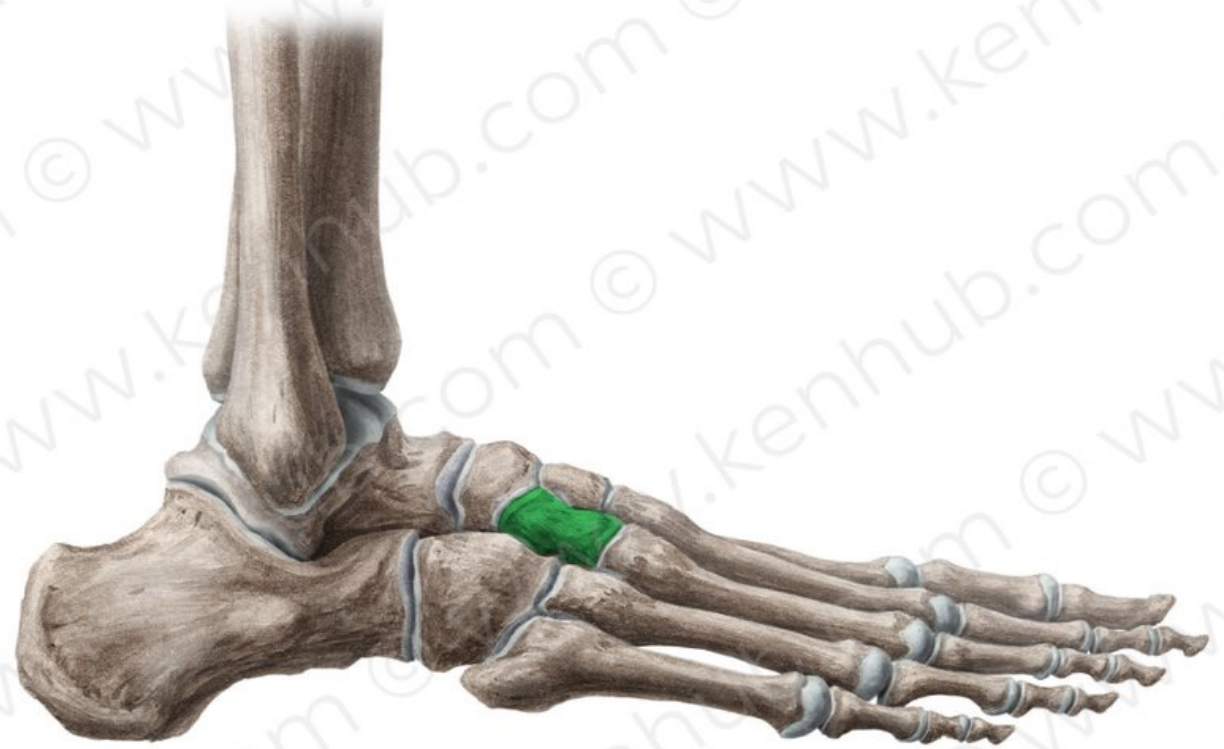

Medial Cuneiform



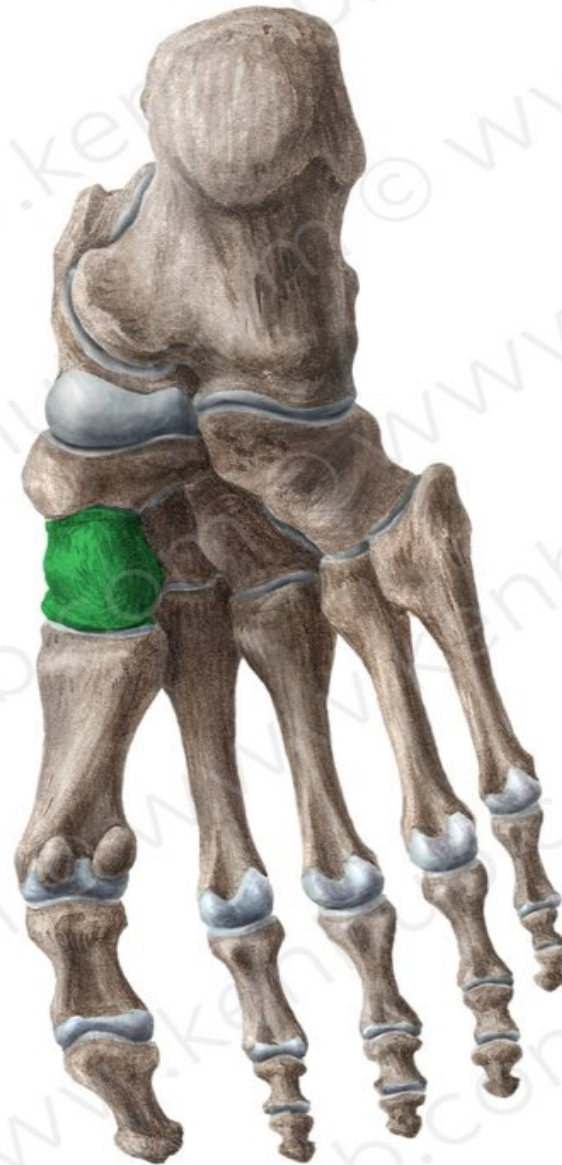

Cuboid



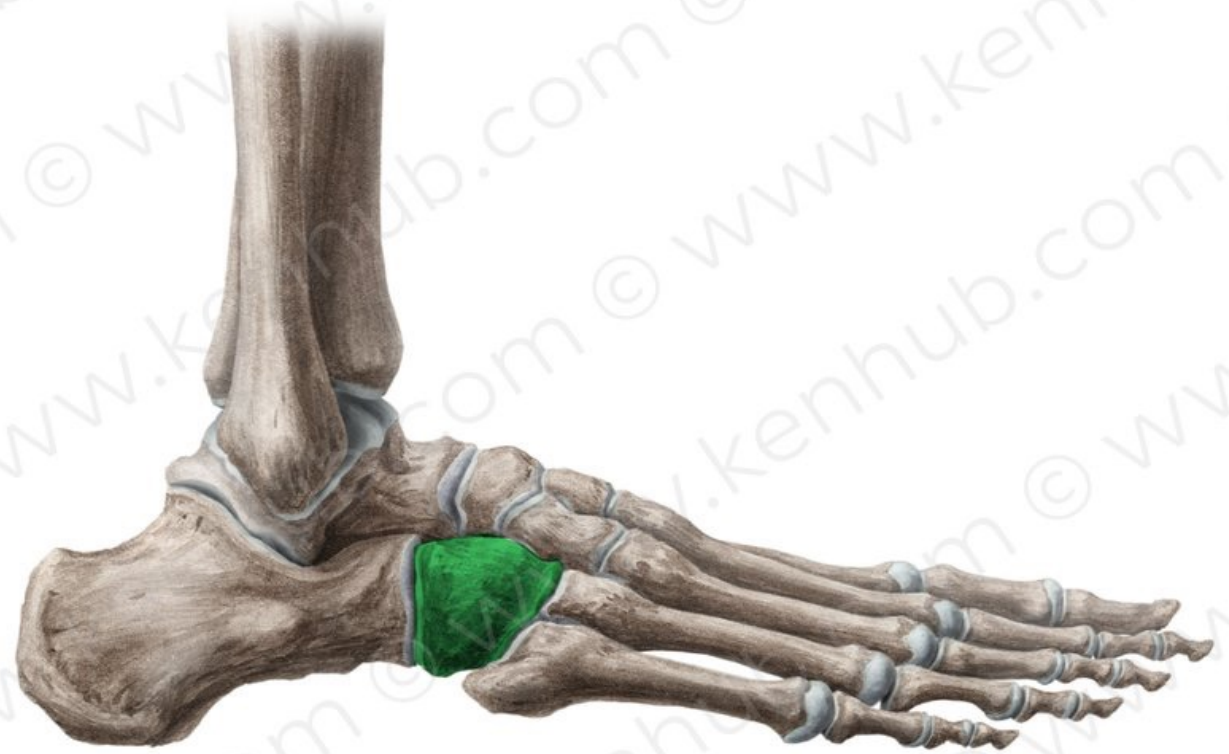

Calcaneus





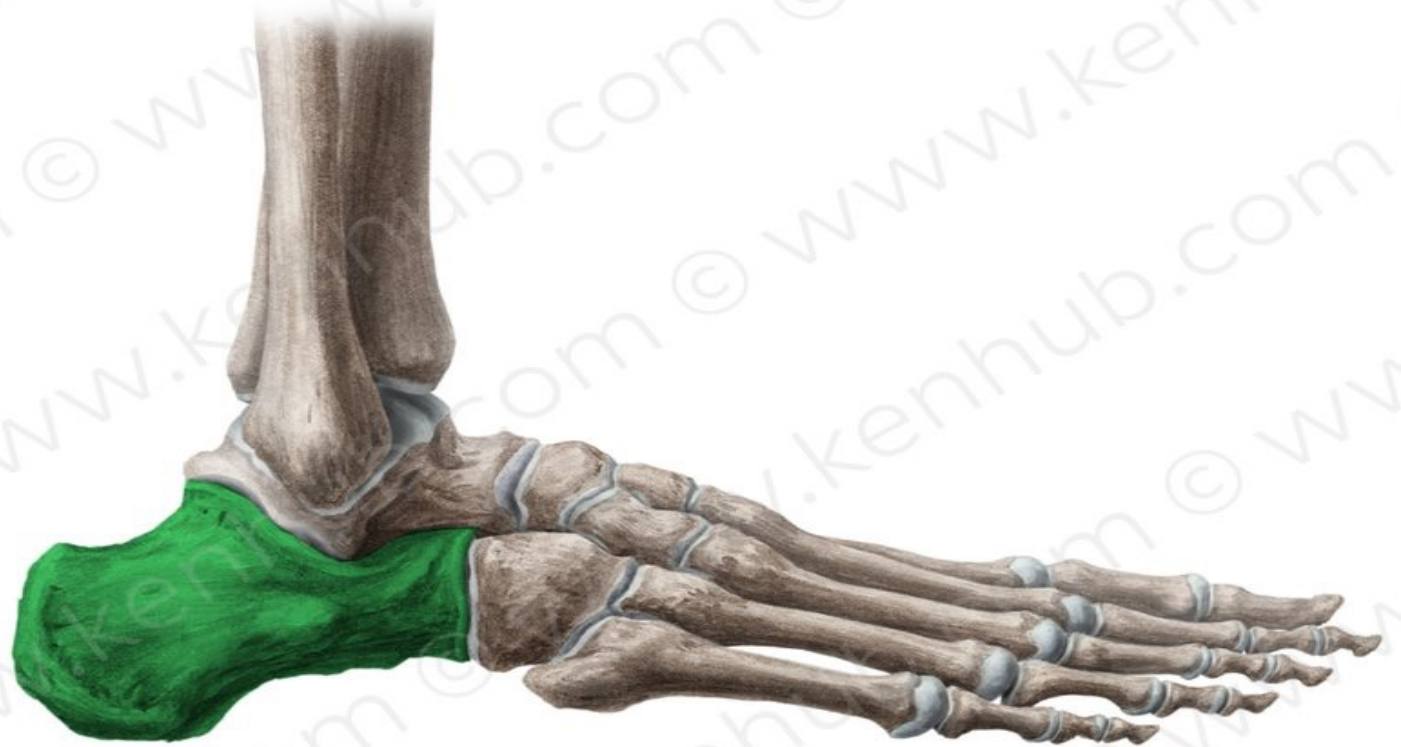

THANK YOU